

NUCLEAR UROLOGY

Dr.E.Gharepapagh
Nuclear Medicine

NUCLEAR UROLOGY

- INDICATIONS:
- RENAL PERFUSION AND FUNCTION
- QUANTITATIVE ANALYSIS(GFR,ERPF)
- OBSTRUCTIVE UROPATHY
- RENOVASCULAR HYPERTENSION
- RENAL TRANSPLANT
- CORTICAL FUNCTION
- VESICOURETERAL REFLUX
- TESTICULAR IMAGING (torsion,epididimitis,...)



RADIOPHARMACEUTICALS

■ GLOMERULAR AGENTS:

- * ^{99m}Tc -DTPA

- * ^{99m}Tc -GHA

- * ^{51}Cr -EDTA

■ TUBULAR AGENTS:

- * ^{123}I -OIH(HIPPURAN)

- * ^{99m}Tc -MAG3

- * ^{99m}Tc -E.C

■ CORTICAL AGENTS:

- * ^{99m}Tc -DMSA

- * ^{99m}Tc -GHA



NORMAL RENAL SCAN (^{99m}Tc -DTPA)



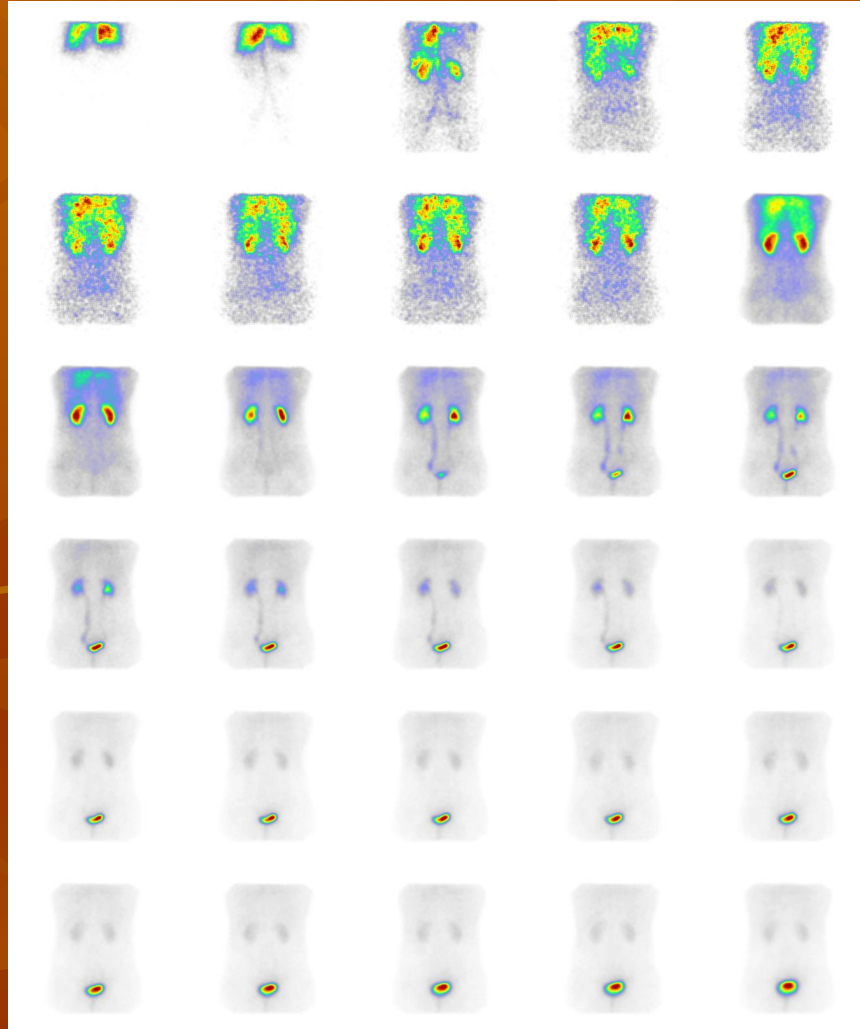

NORMAL RENOGRAPHIC



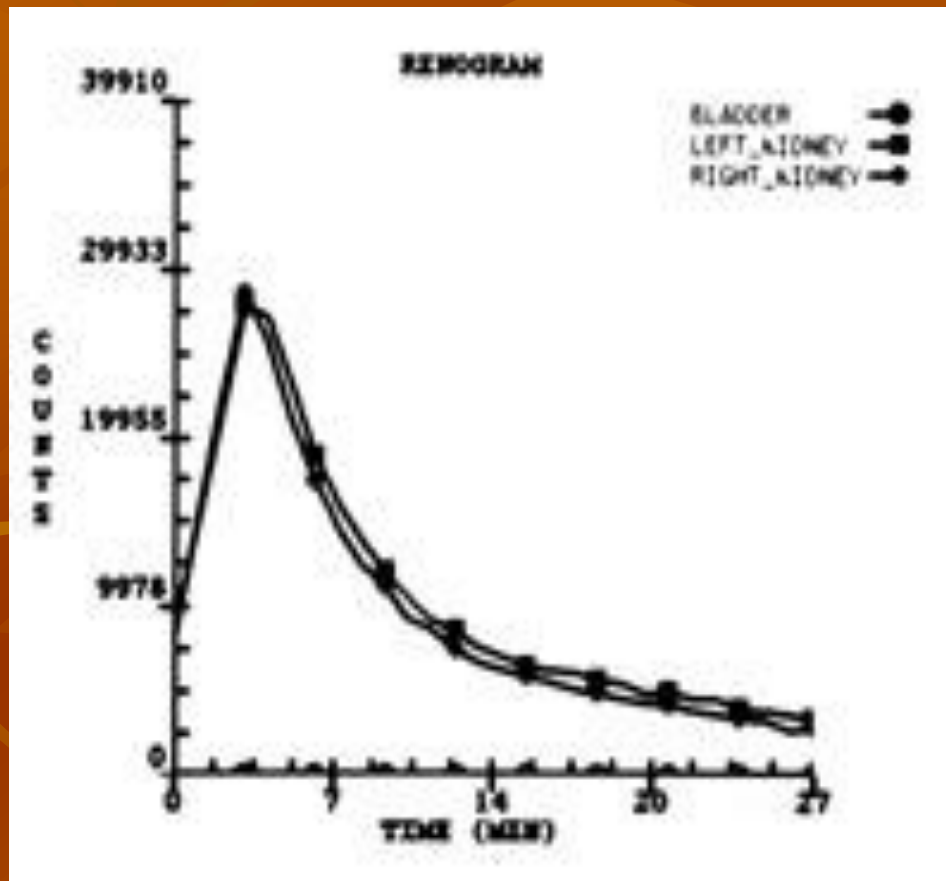

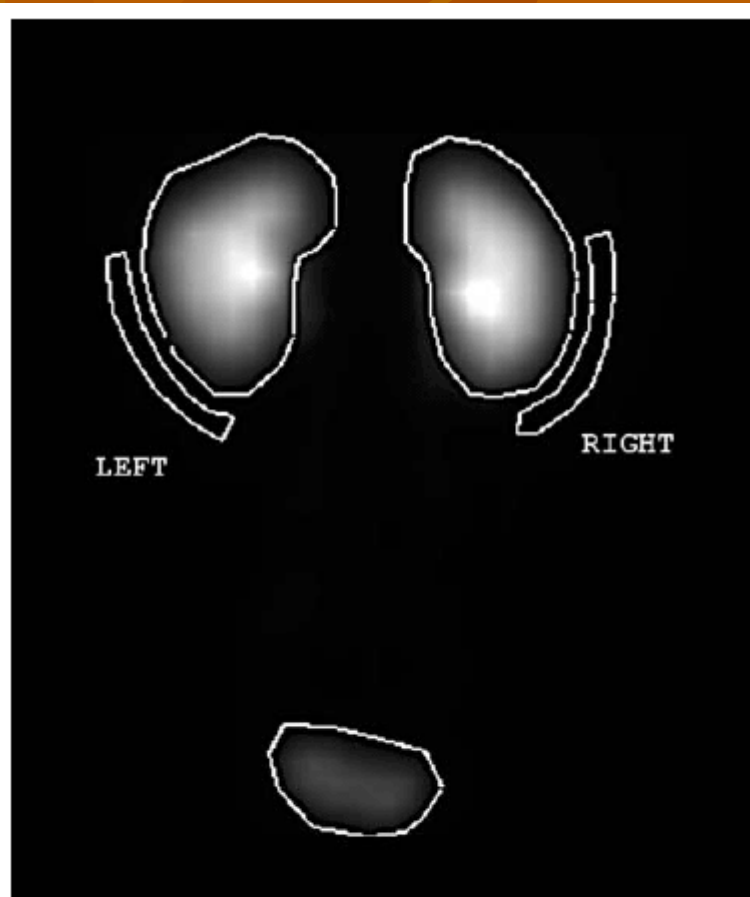

Figure 1 – Regions of interest (ROIs) drew manually in a composite image (1 to 3 minutes after the injection) of the ^{99m}Tc -DTPA or ^{99m}Tc -EC dynamic scintigraphies.

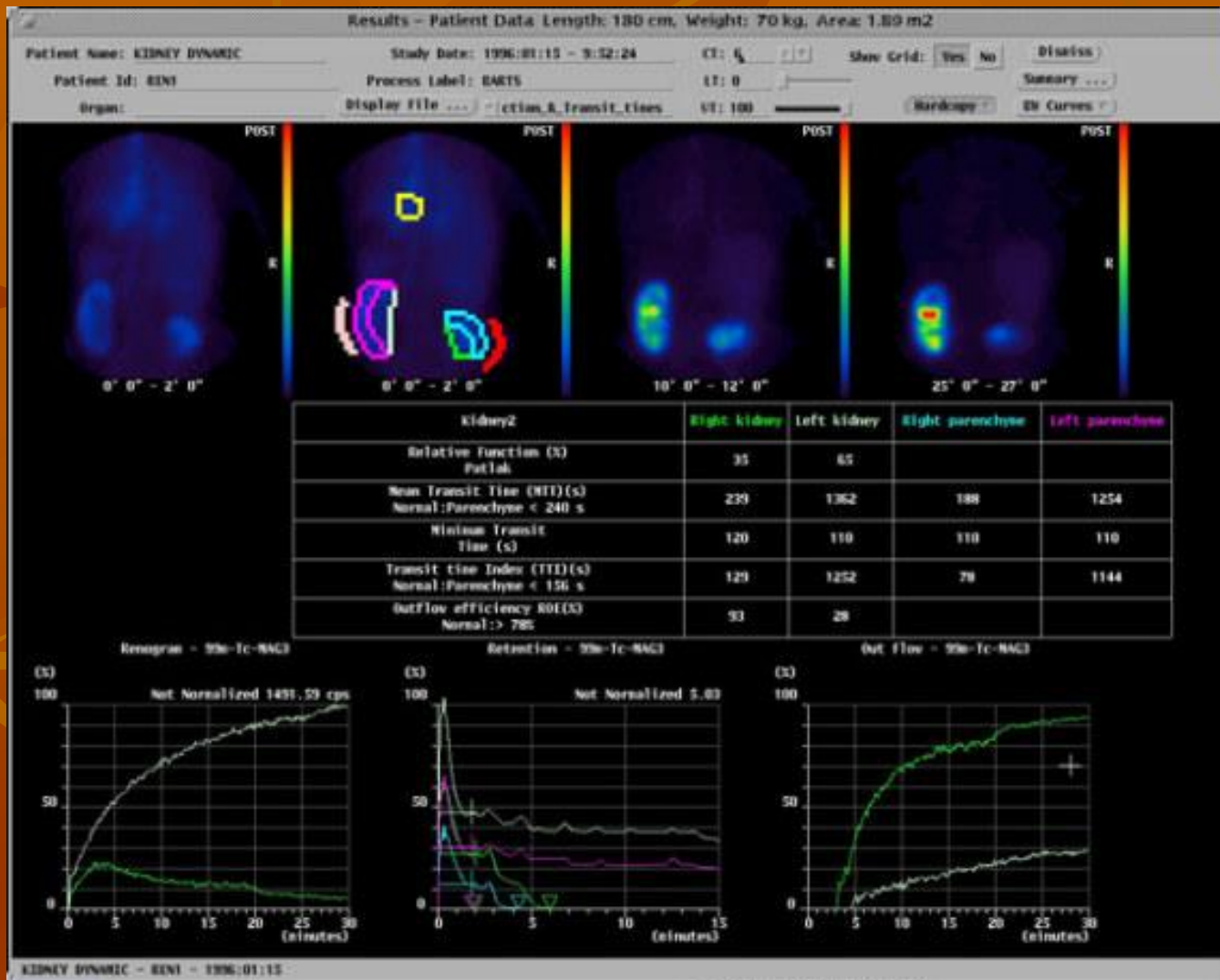

OBSTRUCTIVE LT. KIDNEY



OBSTRUCTIVE RT.KIDNEY



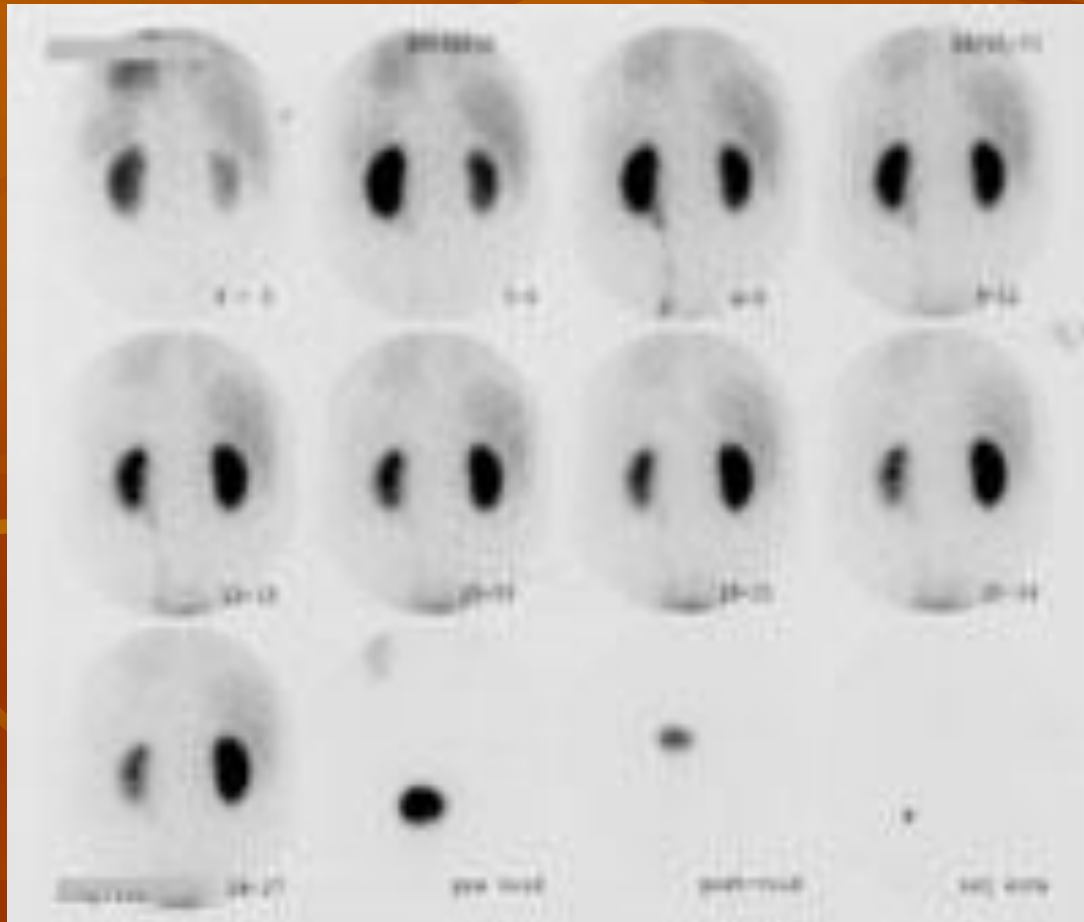

OBSTRUCTIVE DIURETIC RENOGRAM



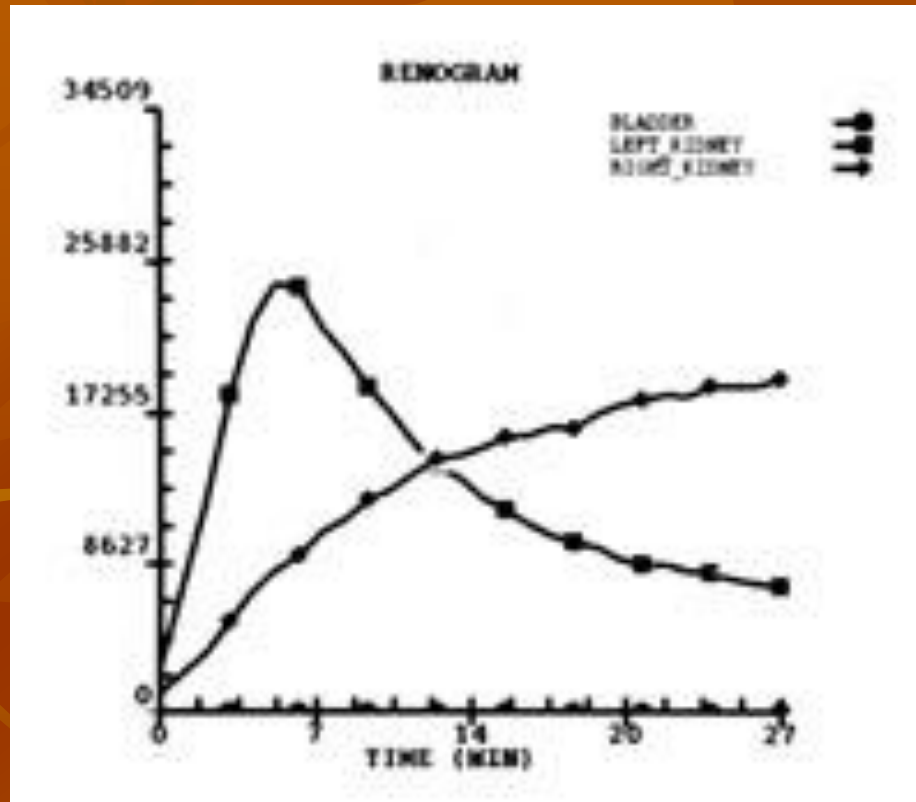

Dilated(non Obstructed)pelvis



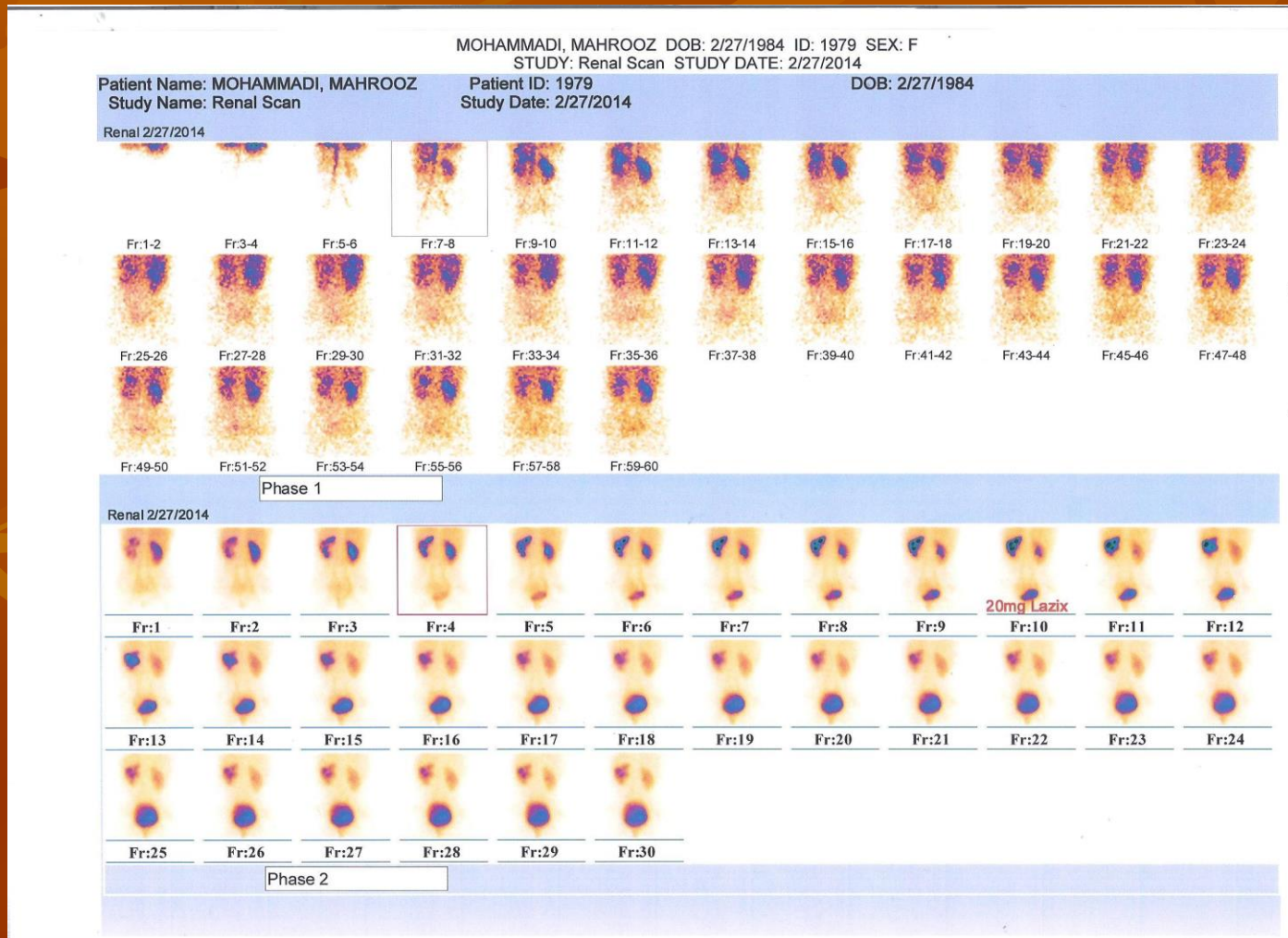

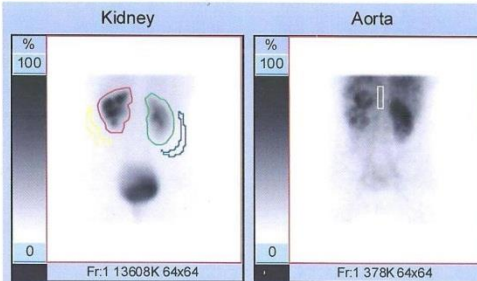

Table of Patient Parameters

Parameters	Values
Renal Protocol	Gates GFR (DTPA)
Kidney Depth Method	Standard
Patient Name	MOHAMMADI, MAHROOZ
Patient ID	1979
Sex	Female
Age	30
Height	150.0 cm
Weight	57.0 kg
Body Surface Area	1.56 m ²
Reference BSA	1.73 m ²
Split Uptake Interval (min)	2.0 - 3.0
Radiopharmaceutical	0.0 mCi 99m Technetium DTPA
Presyringe Counts (Kcpm)	2511
Postsyringe Counts (Kcpm)	125
Net Injected Counts (Kcpm)	2385
Method	Adult
Hematocrit	0.00

Table of Result Summary

Parameters	Left	Right	Total
Split Function (%)	46.5	53.5	
Kidney Counts (cpm)	140377	161192	301569
Kidney Depth (cm)	5.716	5.754	
Uptake (%)	5.885	6.757	12.6
GFR (ml/min)	54.6	62.7	117.2
Normalized GFR (ml/min)			129.8
GFR Low Normal (ml/min)			86.0
Mean GFR (ml/min)			112.0
Time of Max (min)	10.0	3.005	
Time of 1/2 Max (min)	16.0	10.9	

Left Kidney
Right Kidney
Left Backgr...
Right Backgr...

Left Kidney
Right Kidney
Aorta

Kidney



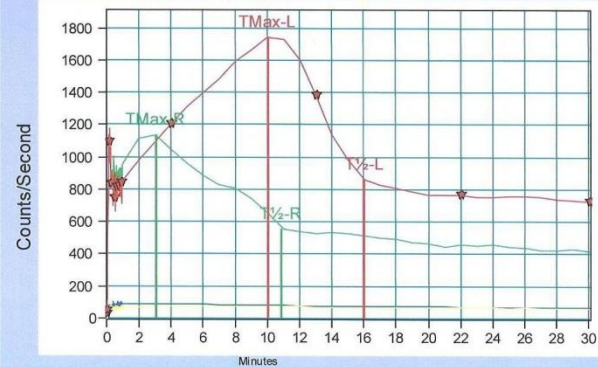

Flow



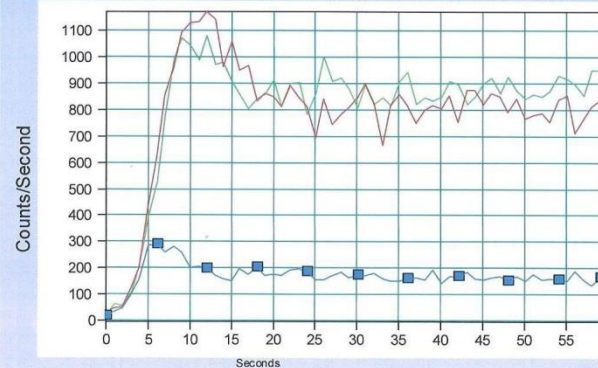

DIURETIC RENOGRAPHY



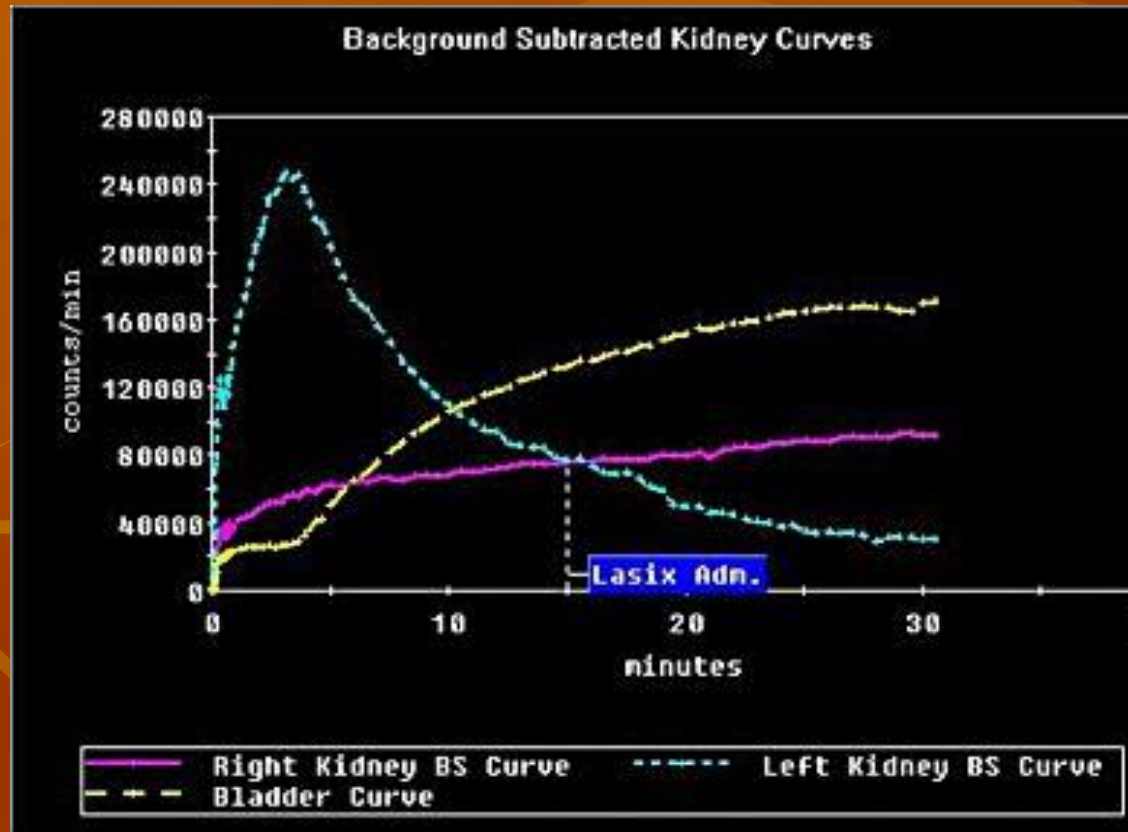

Ectopic kidneys

Patient Name: KARAMZADEH, DOROSADAF
Study Name: Renal Scan

Patient ID: 2066
Study Date: 1/1/2017

DOB: 1/1/1956

Renal 1/1/2017



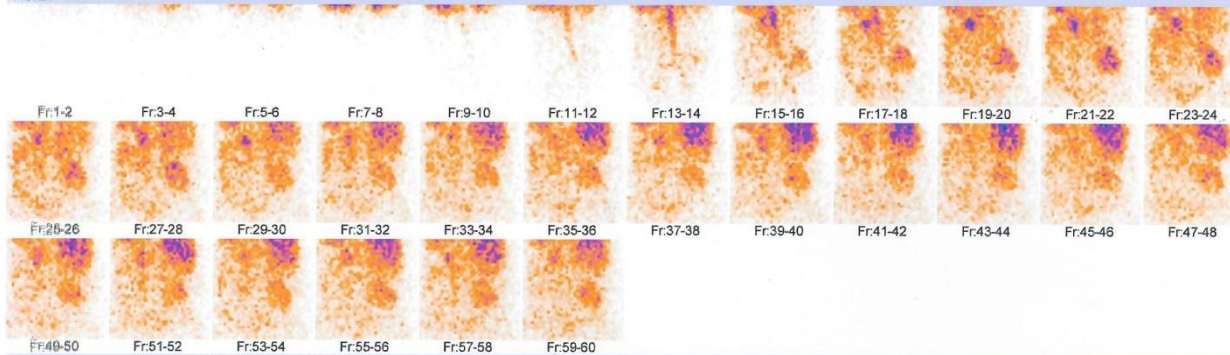

Phase 1

Renal 1/1/2017



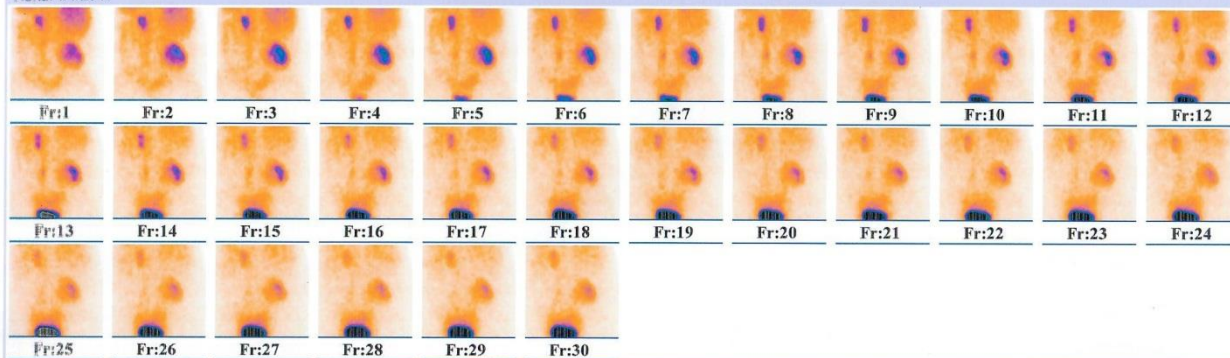

Phase 2



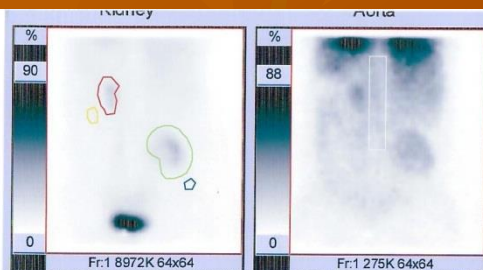

Table of Patient Parameters

Parameters	Values
Renal Protocol	Gates GFR (DTPA)
Kidney Depth Method	Standard
Patient Name	KARAMZADEH, DOROSADAF
Patient ID	2066
Sex	Female
Age	61
Height	153.0 cm
Weight	69.0 kg
Body Surface Area	1.74 m ²
Reference BSA	1.73 m ²
Split Uptake Interval (min)	2.0 - 3.0
Radio pharmaceutical	0.0 mCi 99m Technetium DTPA
Presyringe Counts (Kcpm)	1993
Postsyringe Counts (Kcpm)	66
Net Injected Counts (Kcpm)	1927
Method	Adult
Hematocrit	0.00

Table of Result Summary

Parameters	Left	Right	Total
Split Function (%)	16.3	83.7	
Kidney Counts (cpm)	11154	57357	68511
Kidney Depth (cm)	6.653	6.698	
Uptake (%)	0.579	2.977	3.556
GFR (ml/min)	4.569	23.5	28.1
Normalized GFR (ml/min)			27.9
GFR Low Normal (ml/min)			73.0
Mean GFR (ml/min)			96.0
Time of Max (min)	0.234	0.301	
Time of 1/2 Max (min)	0.276	0.496	



Kidney

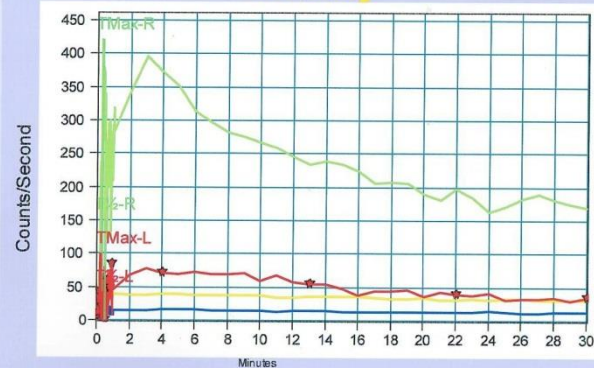

Flow



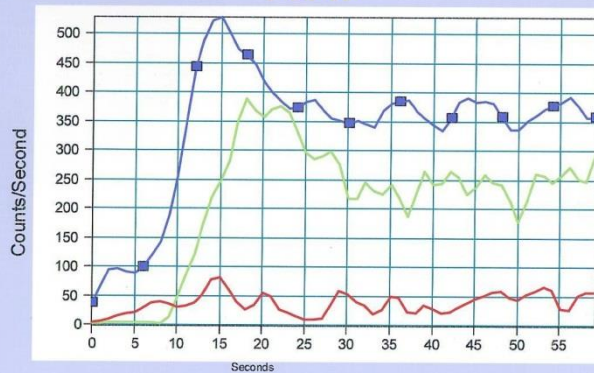

R.K Hydronephrosis

Scintigraphic evaluation of Hydronephrosis



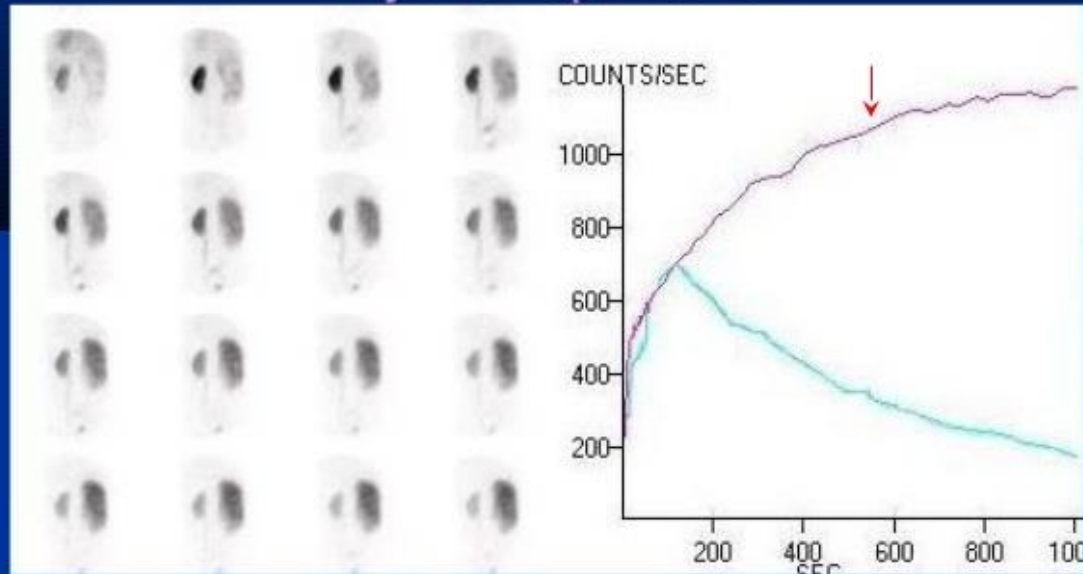

Showing obstructive hydronephrosis of the right kidney,
The arrow indicating a no response to intravenous diuretic.



05Nov2004

Rotate FLOW

2

3

4

5

6

7

8

9

10

11

12

13

14

15

16

17

18

19

20

21

22

23

24

25

26

27

28

29





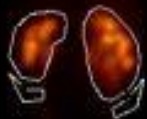

20

05Nov2004

UPTAKE RESULTS

TIME TO PEAK LT(sec): 1020.0
 TIME TO PEAK RT(sec): 1080.0
 % AT 2-3 MIN LT: 39.7
 % AT 2-3 MIN RT: 60.3

CLEARANCE RESULTS

T1/2 PRE LASIX LT(min): 0.0
 T1/2 PRE LASIX RT(min): 0.0
 T1/2 LASIX LT(min): 23.0
 T1/2 LASIX RT(min): -1308.0



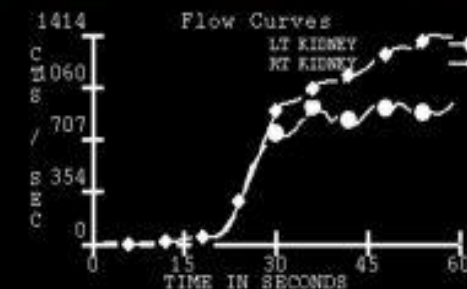

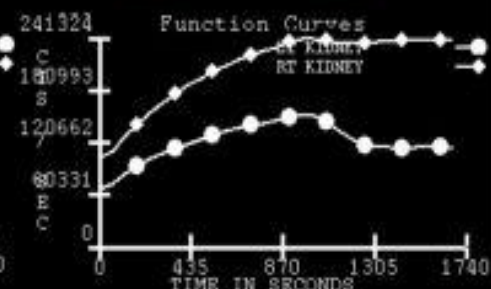

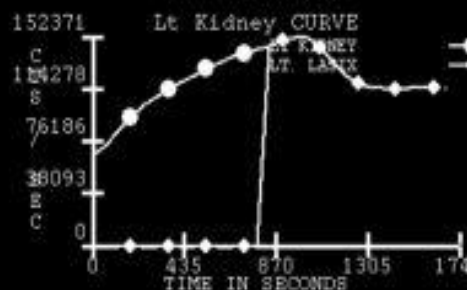

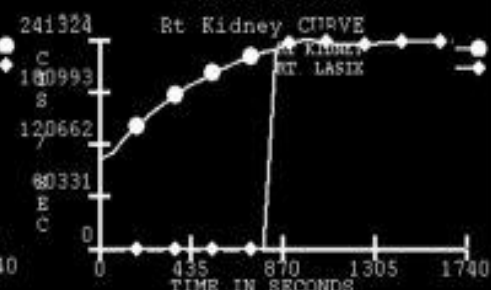

RENOVASCULAR HYPERTENTION(BASAL)



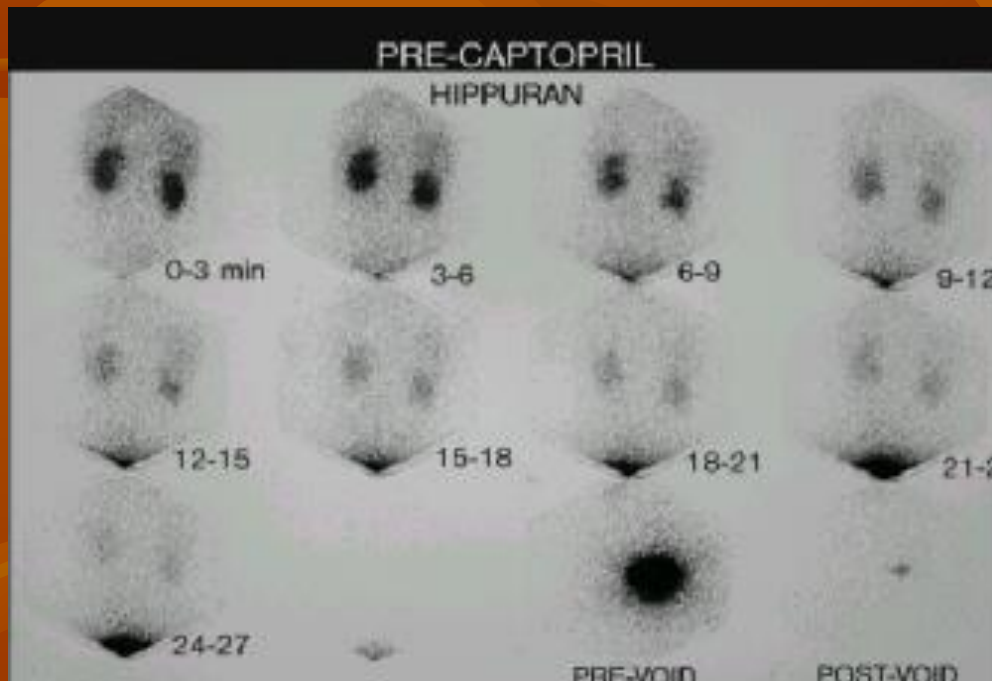

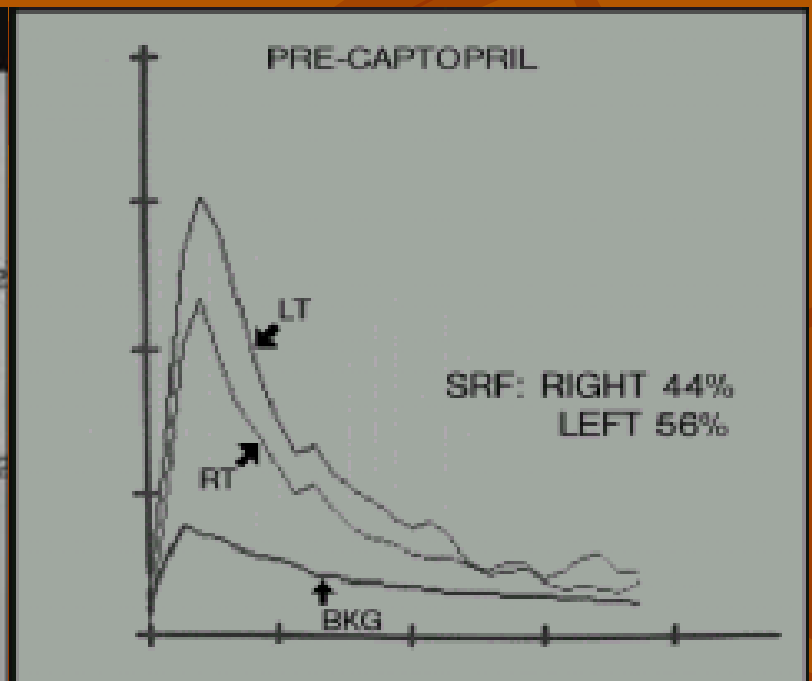

POST CAPTOPRIL



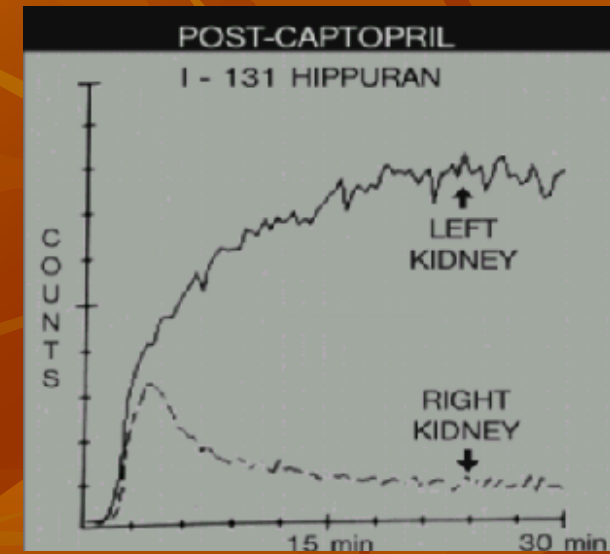

ANGIOGRAPHY

(LT.RENAL A.STENOSIS)



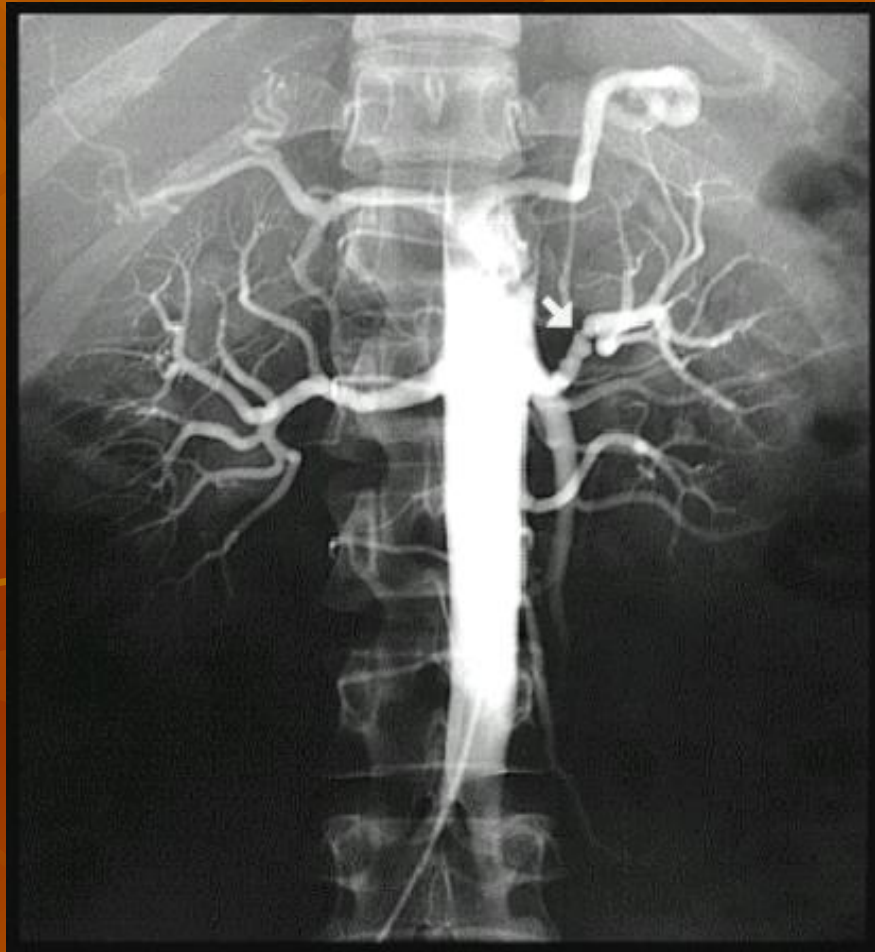

RENAL TRANSPLANT

■ COMPLICATIONS:

- * REJECTION
- * ACUTE TUBULAR NECROSIS(ATN)
- * OBSTRUCTION
- * LEAKAGE
- * THROMBOSIS
- * HEMATOMA



NORMAL T.KIDNEY



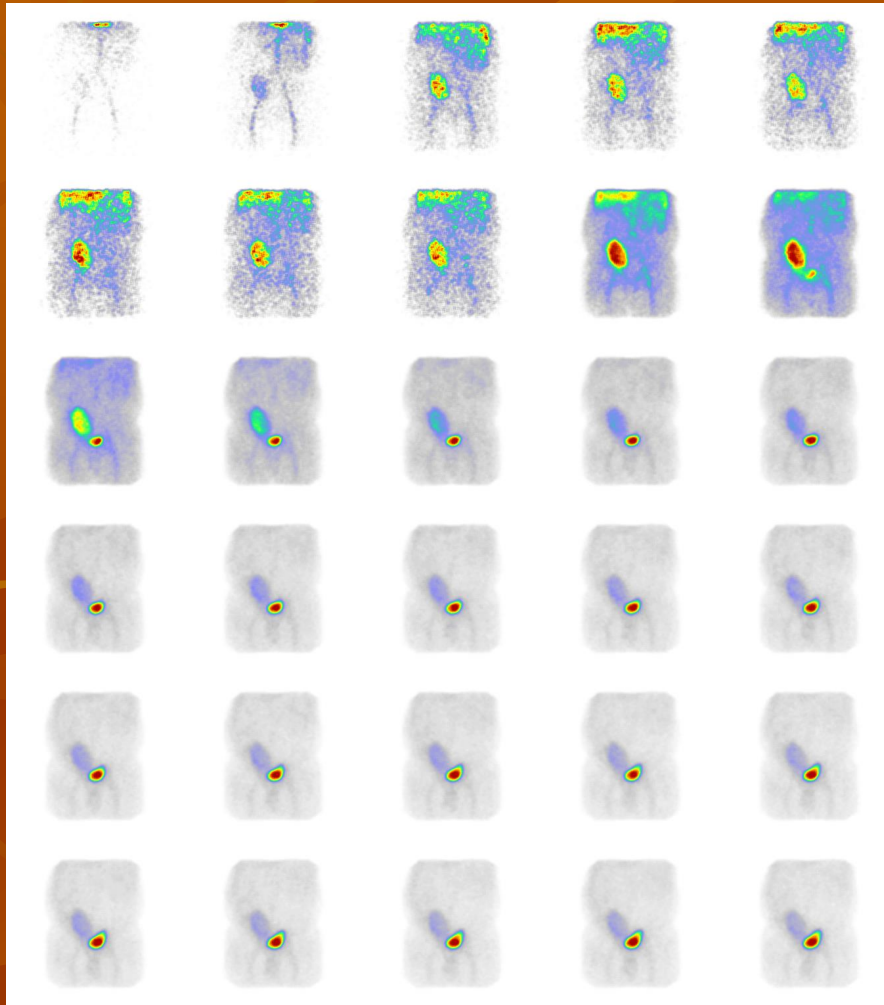

NORMAL T.RENAL SCAN (ANGIOGRAM)



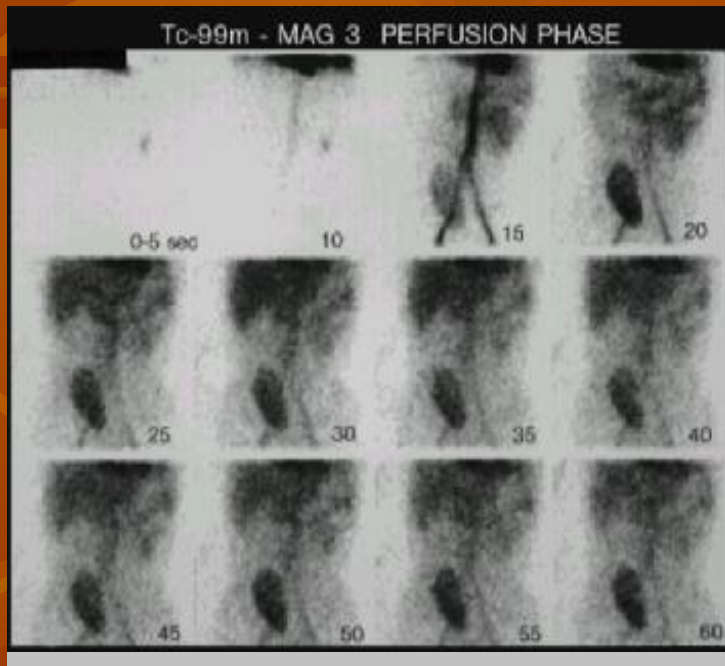

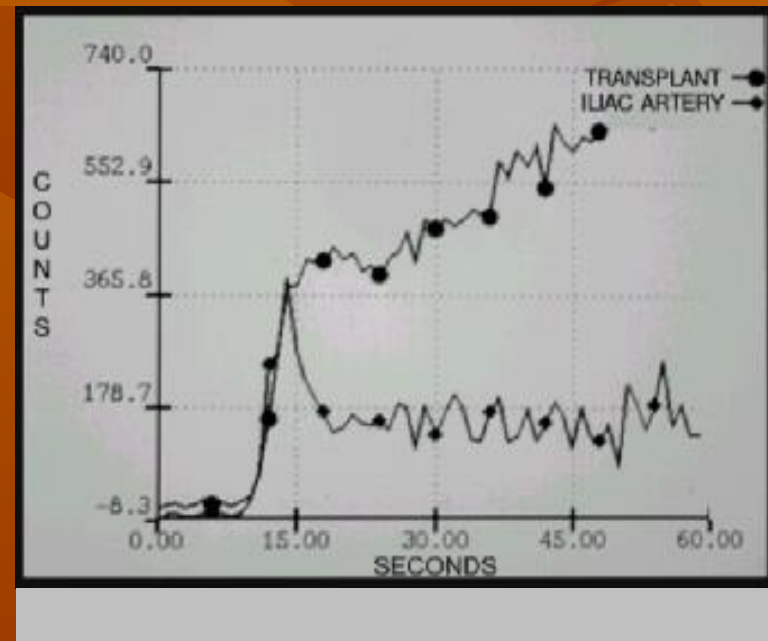

LONG TIME RENOGRAM

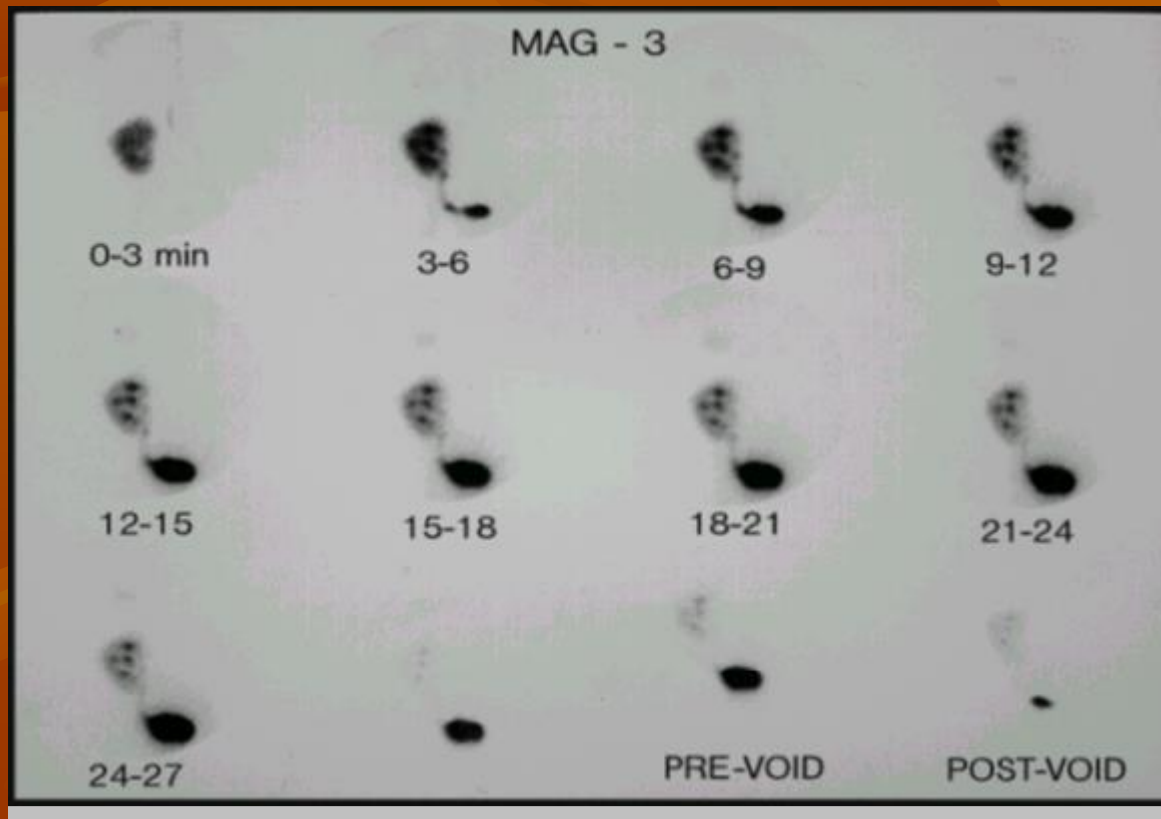

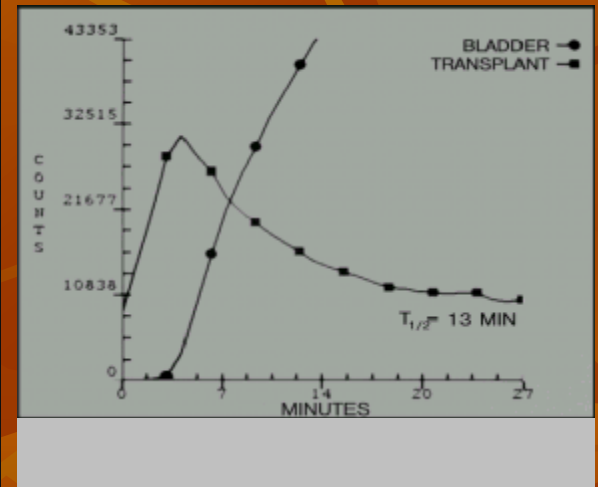

^{99m}Tc -MAG3

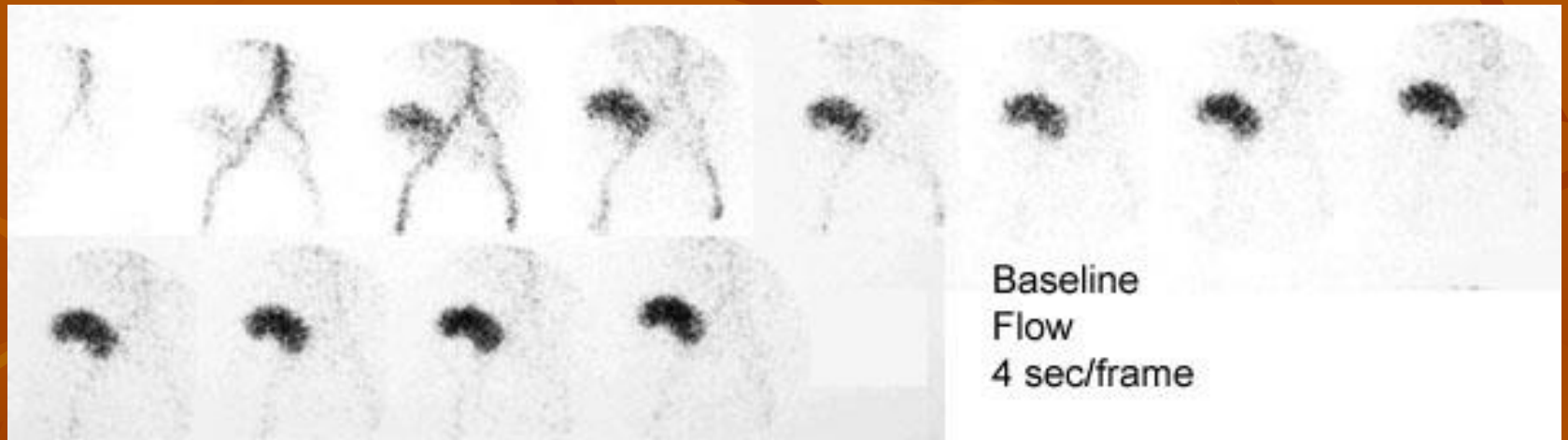

Acute rejection(99mTc-MAG3)

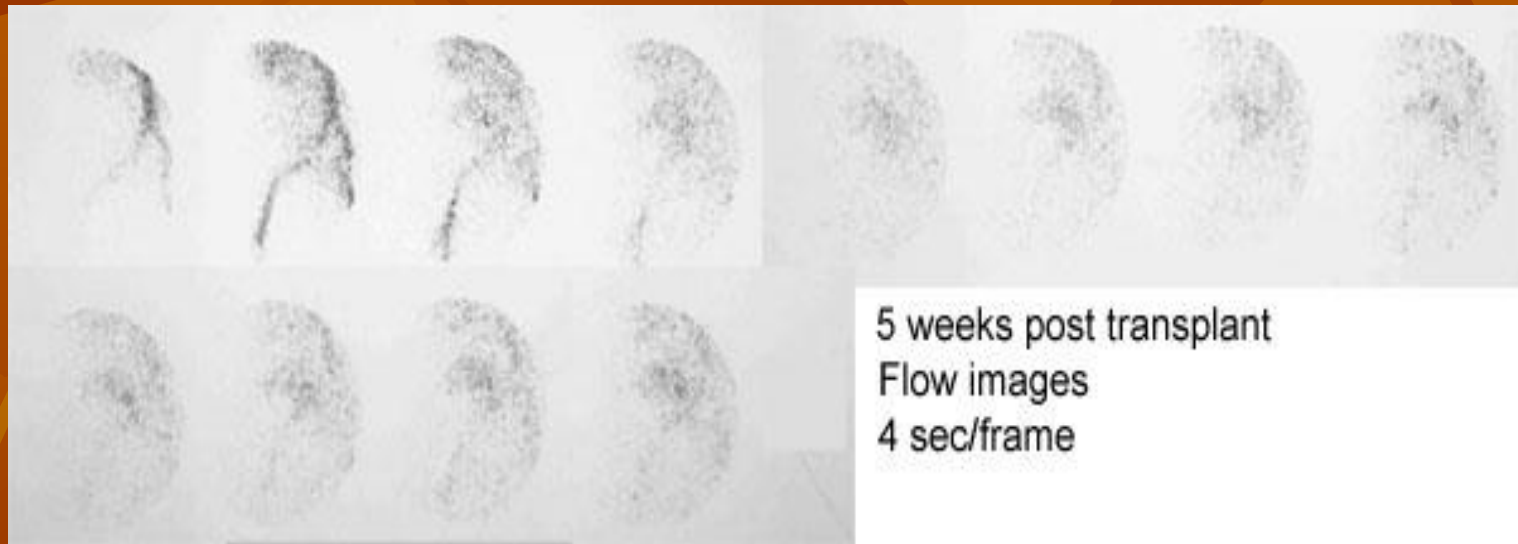

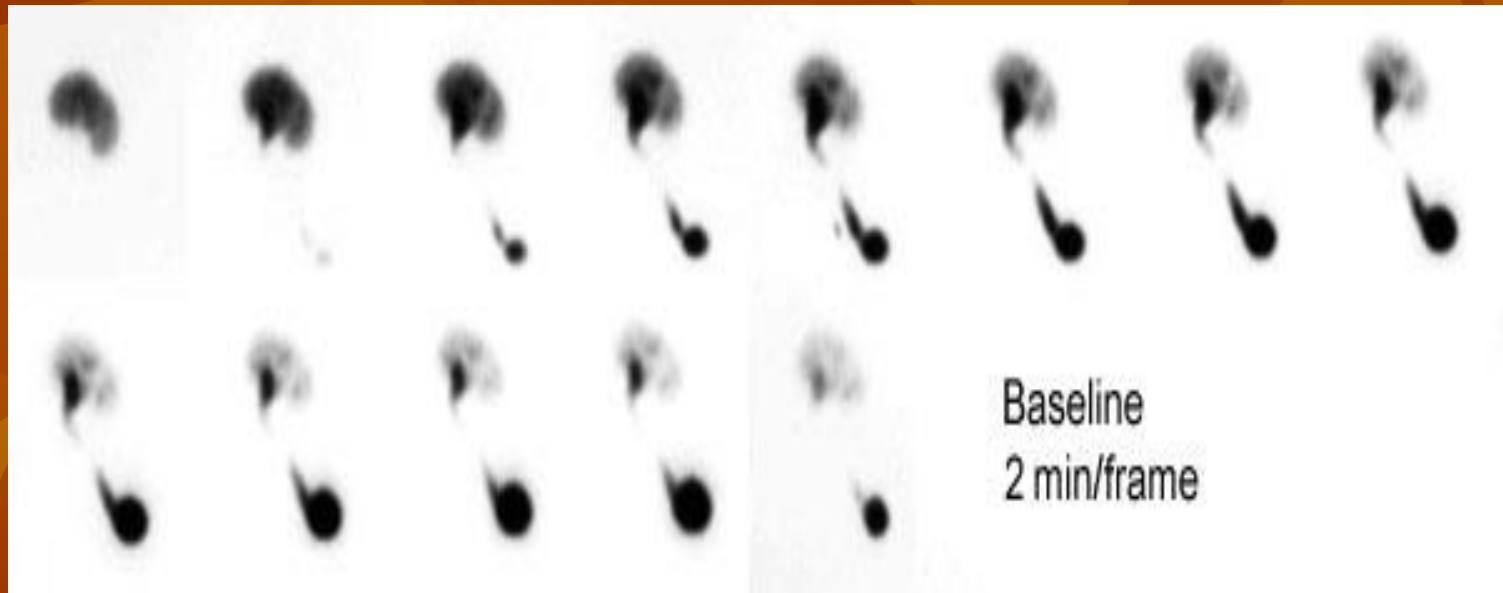

Renogram



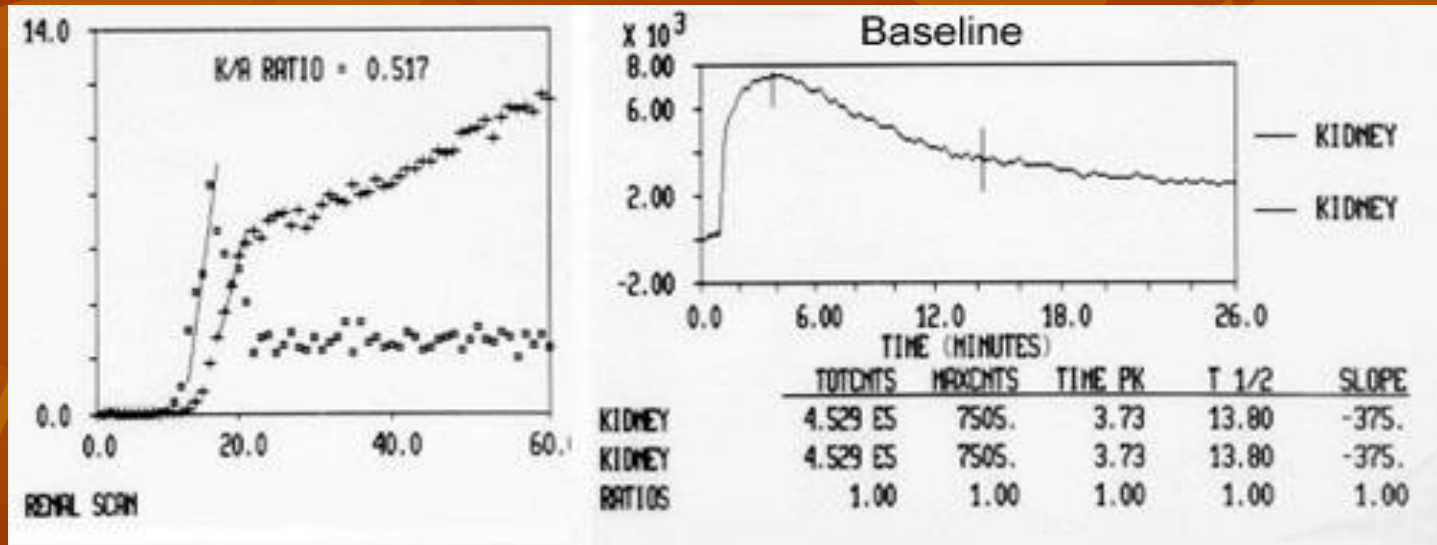

Acute rejection(99mTc-MAG3)



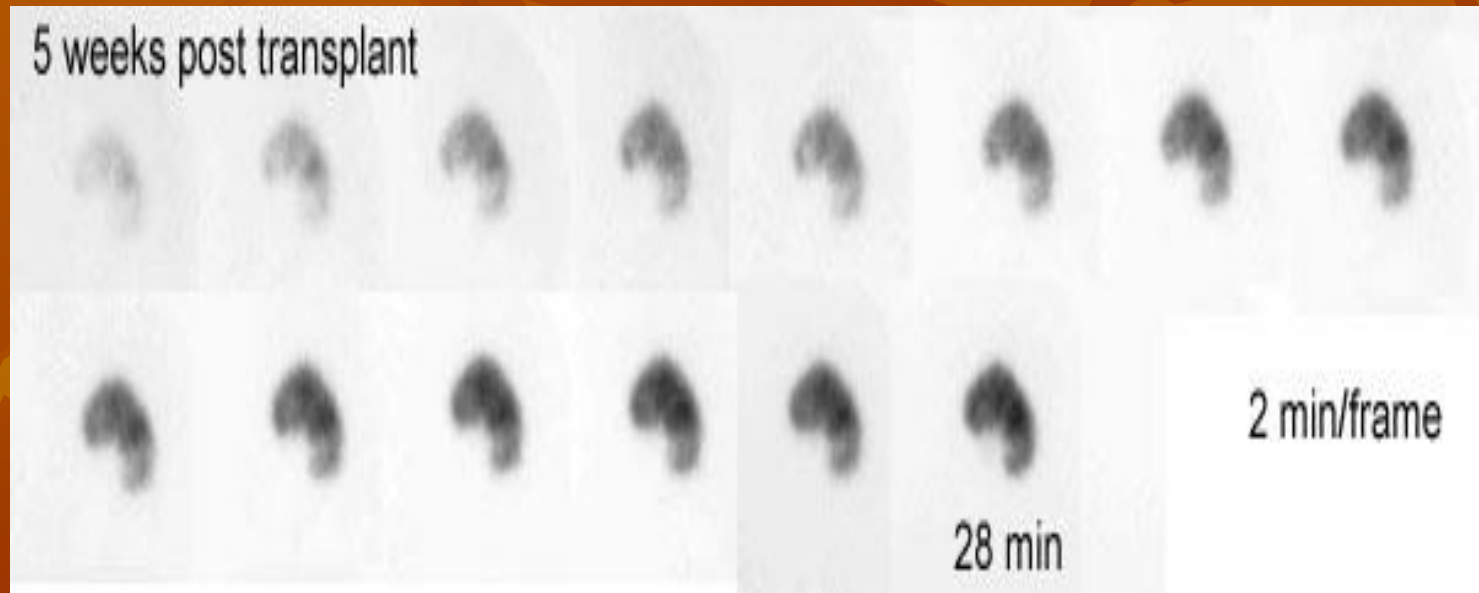

Renogram



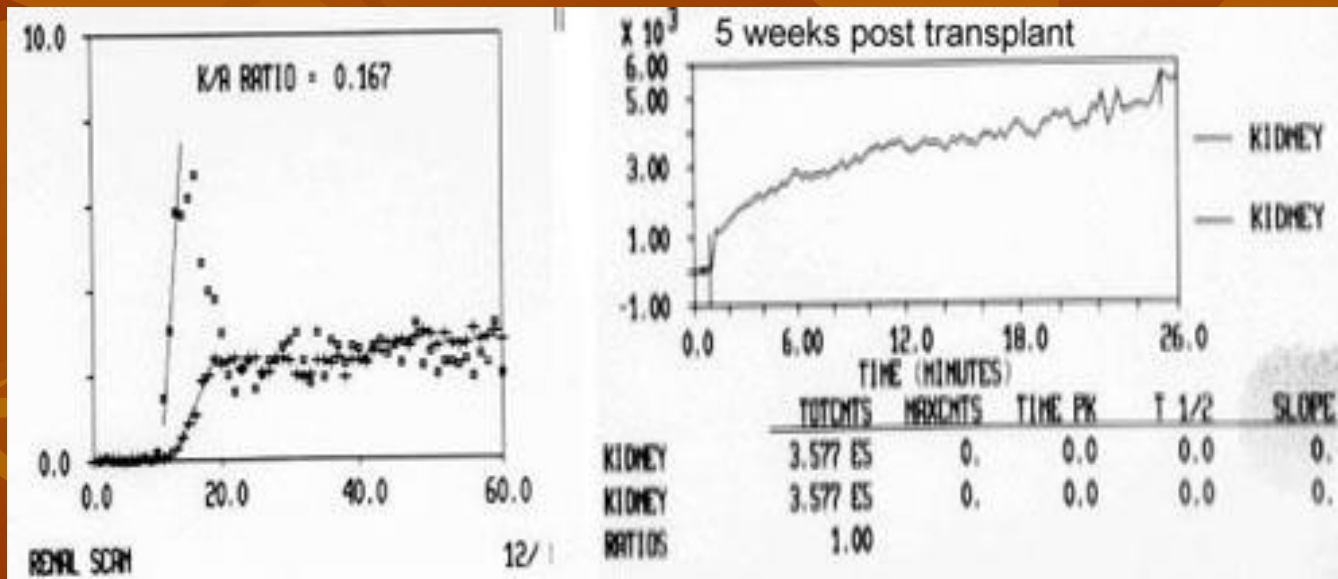

POST CAPTOPRIL



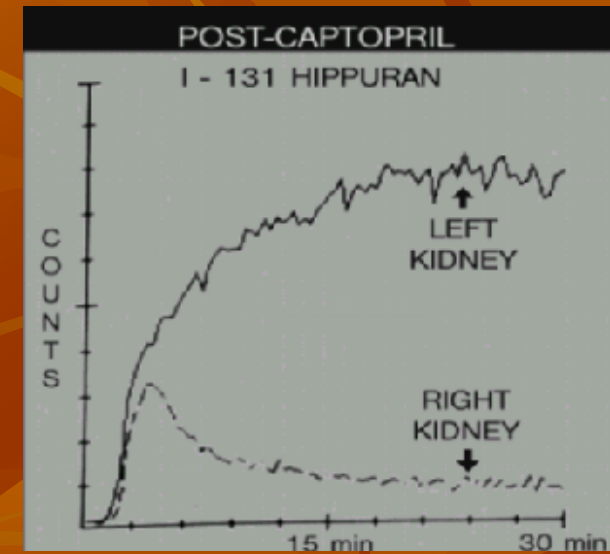

ANGIOGRAPHY

(LT.RENAL A.STENOSIS)



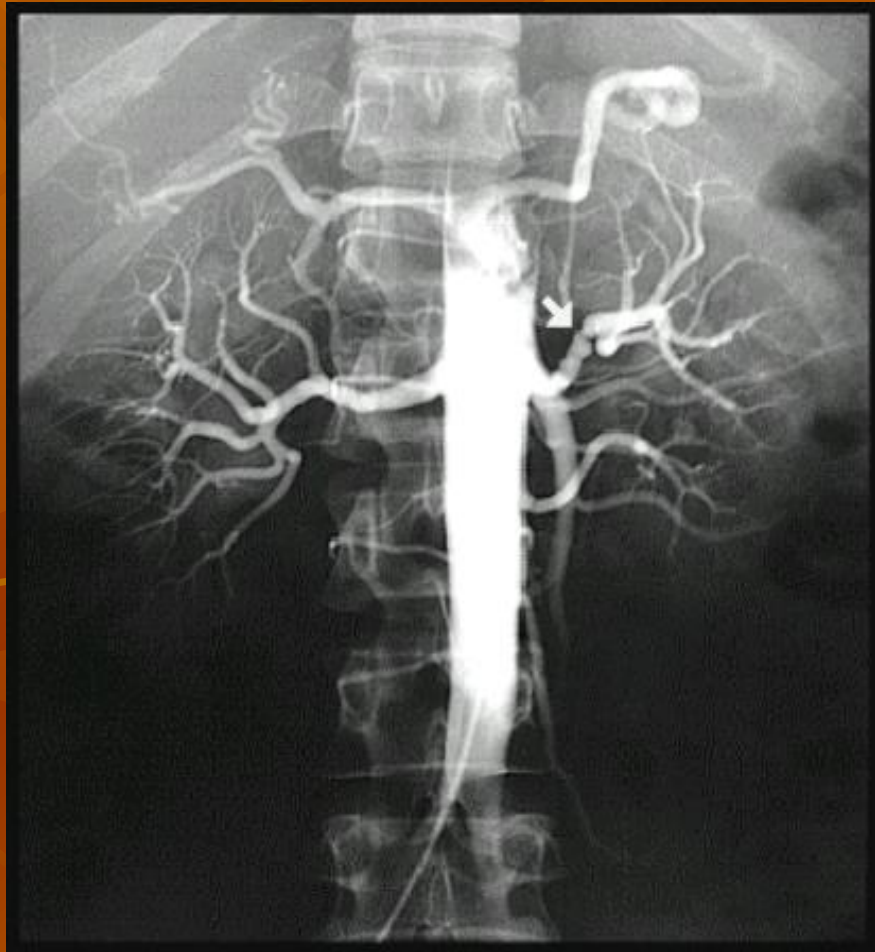

RENAL TRANSPLANT

■ COMPLICATIONS:

- * REJECTION
- * ACUTE TUBULAR NECROSIS(ATN)
- * OBSTRUCTION
- * LEAKAGE
- * THROMBOSIS
- * HEMATOMA



NORMAL T.KIDNEY



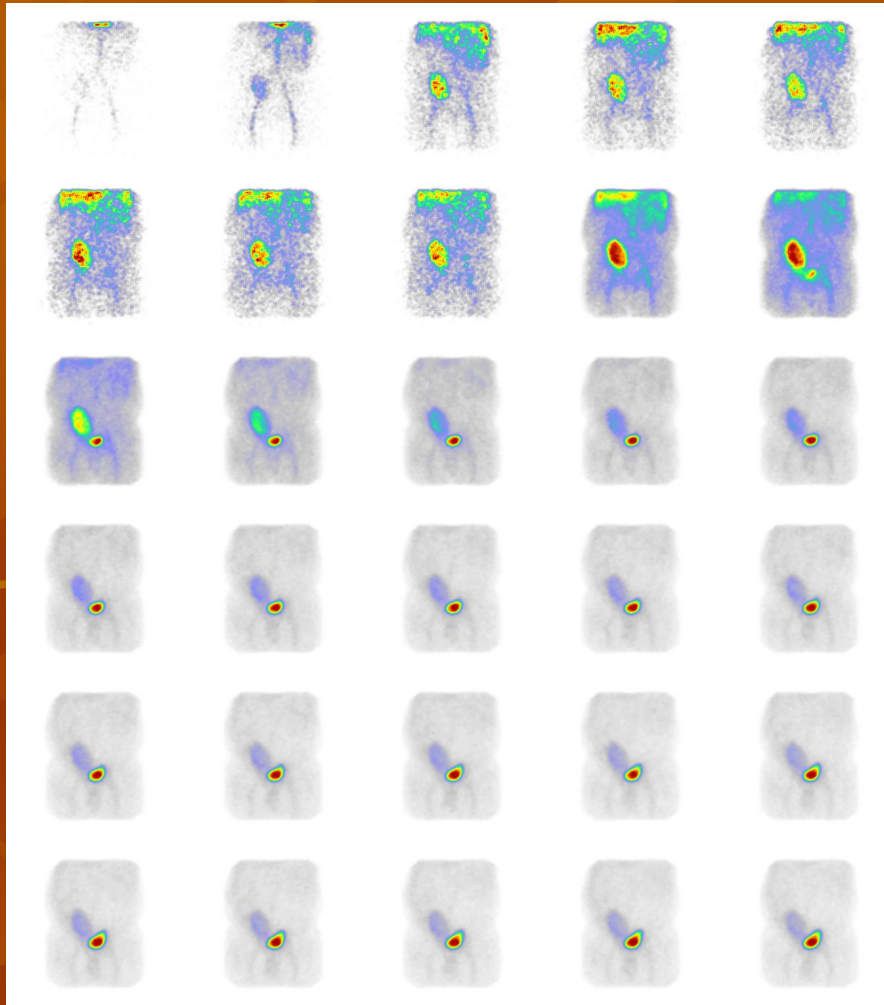

NORMAL T.RENAL SCAN (ANGIOGRAM)



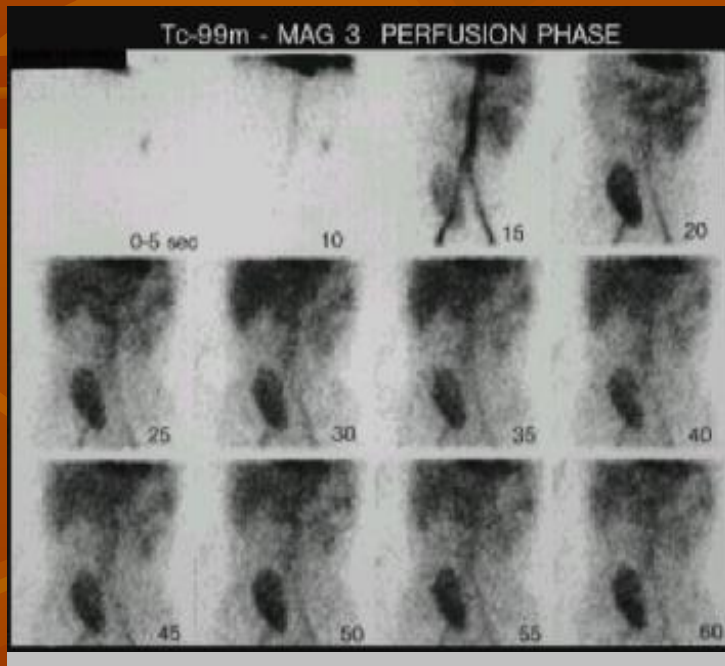

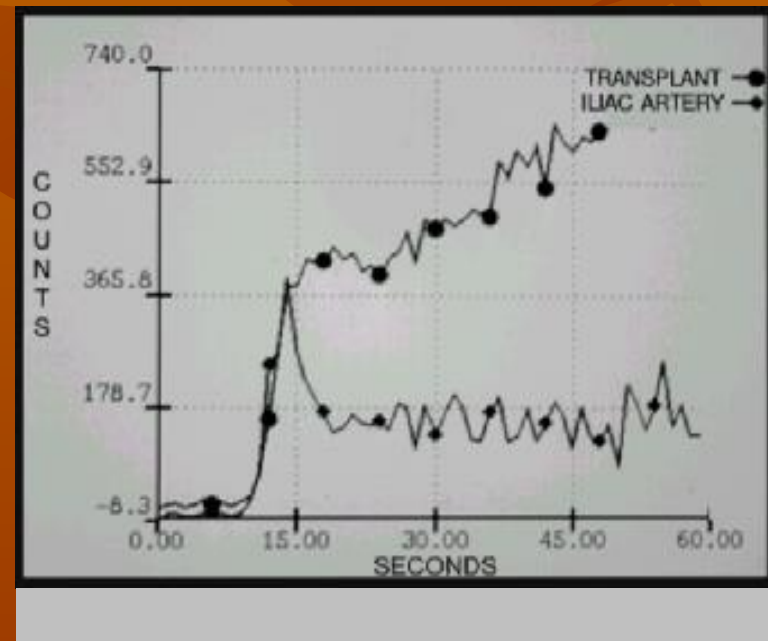

LONG TIME RENOGRAM

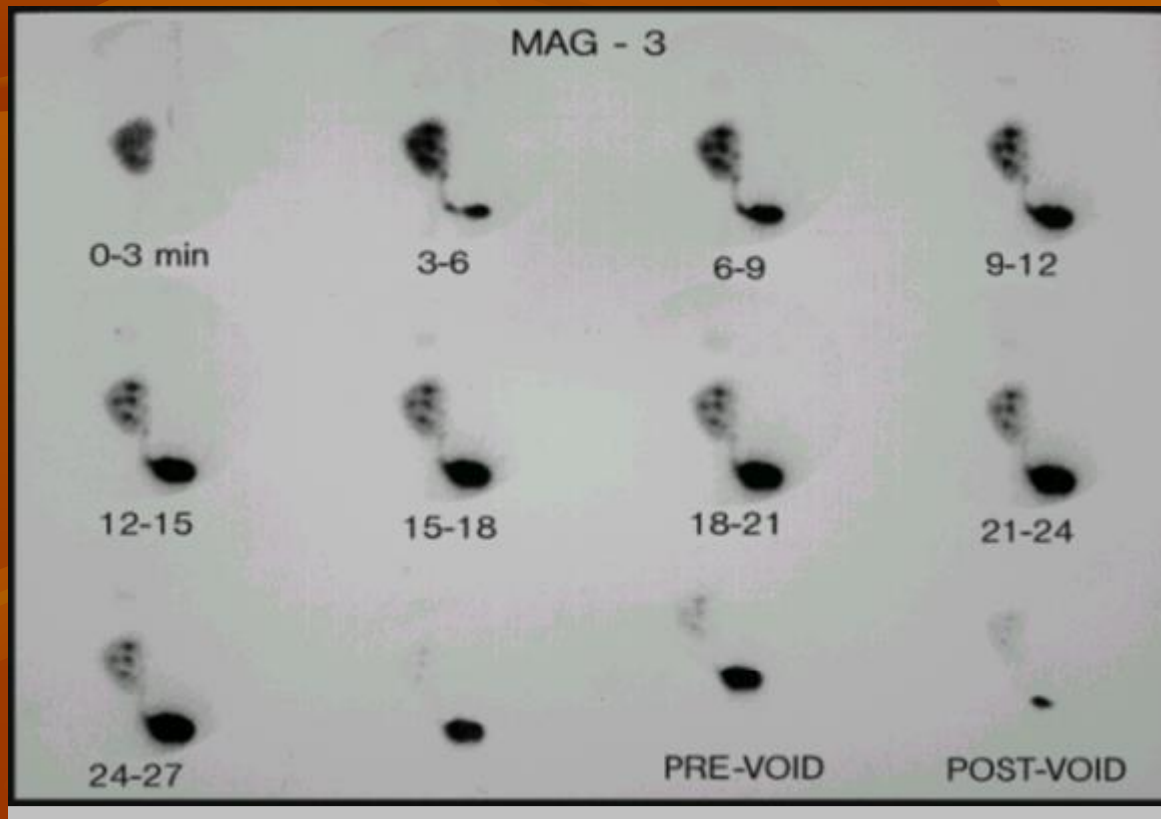

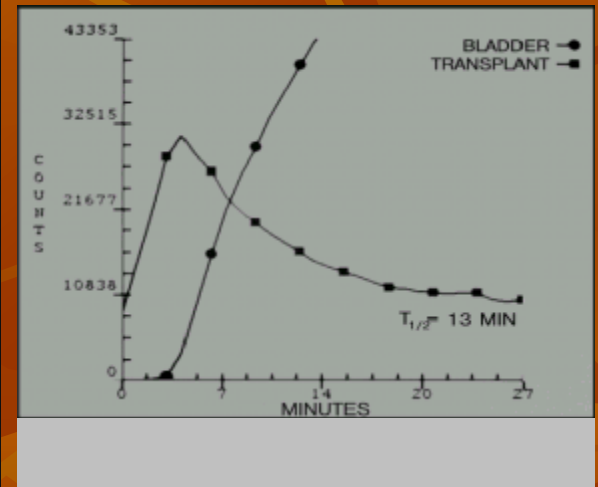

^{99m}Tc -MAG3

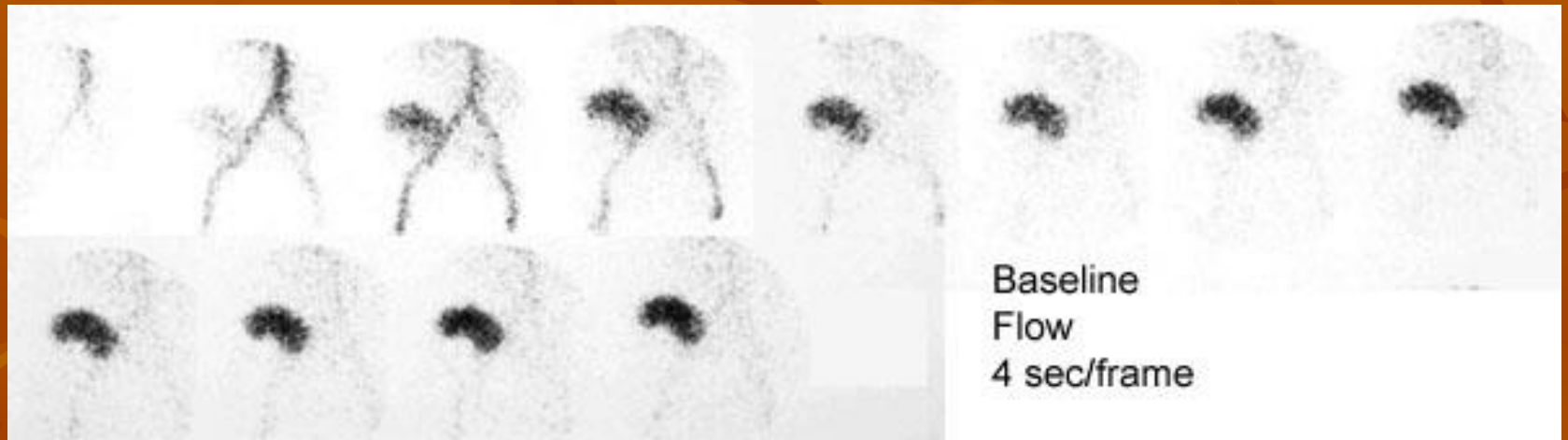

Acute rejection(99mTc-MAG3)

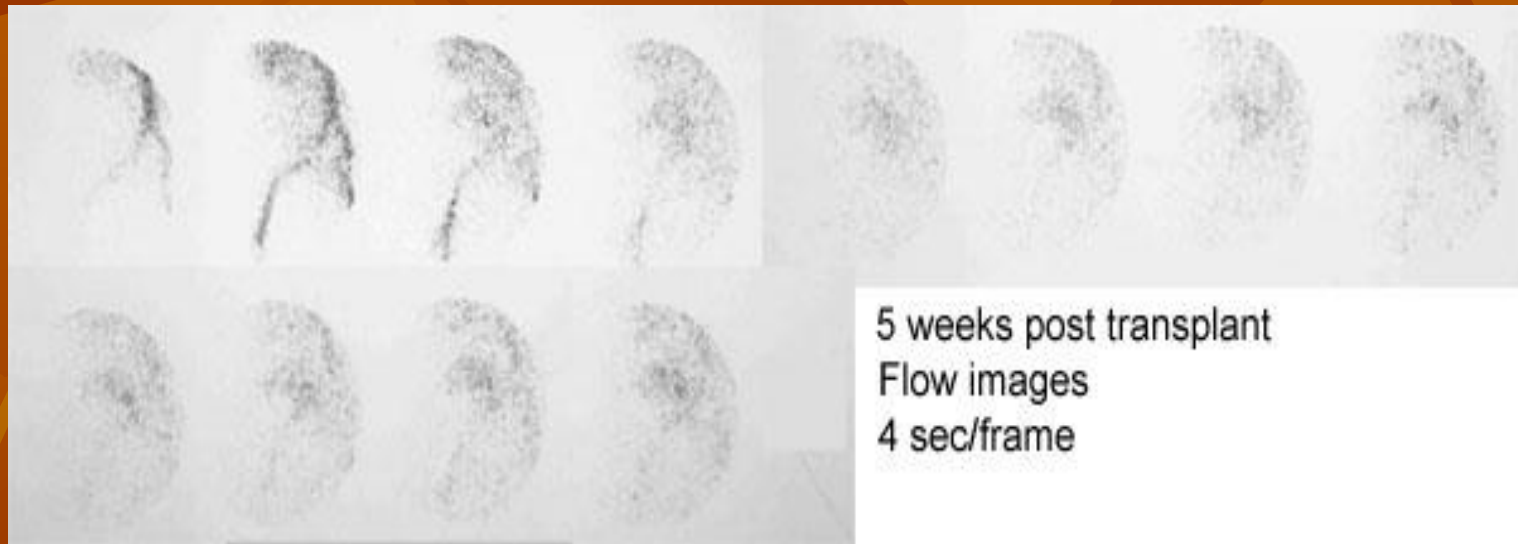

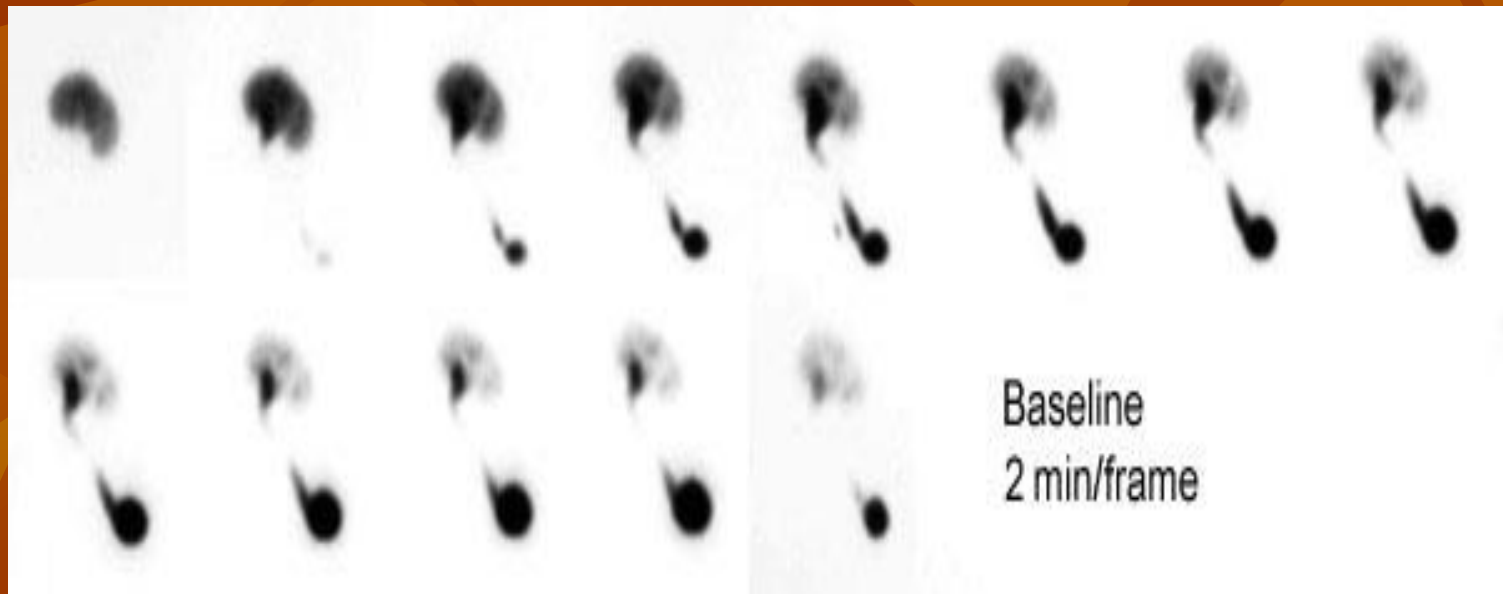

Renogram



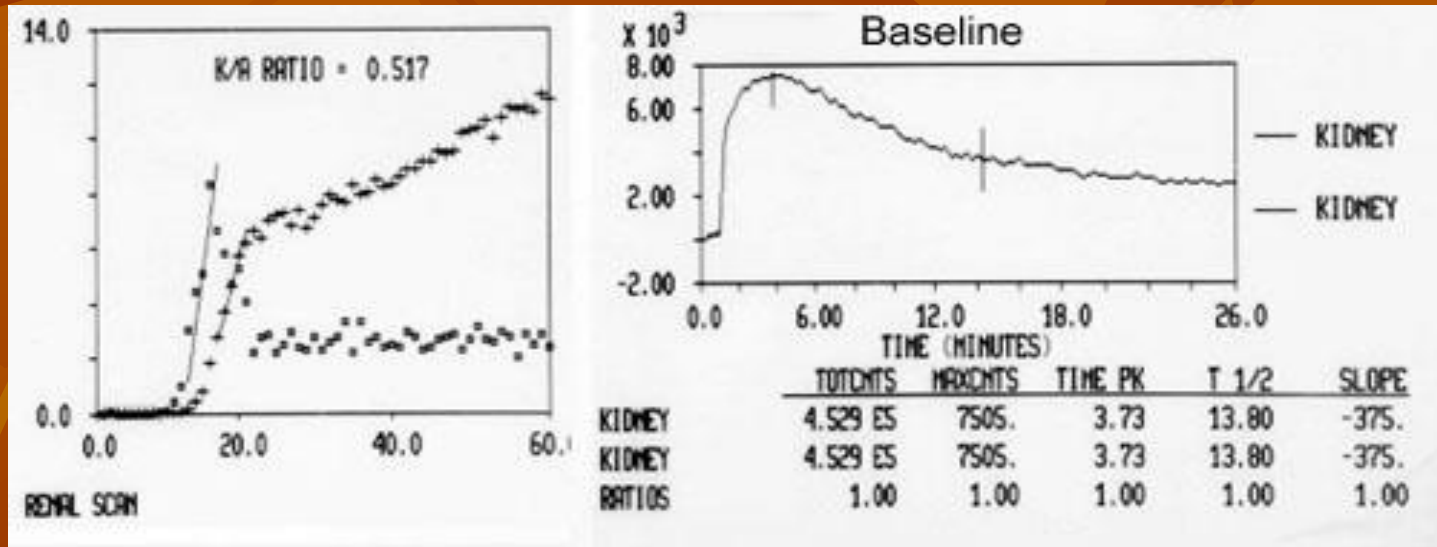

Acute rejection(99mTc-MAG3)



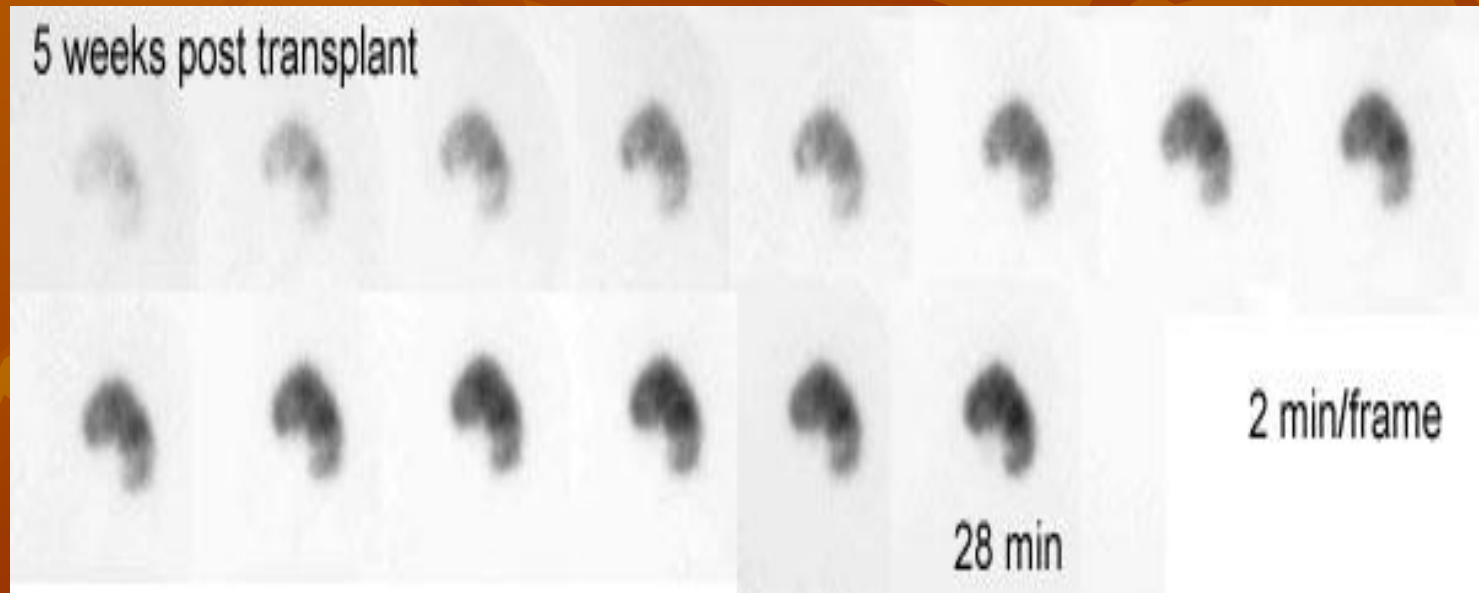

Renogram



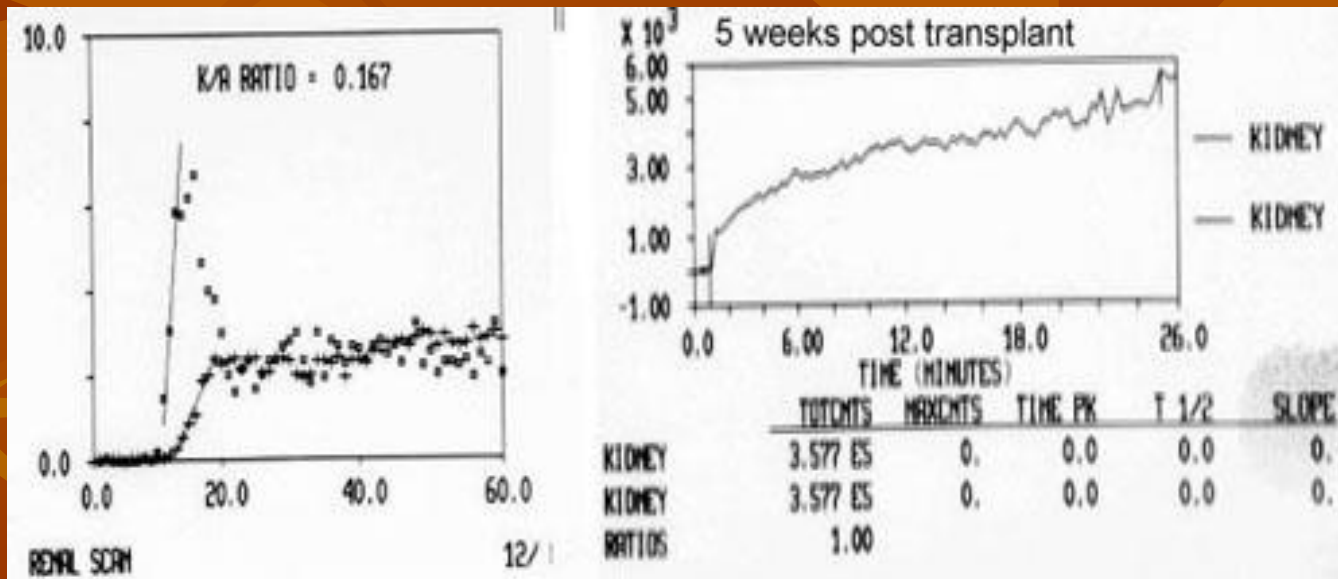

ACUTE REJECTION

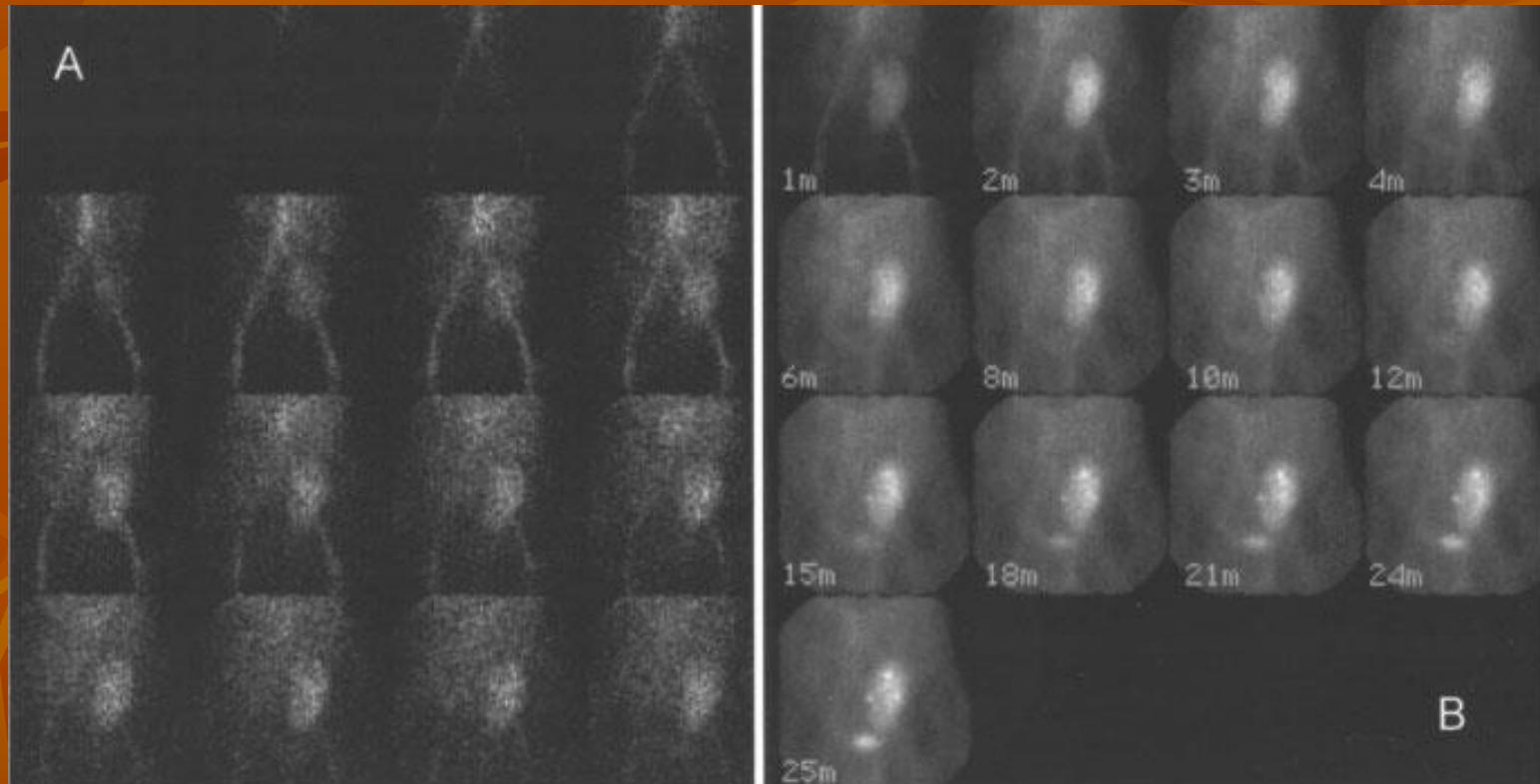

Figure 2 – Renal scintigraphic study with ^{99m}Tc -DTPA of a patient with acute rejection. A) Flow phase. Note the moderate reduction of the flow to the graft. B) Functional phase. There is moderately reduced accumulation, concentration and excretion of the radiotracer.



ATN(post cadaveric renal transplantation)

Perfusion



ATN(post cadaveric renal transplantation)

Renogram



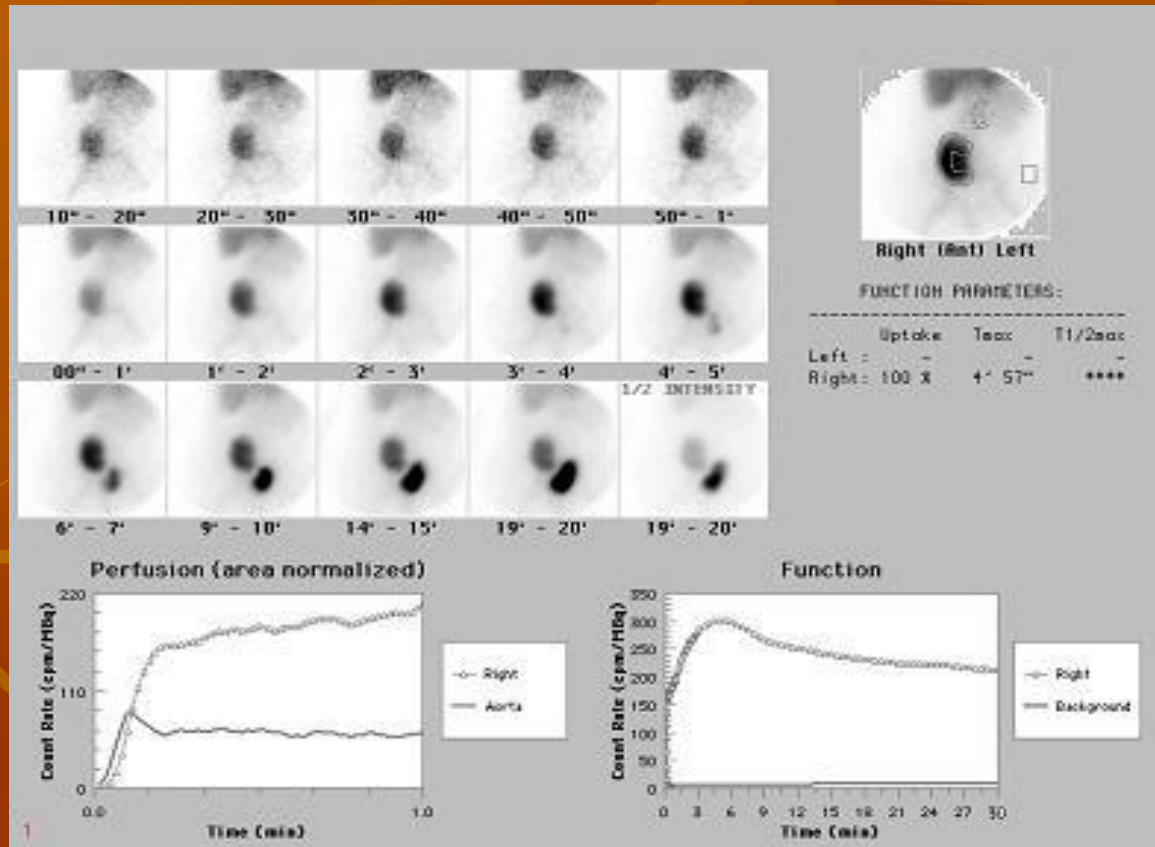

ATN

(ONE DAY POST CADAVERIC TRANSPLANT)



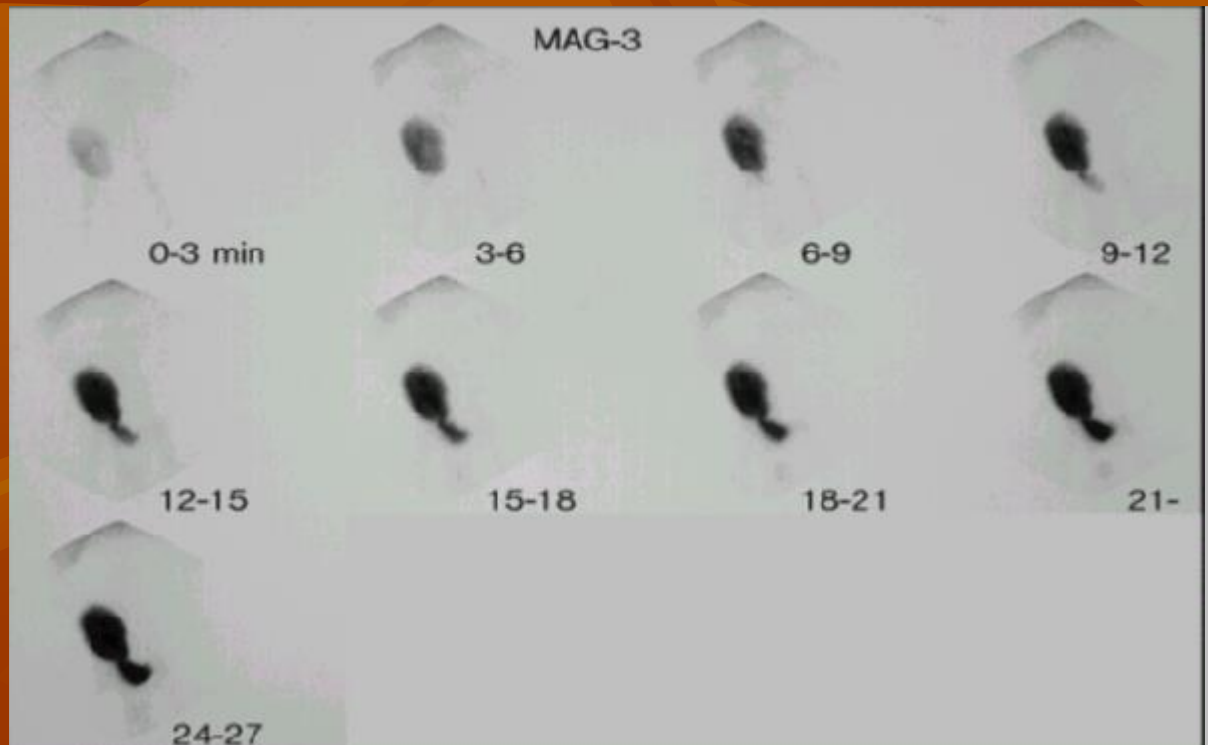

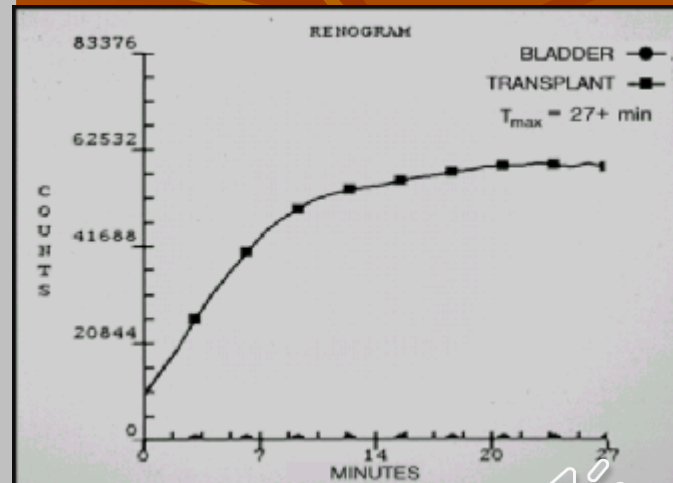

Obstruction

Patient Name: SEYEDLAR, AKBAR
Study Date: 1/22/2017

Patient ID: 2231

DOB: 1/22/1999

Study Name: Renal Scan

Renal 1/22/2017



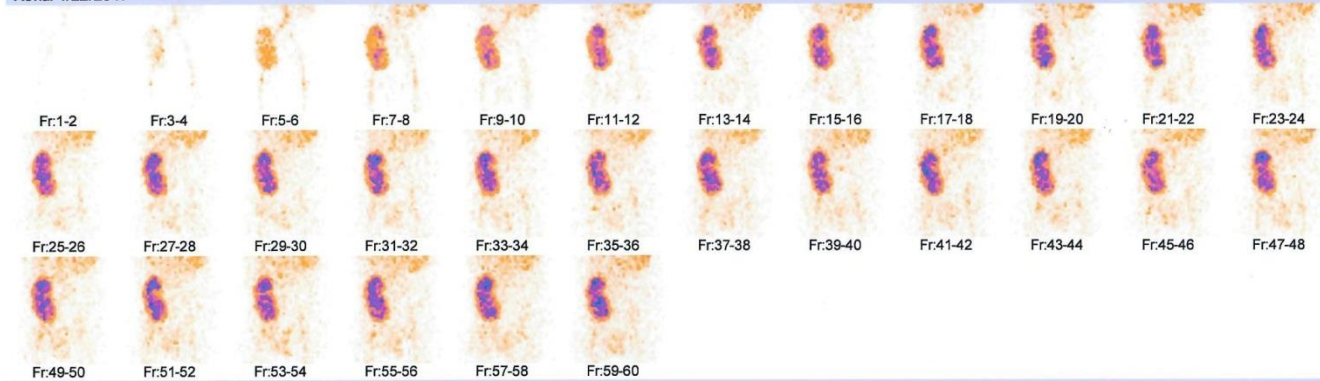

Phase 1

Renal 1/22/2017



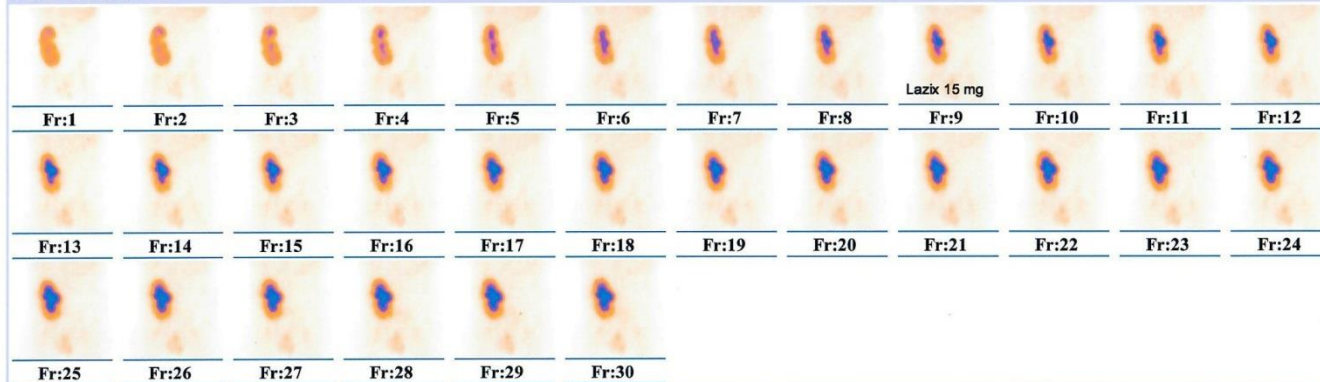

Phase 2



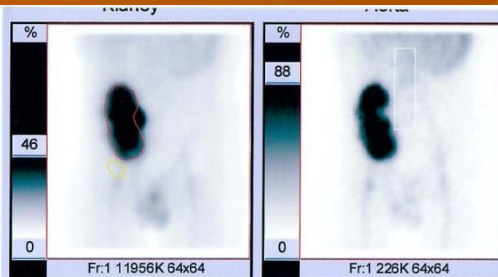

Table of Patient Parameters

Parameters	Values
Renal Protocol	Gates GFR (DTPA)
Kidney Depth Method	Manual
Patient Name	SEYEDLAR, AKBAR
Patient ID	2231
Sex	Male
Age	18
Height	150.0 cm
Weight	55.0 kg
Body Surface Area	1.53 m ²
Reference BSA	1.73 m ²
Split Uptake Interval (min)	2.0 - 3.0
Radiopharmaceutical	0.0 mCi 99m Technetium DTPA
Presyringe Counts (Kcpm)	2437
Postsyringe Counts (Kcpm)	142
Net Injected Counts (Kcpm)	2295
Method	Adult
Hematocrit	0.00

Table of Result Summary

Parameters	Left	Right	Total
Kidney Counts (cpm)			117797
Kidney Depth (cm)			4.300
Uptake (%)			5.133
GFR (ml/min)			43.5
Normalized GFR (ml/min)			49.1
GFR Low Normal (ml/min)			90.0
Mean GFR (ml/min)			118.0
Time of Max (min)			29.0
Time of ½ Max (min)			

Transplant
Background

Kidney

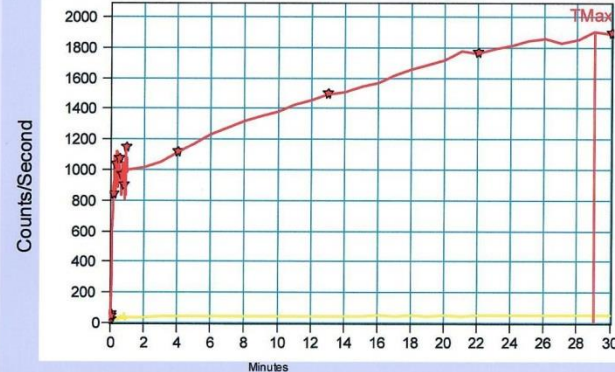

Transplant
Aorta

Flow



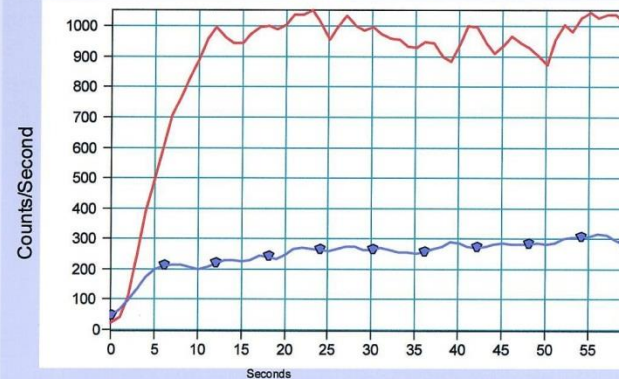

T.Kidney - Leakage



URINARY LEAKAGE



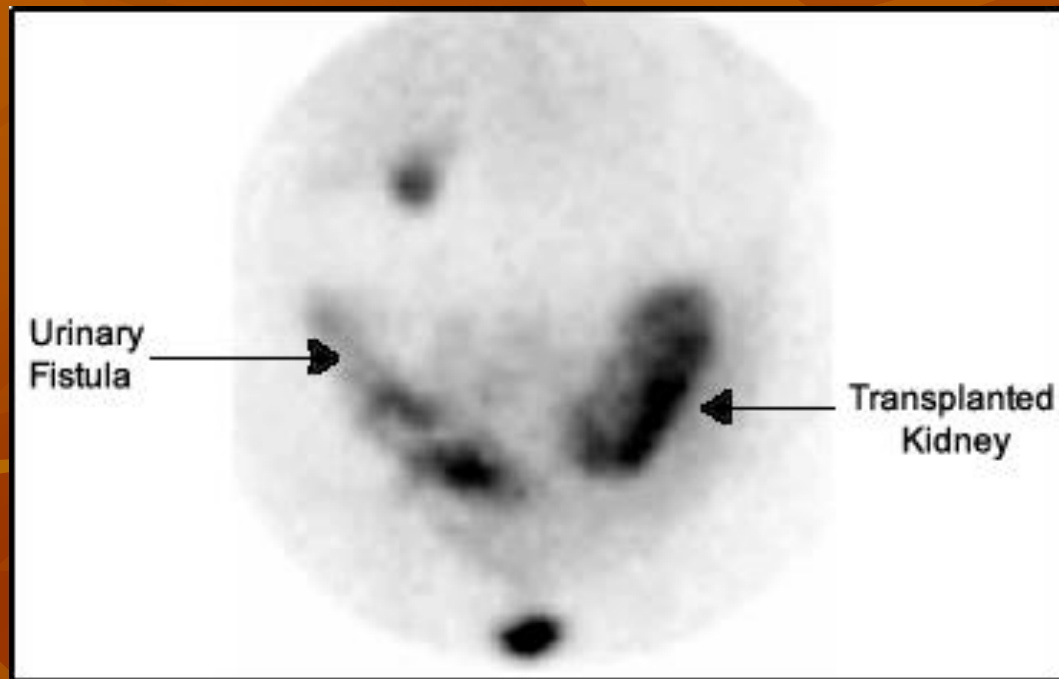

URINARY LEAKAGE (DISTAL URETER)



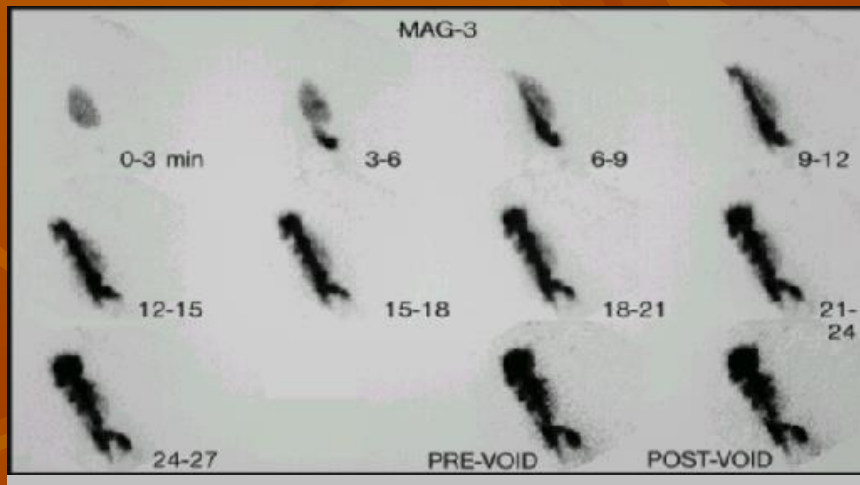

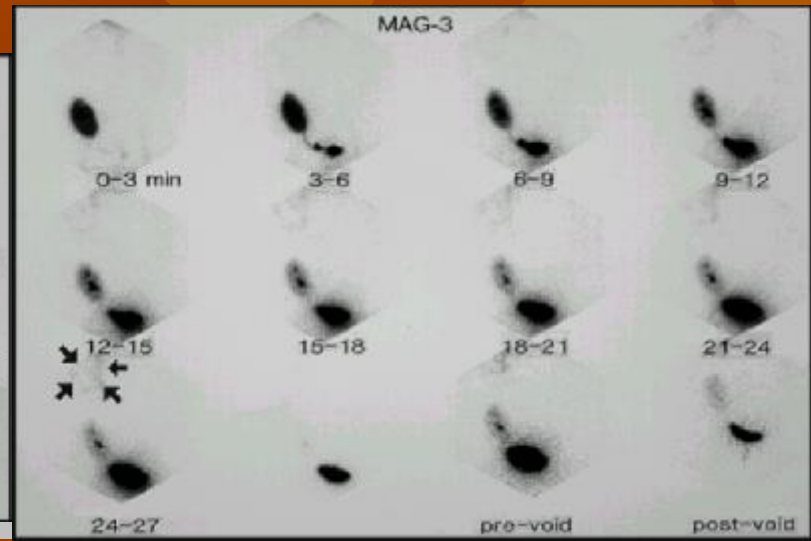

Normal DMSA Scan



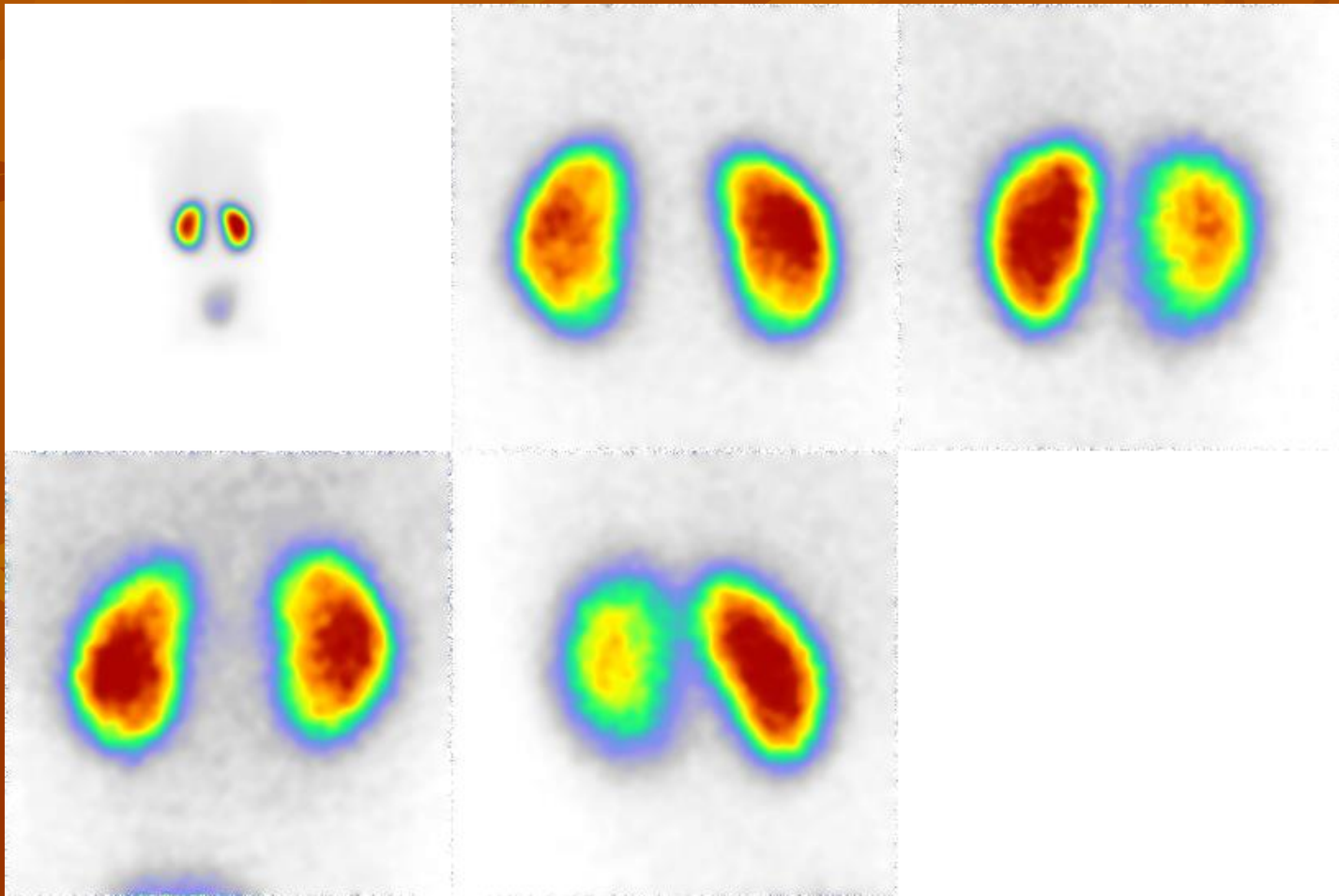

Normal 99mTc-DMSA Scan



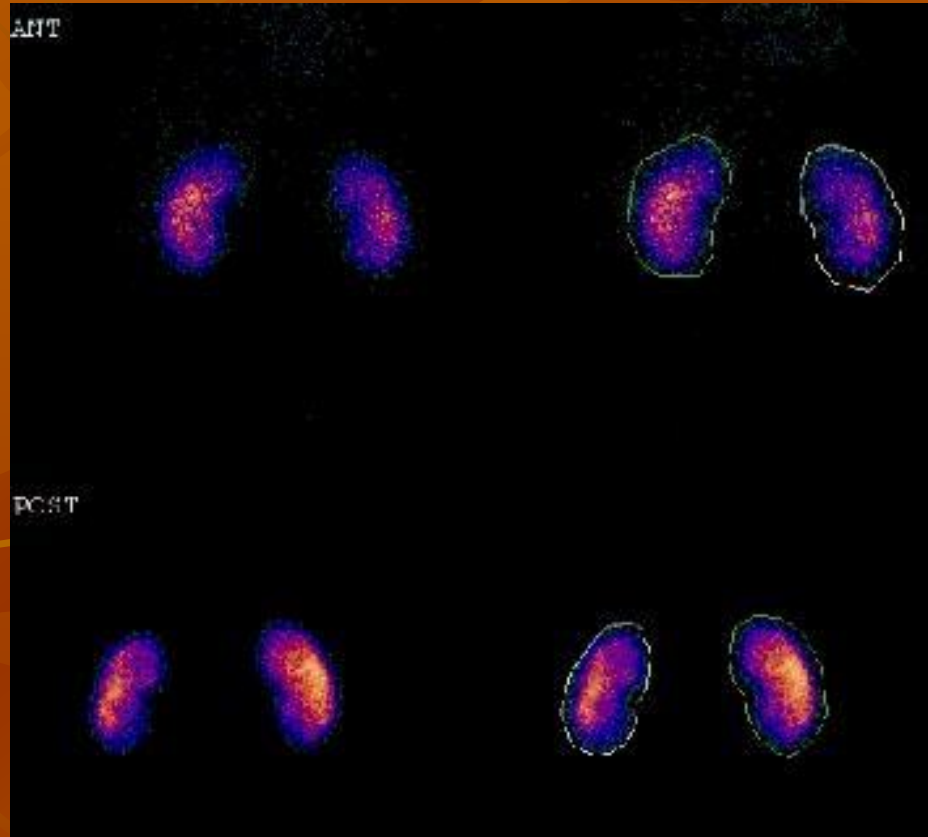

Acute Pyelonephritis



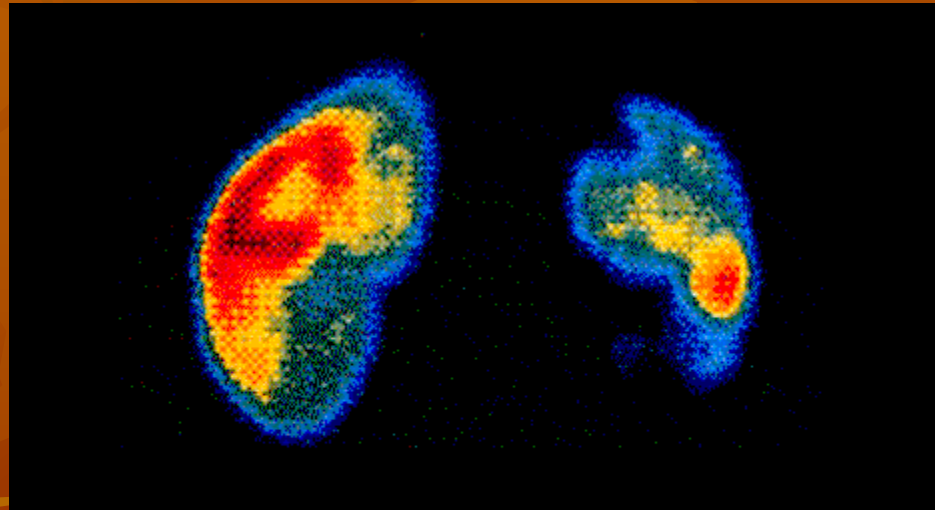

Acute pyelonephritis on radionuclide scan Renal scintigraphy with ^{99}Tc -DMSA in a patient with acute pyelonephritis showing large defects in the upper and lower poles of the right kidney (which is on the right side in this view). Note smaller defects in the lower and upper pole of the left kidney, indicating that pyelonephritis, although clinically right-sided, was in fact bilateral. Courtesy of Alain Meyrier, MD.



CORTICAL SCAR OF RT.KIDNEY



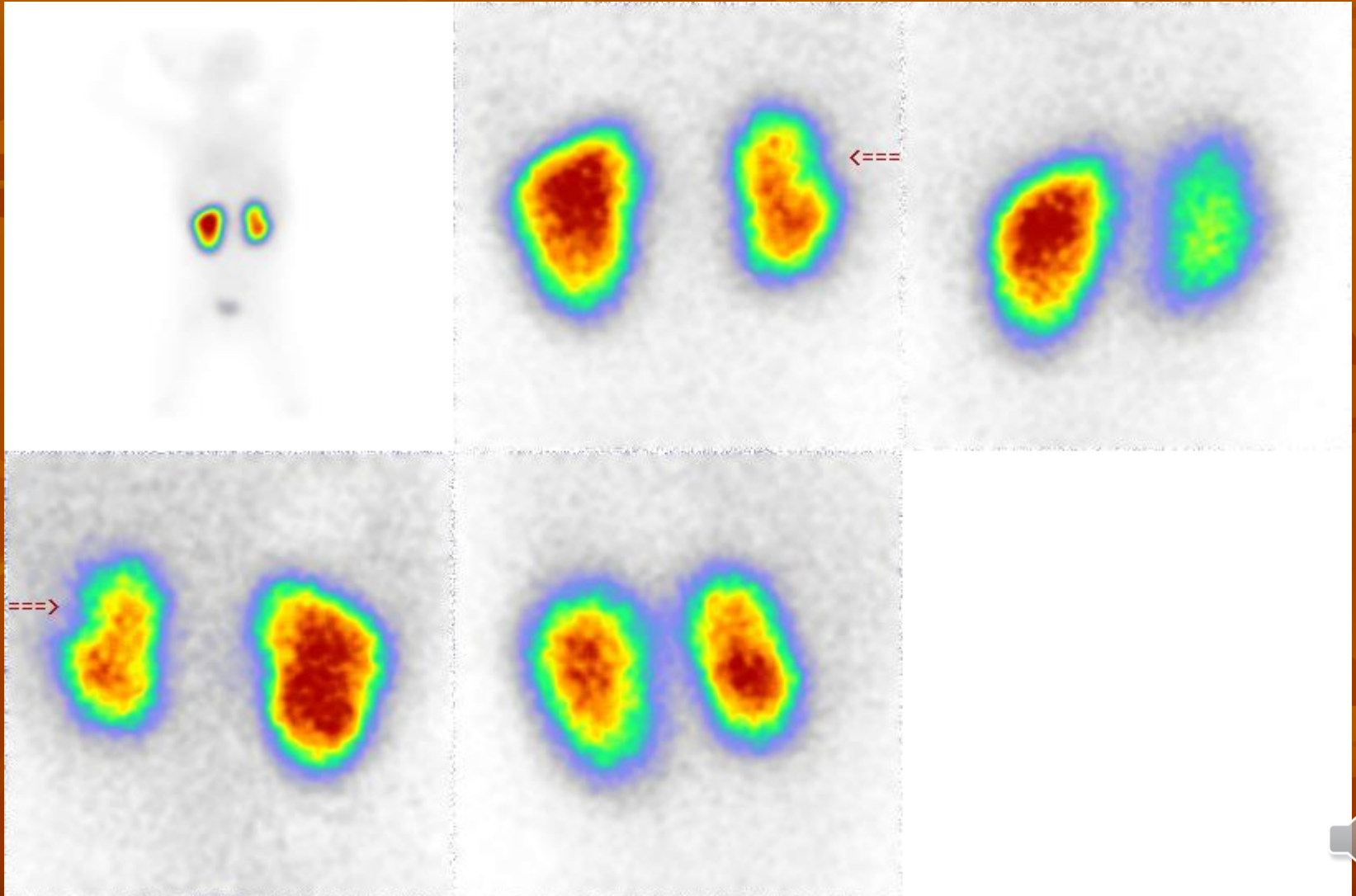

^{99m}Tc -DMSA

Normal variants

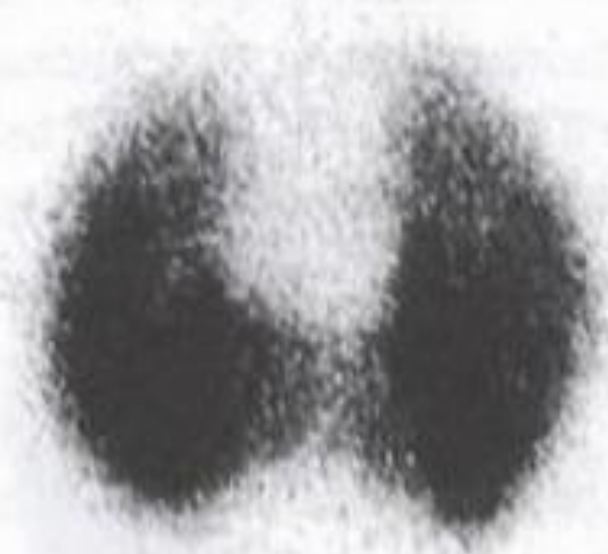

Fig. 25.6 Horseshoe kidney demonstrated on an anterior DMSA study.

^{99m}Tc -DMSA

Normal variants



Non functioning Lt.Kidney



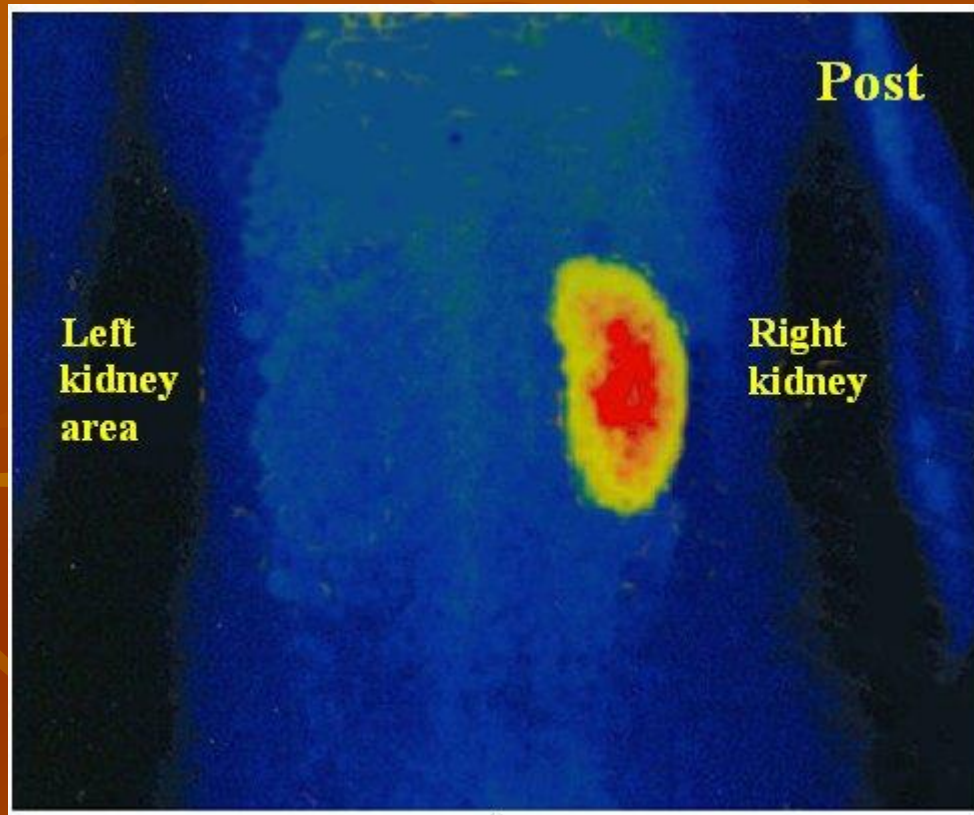

Lt. V.U reflux

Imam Reza Nuclear Medicine Department

Filling Phase 2/13/2014

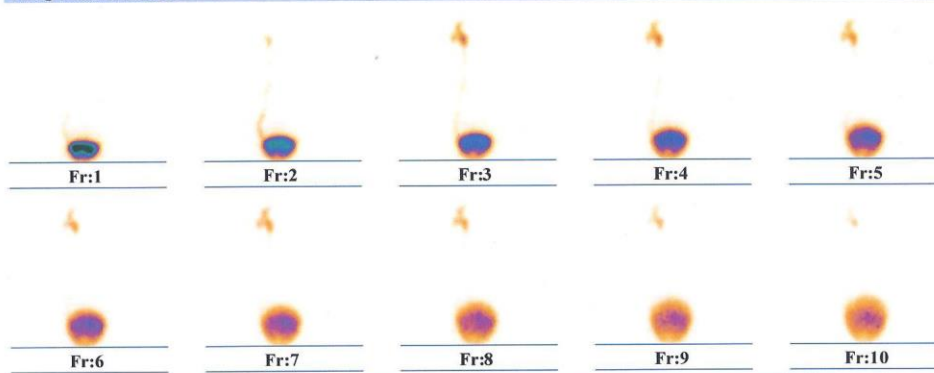

Filling Phase 2/13/2014

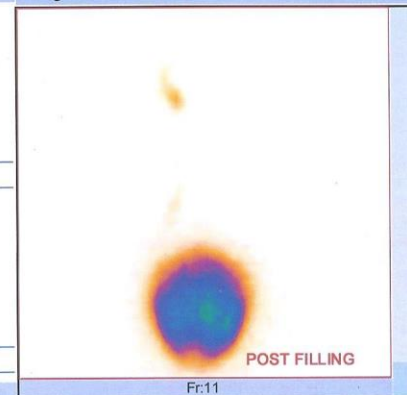

(B:0%,T:70%)

Voiding Phase 2/13/2014



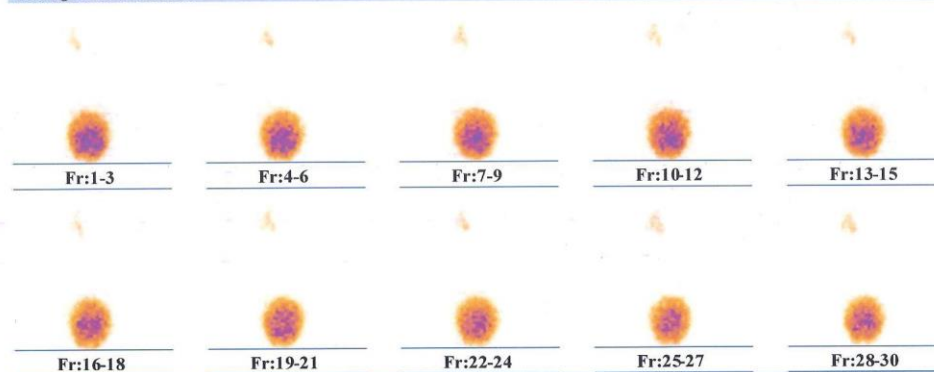

Voiding Phase 2/13/2014



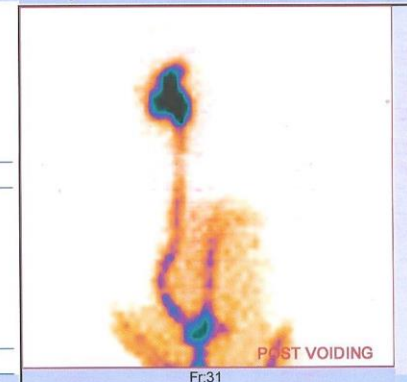

(B:0%,T:42%)

Patient Name: HAMRAHI, MASOUMEH
Study Name: Voiding Cystogram

Patient ID: 1884
Study Date: 2/13/2014

Age: 010Y

VESICOURETERAL REFLUX

PERTECHNETATE FILLING PHASE



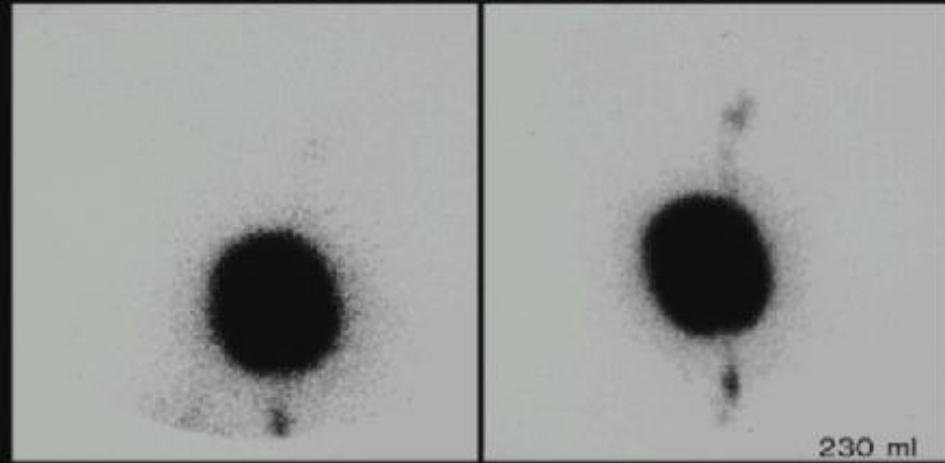

PERTECHNETATE VOIDING PHASE



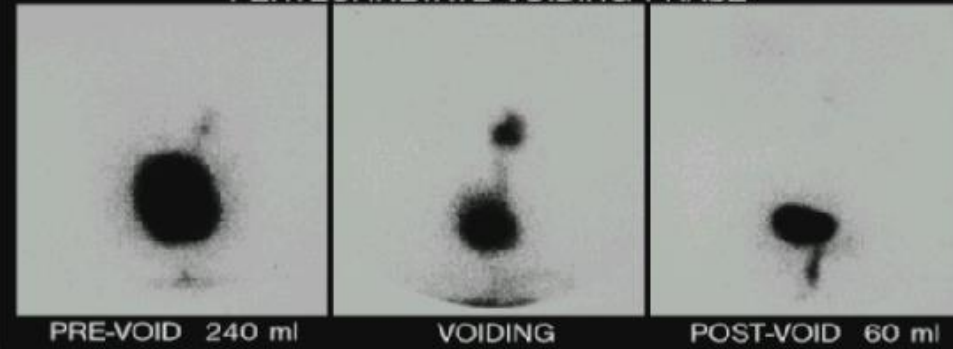

V.U REFLUX (bilateral) & CORTICAL SCARS



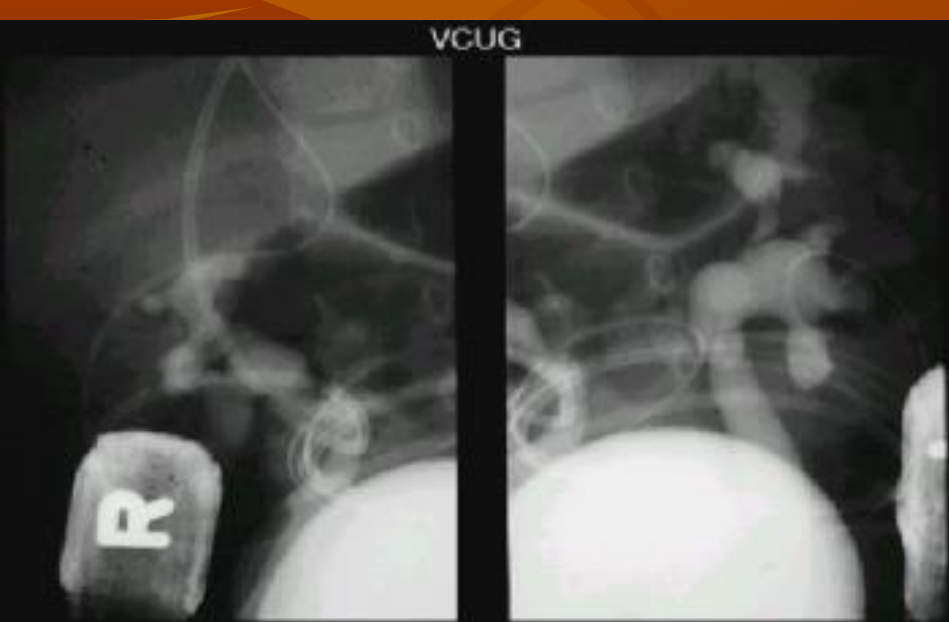

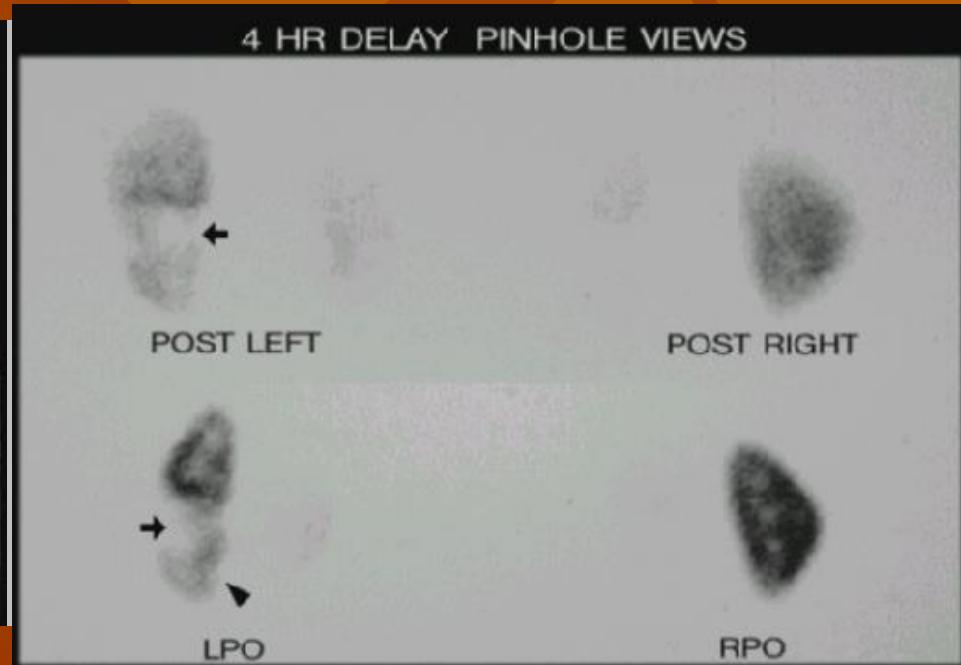

Scrotal scintigraphy



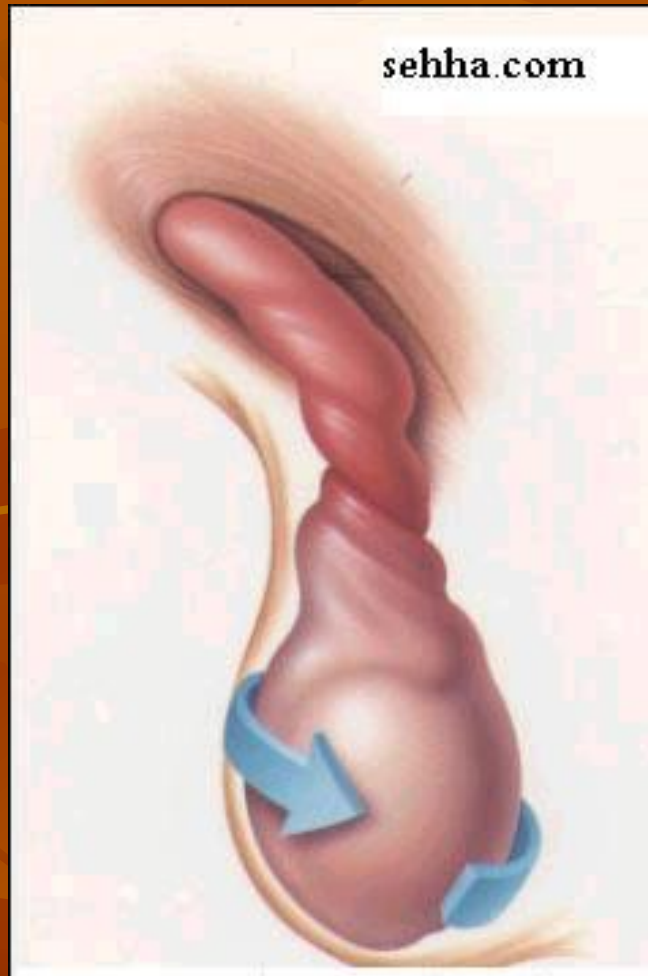

LT.TESTICULAR TORSION

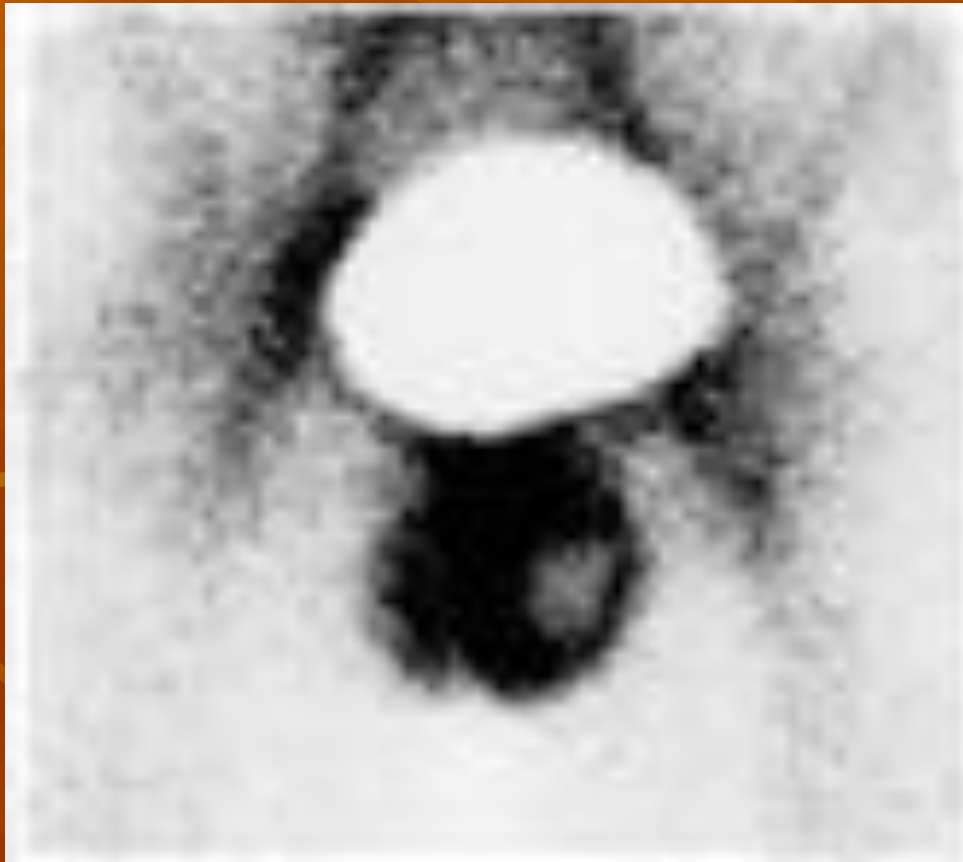

RT.TESTICULAR TORSION

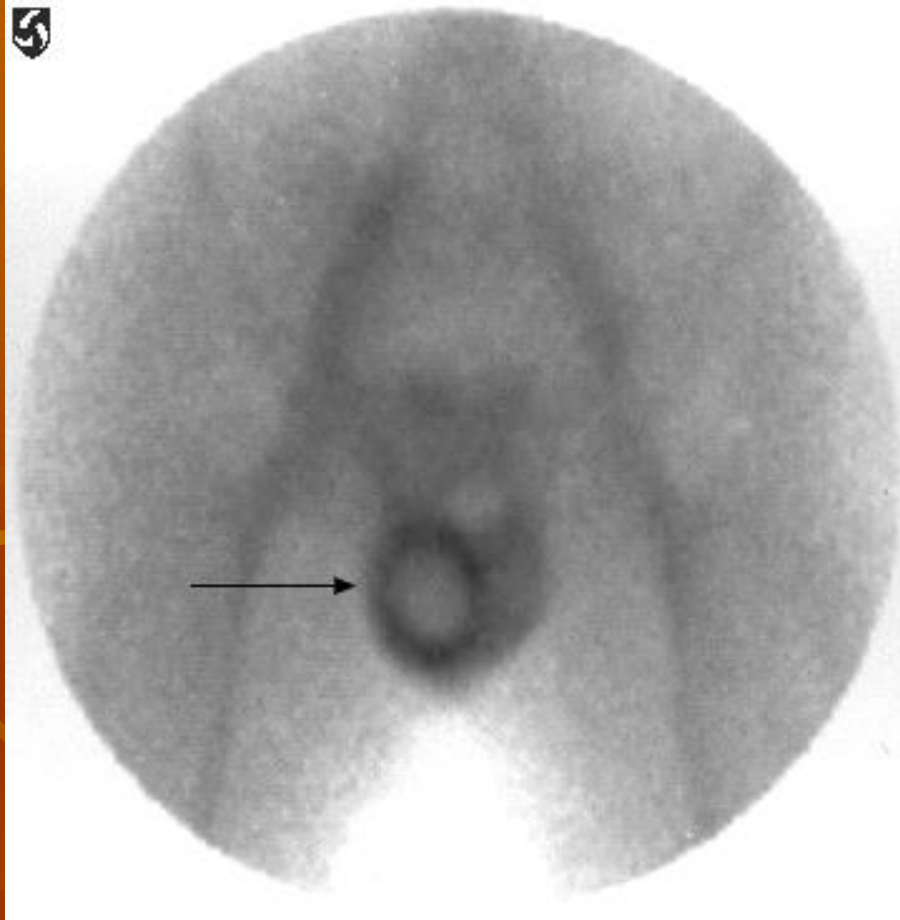

Scrotal scintigraphy

Missed torsion



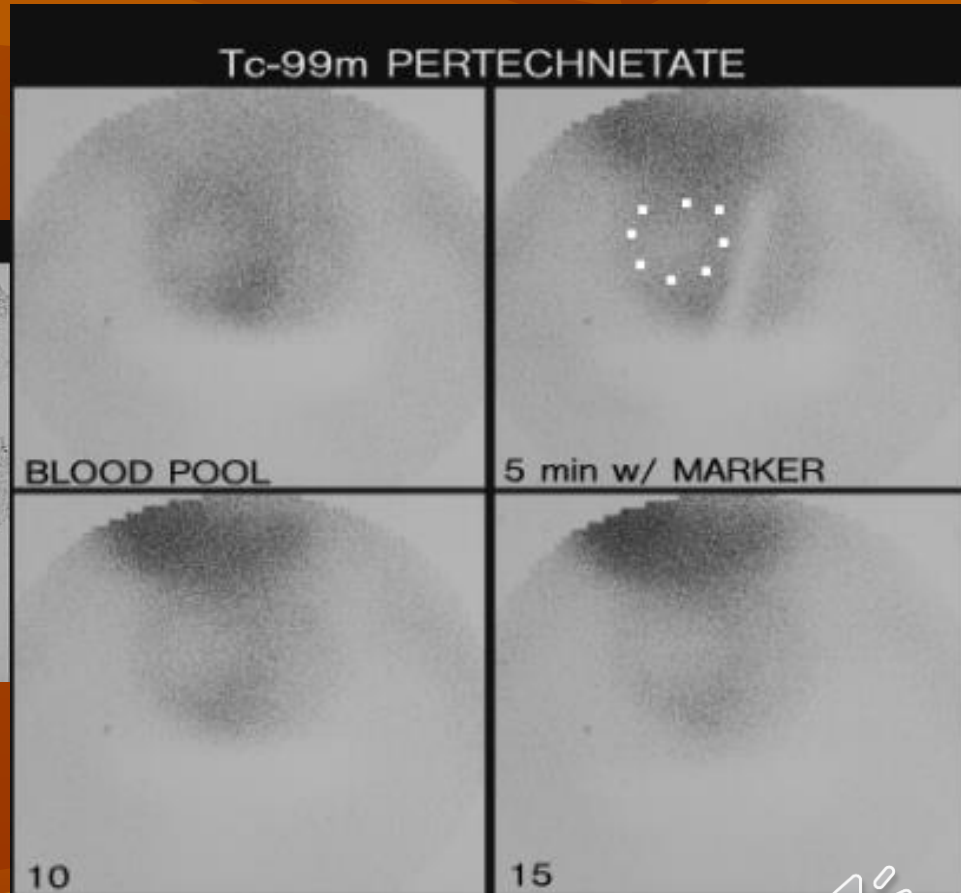

TESTICULAR HEMATOMA



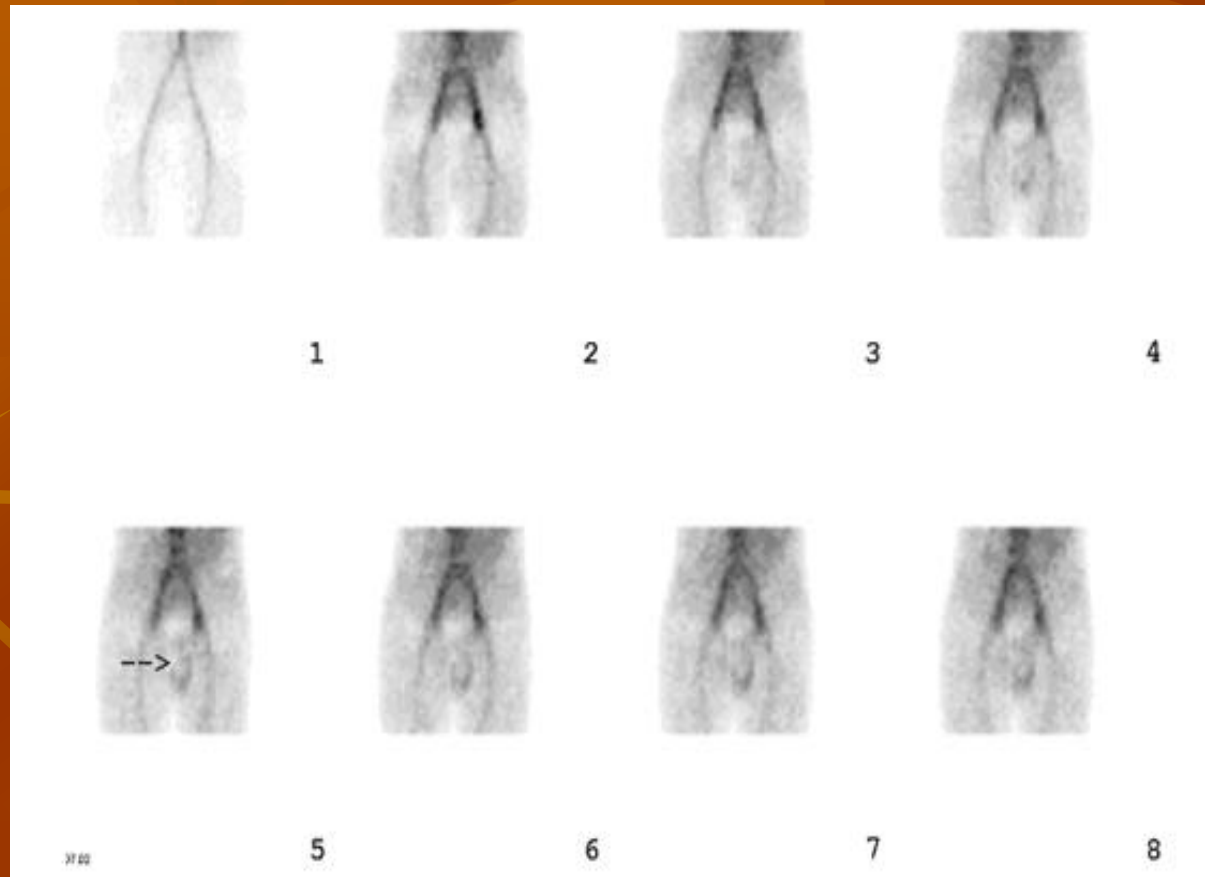

Lt.Epididymitis



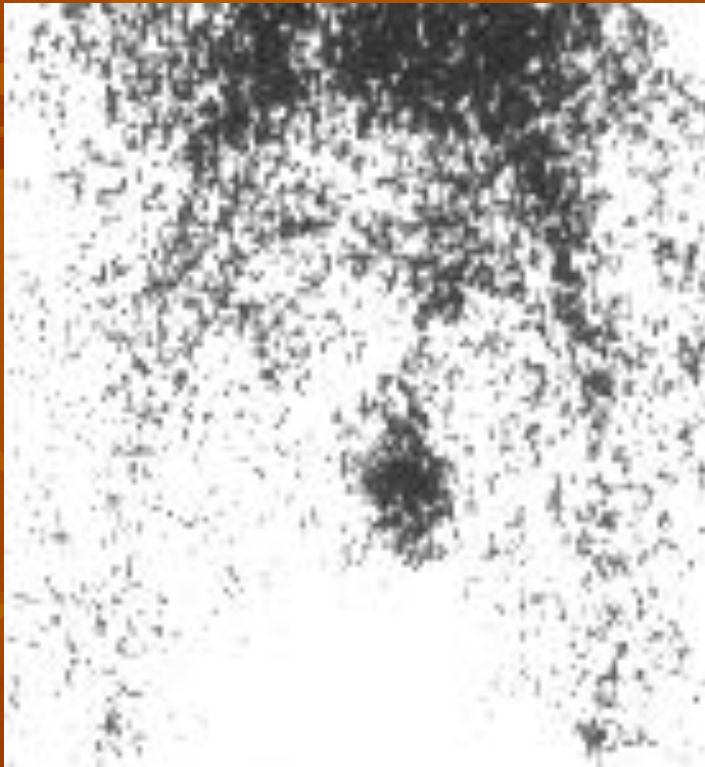

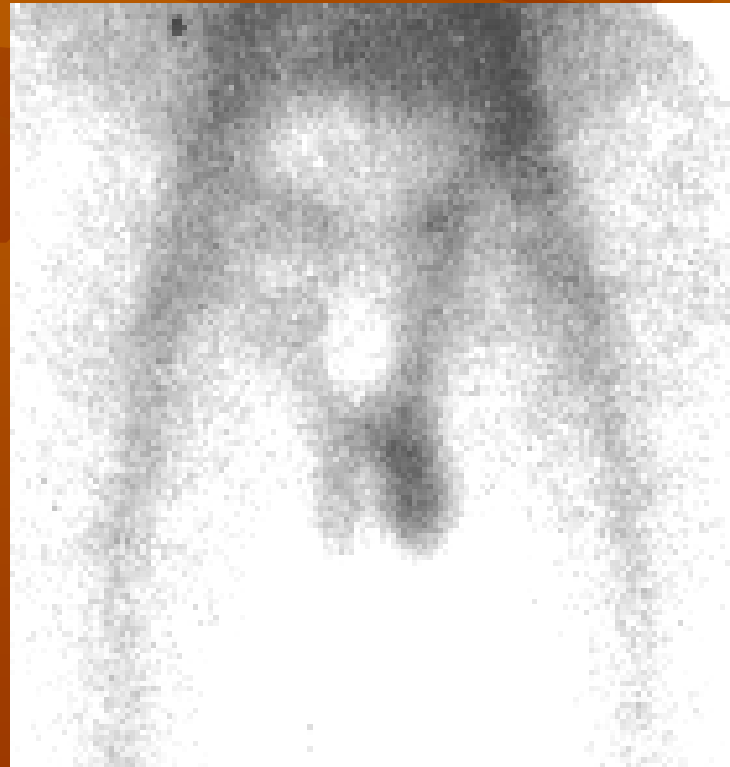

Scrotal scintigraphy

Epididymitis

