WRIST ultrasonography

Eftekharsadat Bina

Professor of Physical Medicine & Rehabilitation

WRIST AND HAND ANATOMY



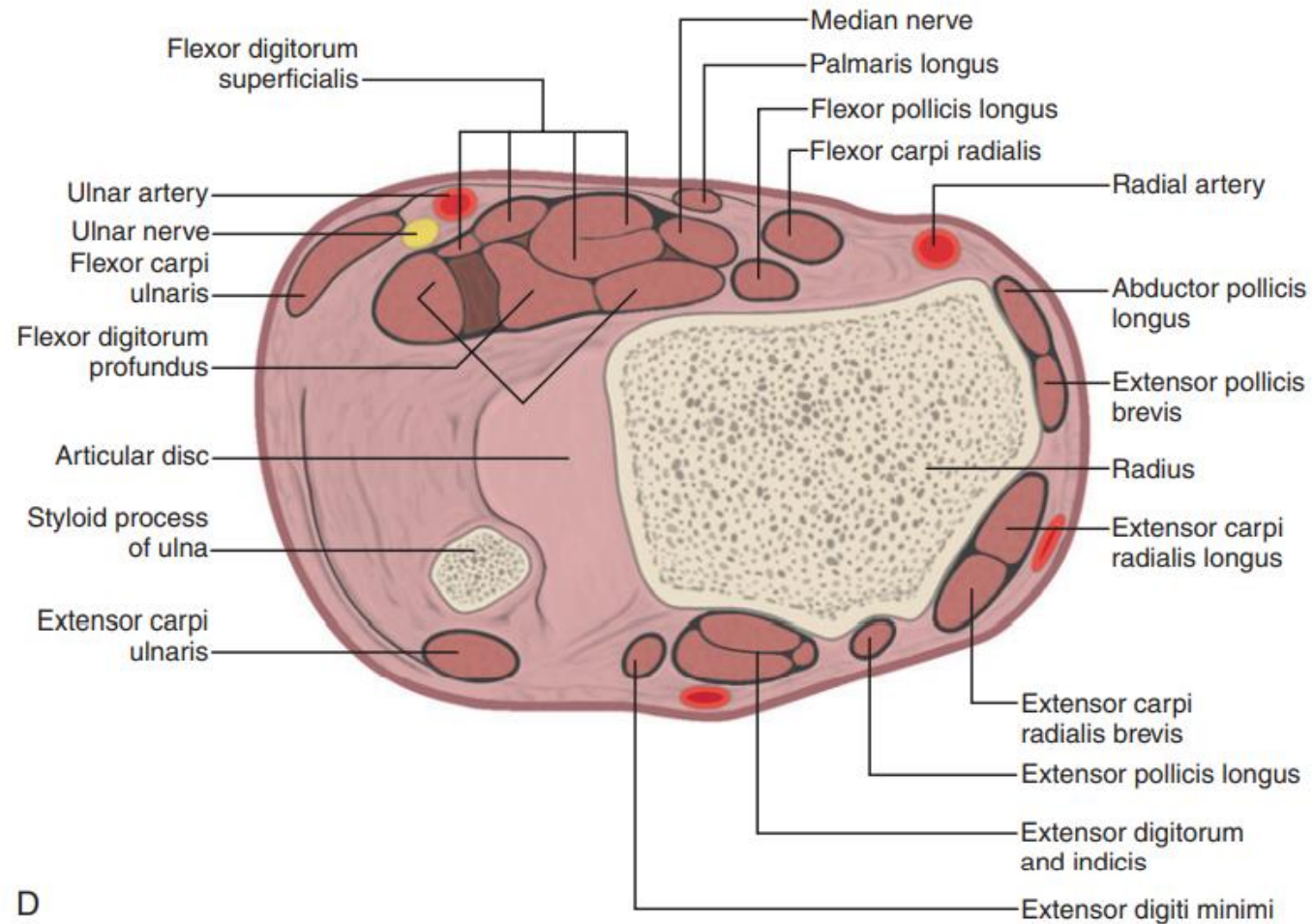

Transverse section in the level of Hamate bone





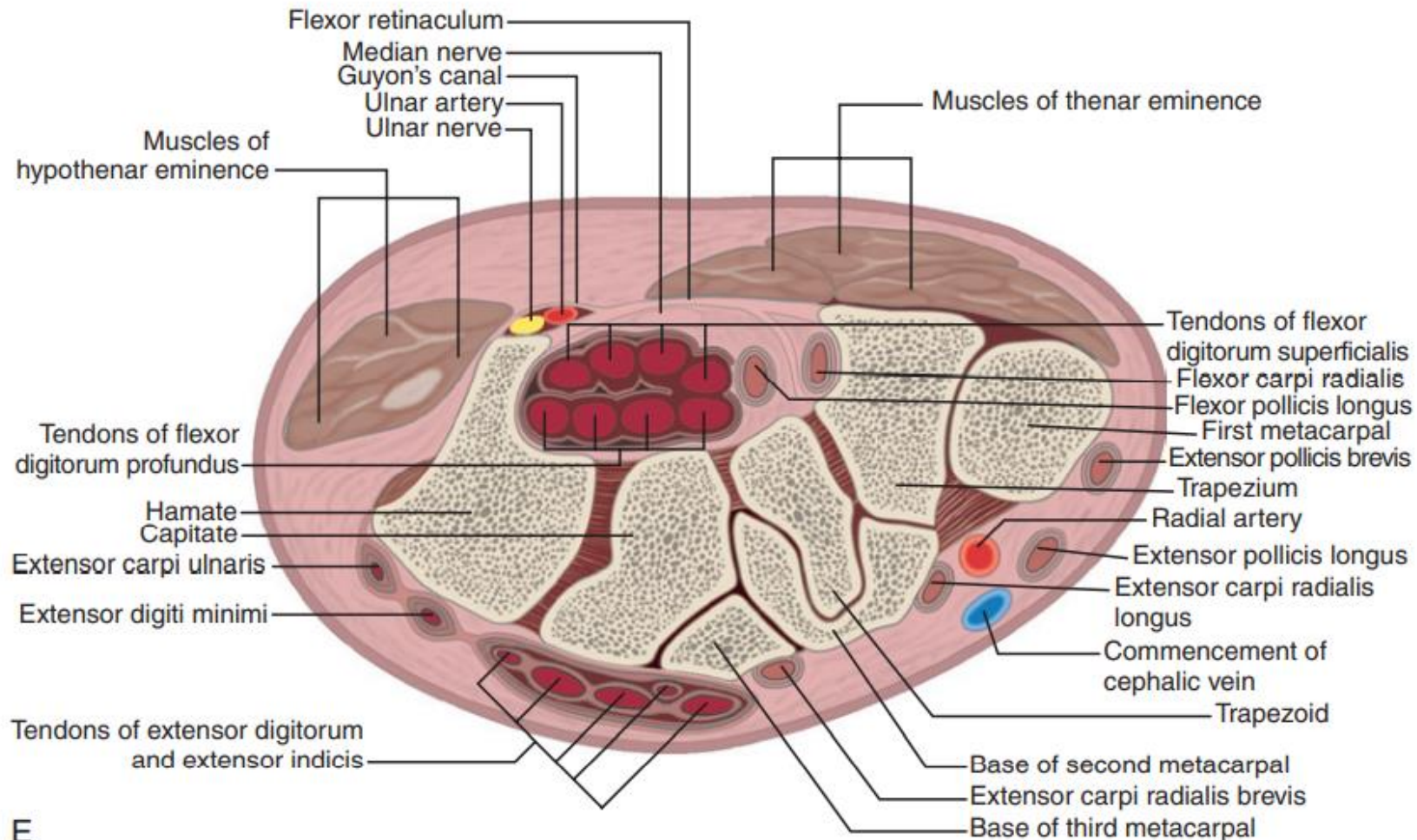

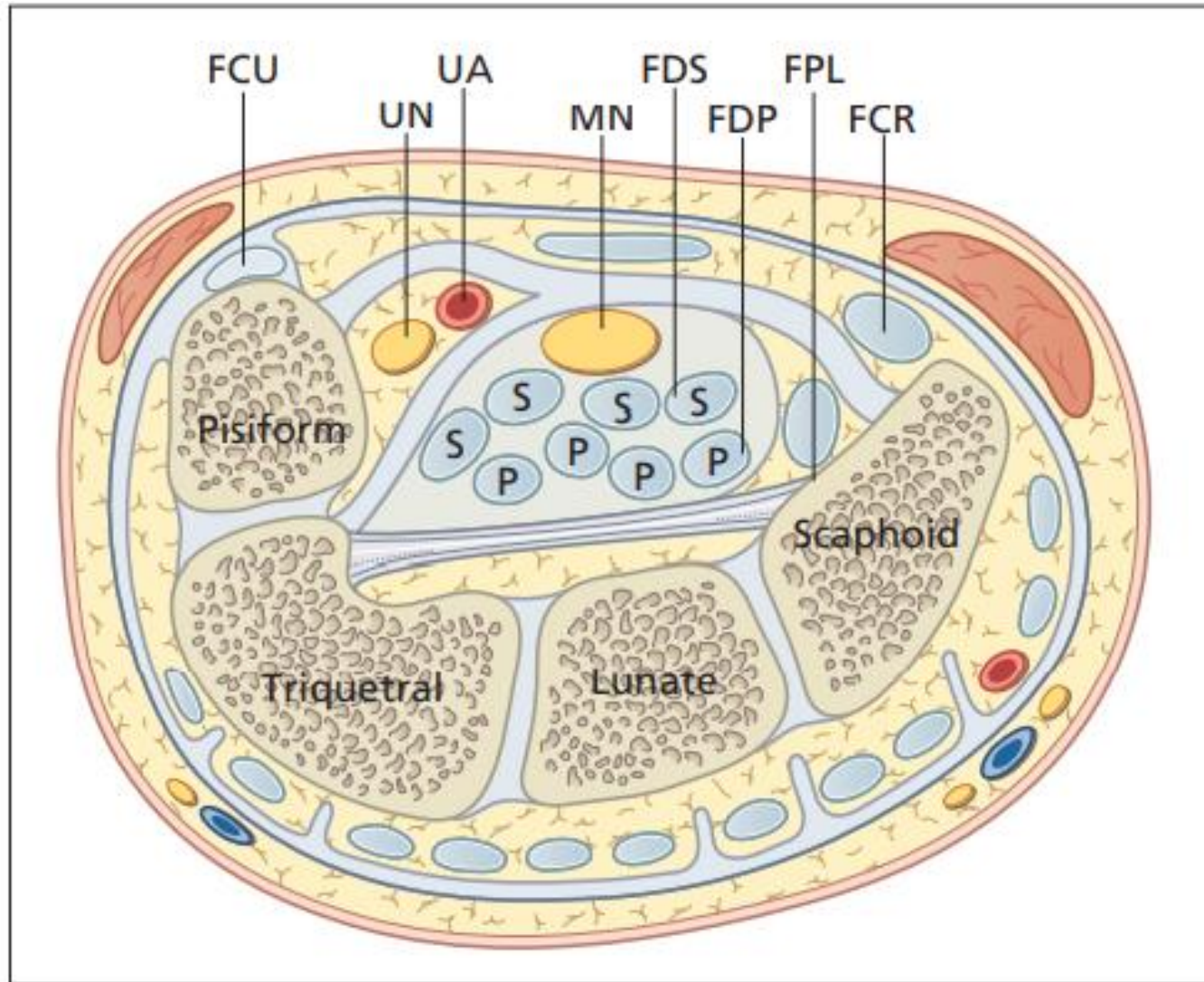

General comments

- with the **patient sitting** and the hand resting on the examination table
- This position allows **easy comparison** between each side if needed
- **A high-frequency transducer** of at least 10 MHz is typically used because most of the structures are superficial, and a transducer with a small footprint is often helpful to maintain contact with the soft tissues under examination
- the wrist and hand may be **focused** over the area that is clinically symptomatic or relevant to the patient's history. Regardless, **a complete examination** of all areas should always be considered for one to become familiar with normal anatomy and normal variants and to develop an efficient and comprehensive sonographic technique.



TABLE 5.1 Wrist and Hand Ultrasound Examination Checklist

Location	Structures of Interest/ Pathologic Features
Volar (1)	Median nerve Flexor tendons Volar joint recesses
Volar (2)	Scaphoid Flexor carpi radialis Radial artery Volar ganglion cyst
Volar (3)	Ulnar nerve and artery
Dorsal (1)	Extensor tendons Dorsal joint recesses
Dorsal (2)	Scapholunate ligament Dorsal ganglion cyst
Dorsal (3)	Triangular fibrocartilage complex



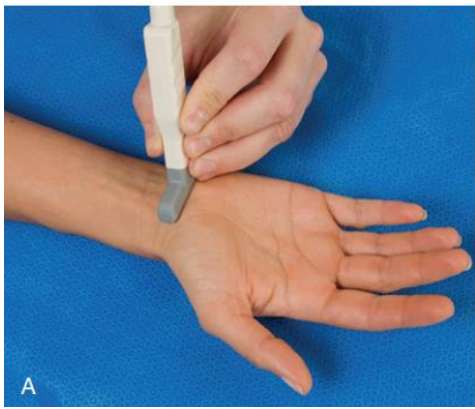

volar evaluation

- flexor carpi radialis (F), palmaris longus (P), flexor digitorum tendons (f). Transverse imaging (C) at proximal carpal tunnel shows flexor retinaculum (arrows) and bone landmarks of scaphoid (S) and pisiform (P).

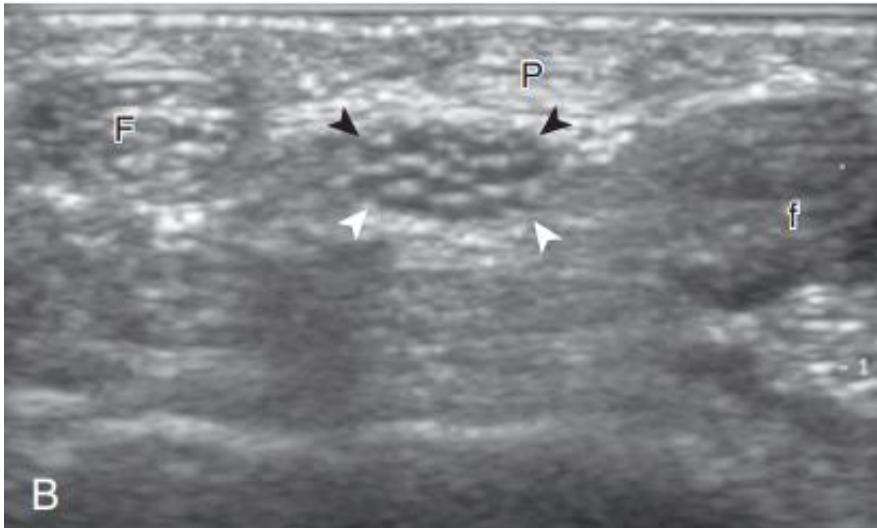

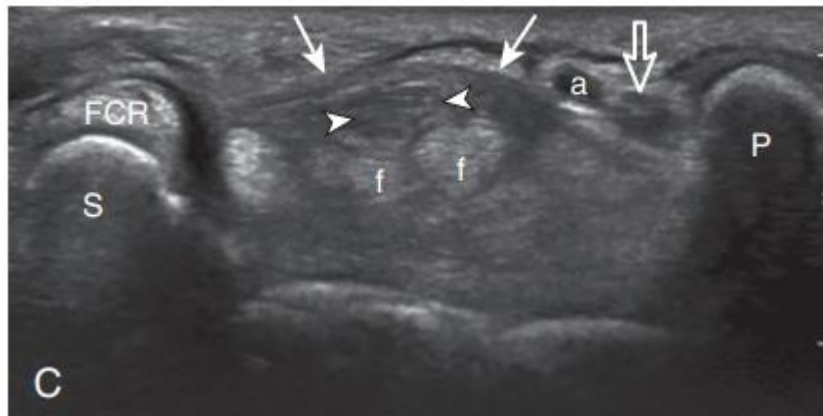

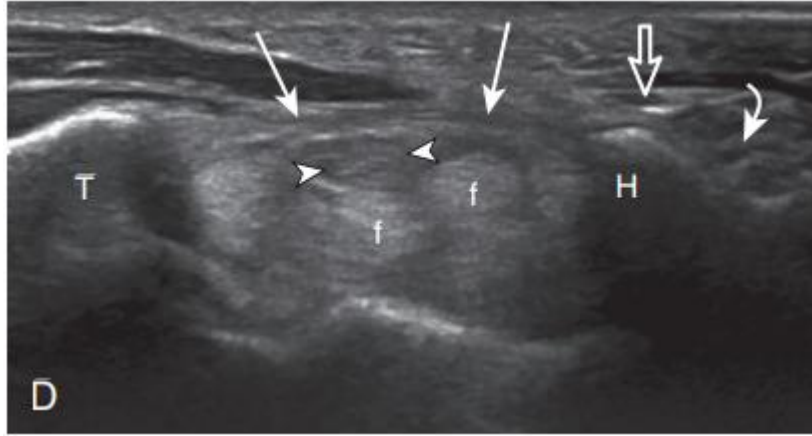

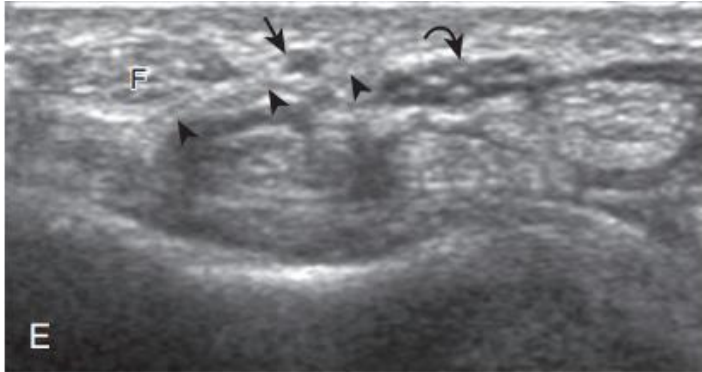

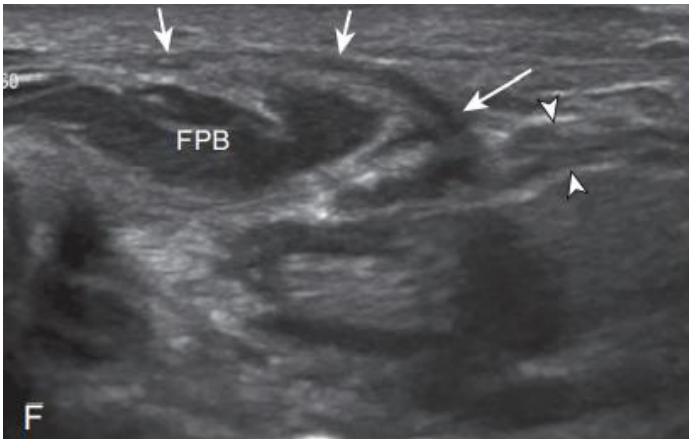

- Transverse imaging at distal carpal tunnel shows flexor retinaculum (arrows) and bone landmarks of trapezium (T) and hamate hook (H). Also note ulnar nerve (open arrow) distal (D) superficial branch (open arrow) and deep branch (curved arrow). **Transverse imaging proximal at wrist crease (E)** shows the **palmar cutaneous branch** (arrow) of the median nerve (curved arrow) superficial to the flexor retinaculum (arrowheads). Sagittal-oblique imaging a distal carpal tunnel (F) shows **thenar motor branch** (arrows) of median nerve (arrowheads) coursing proximal into thenar musculature.

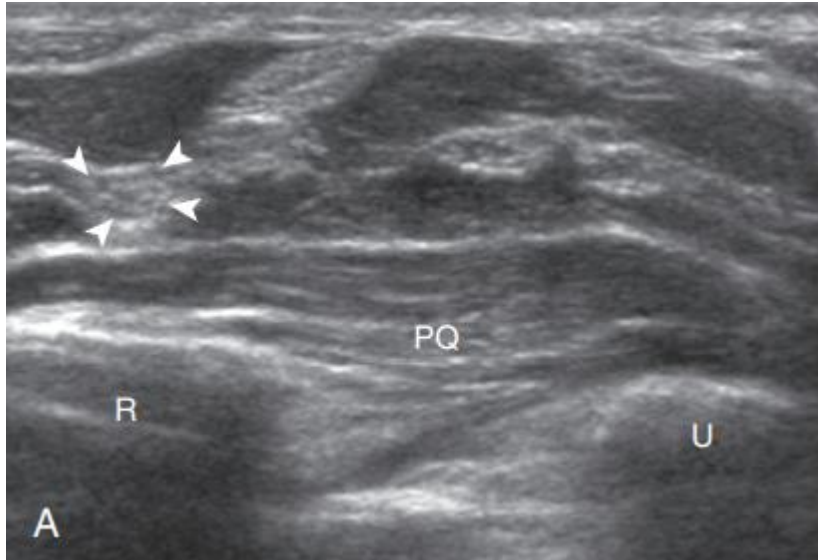

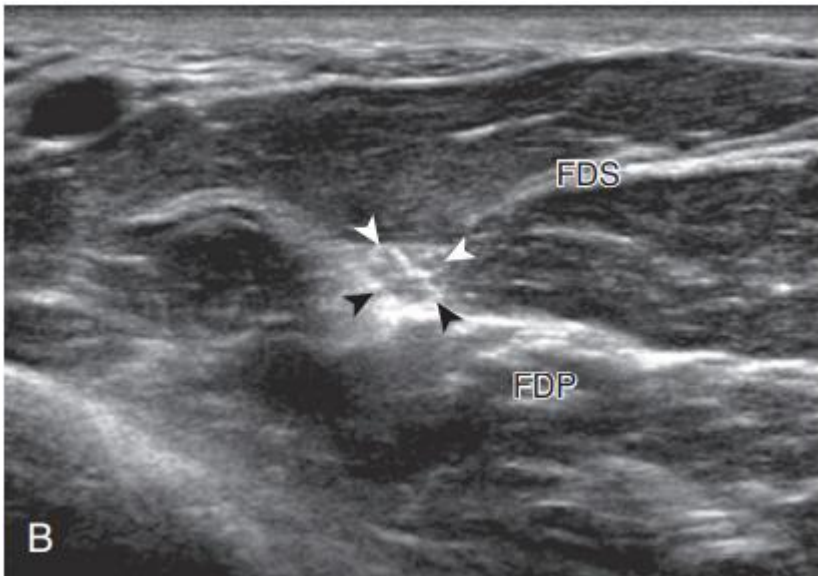

- Sequential transverse ultrasound images (A and B) moving proximal to the volar wrist crease show that the median nerve (arrowheads) moves deep **between the flexor digitorum profundus (FDP) and flexor digitorum superficialis**









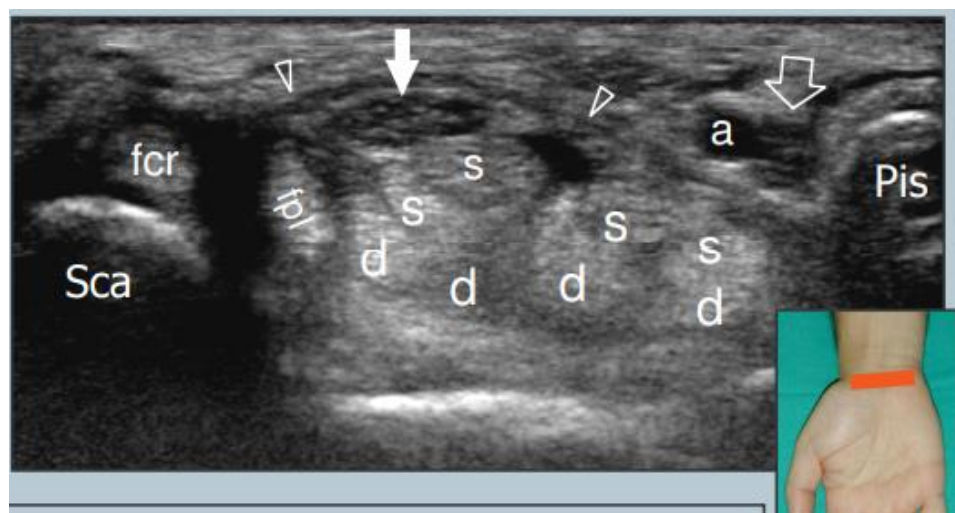

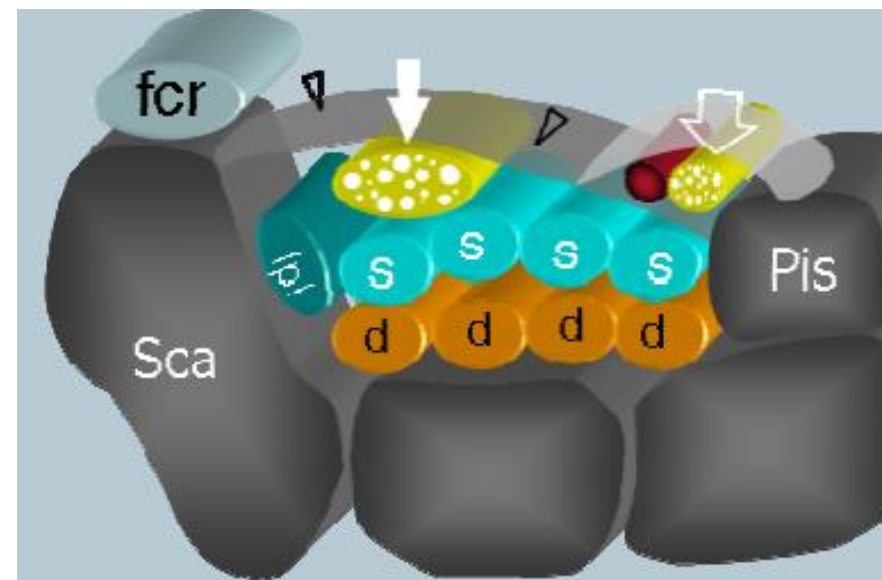

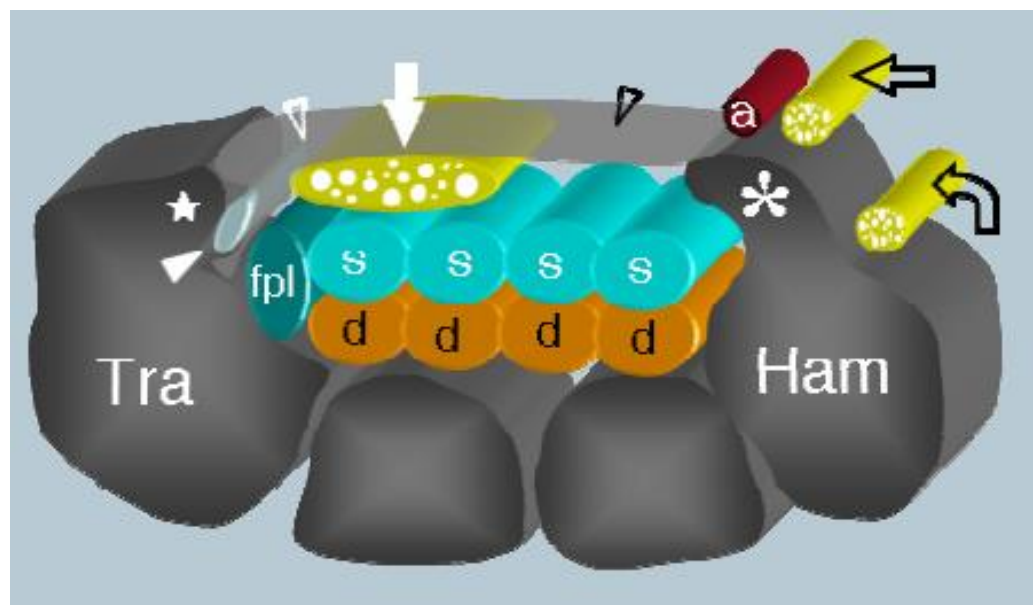

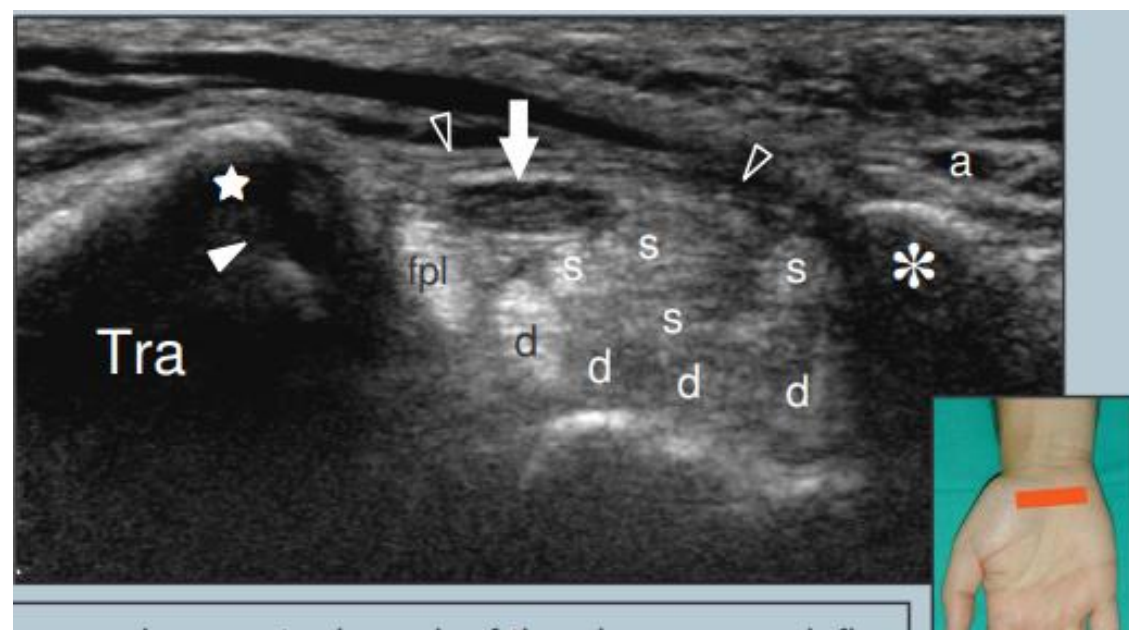

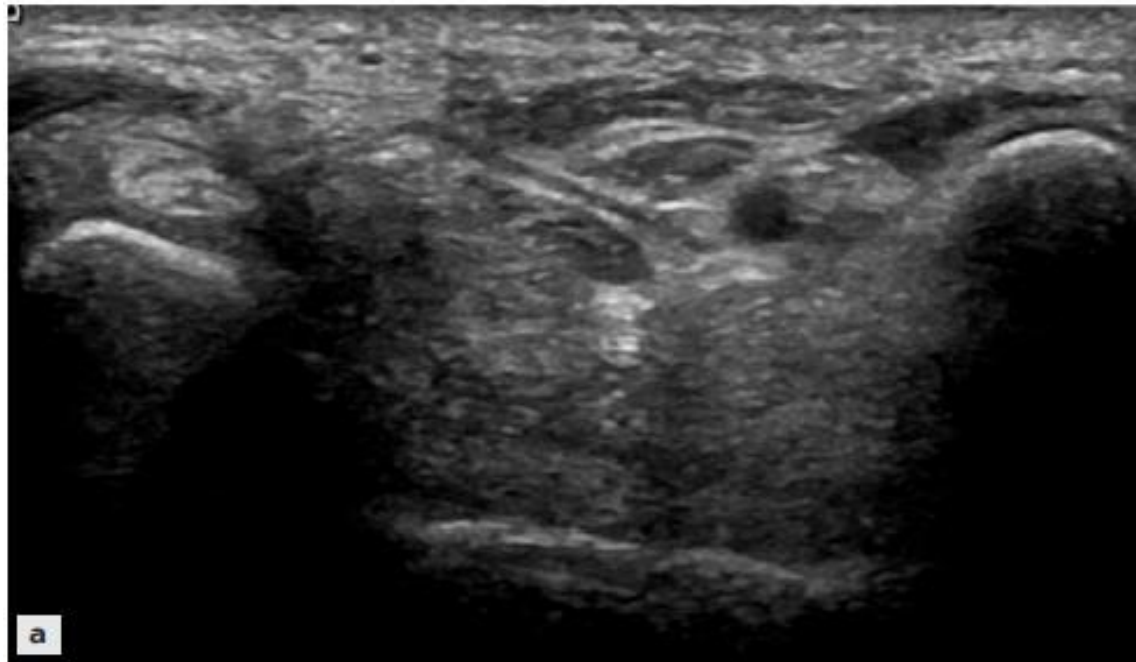

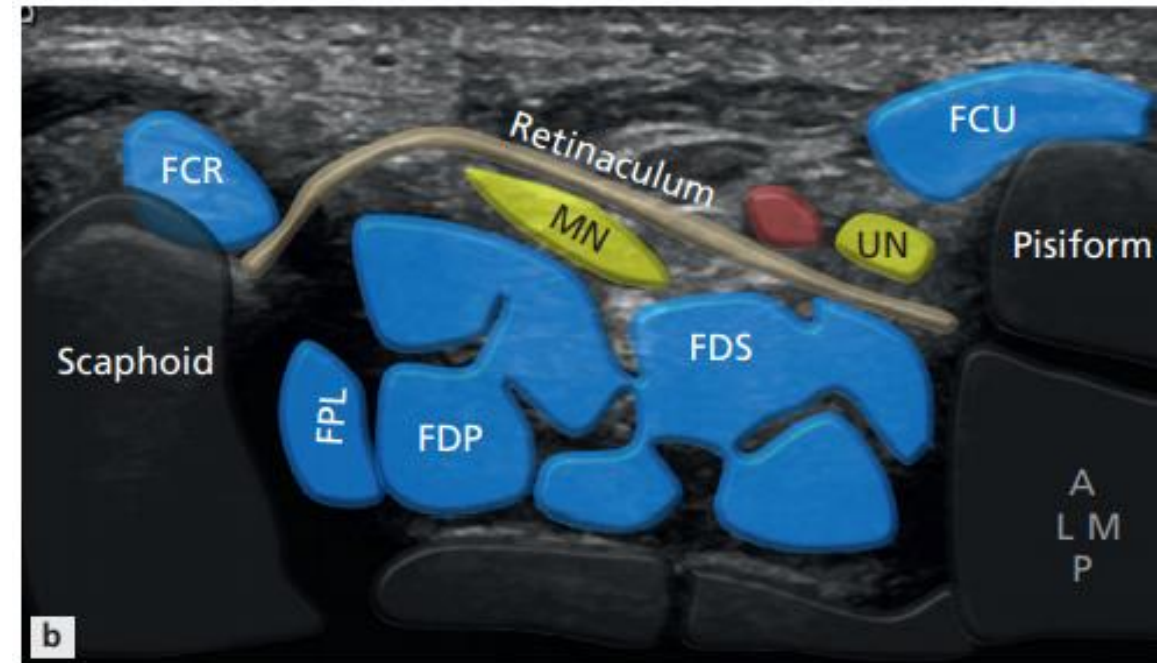

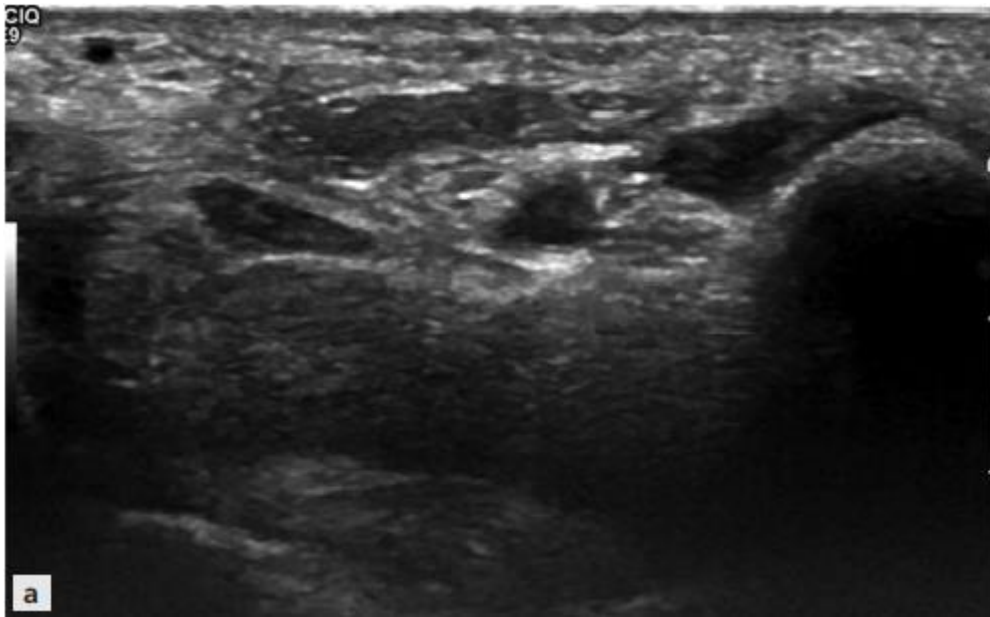

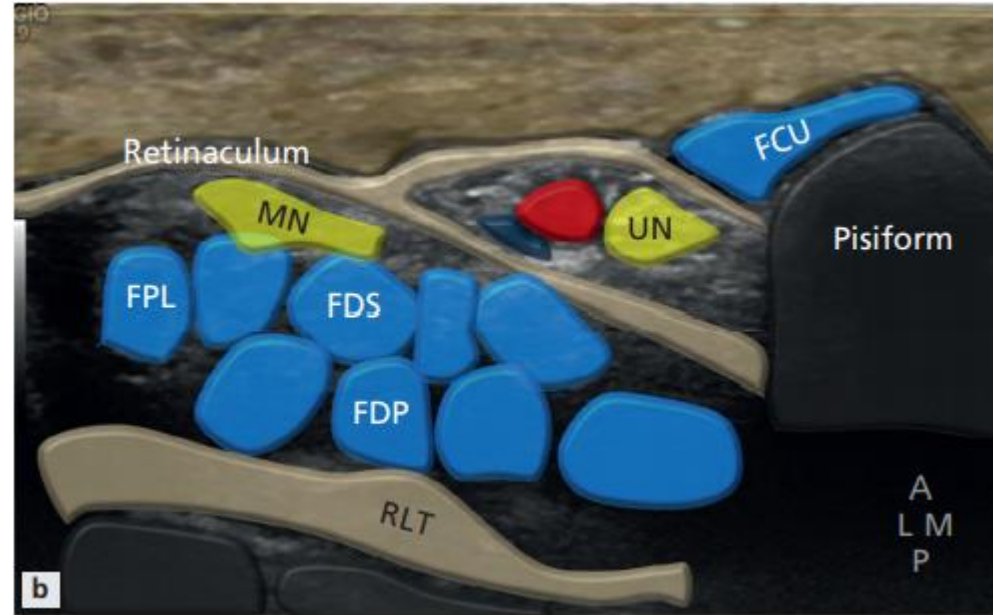

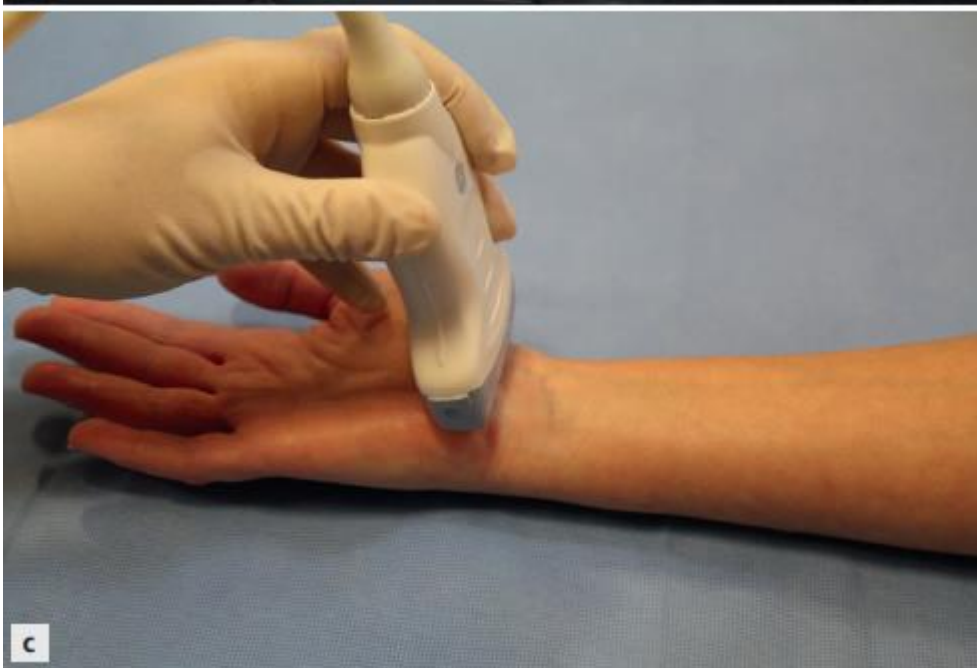

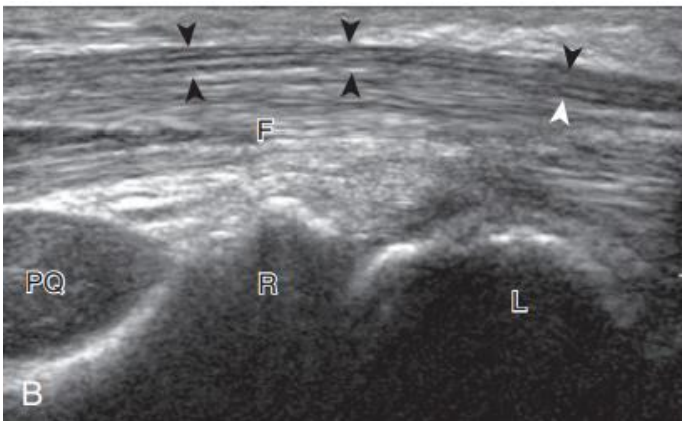

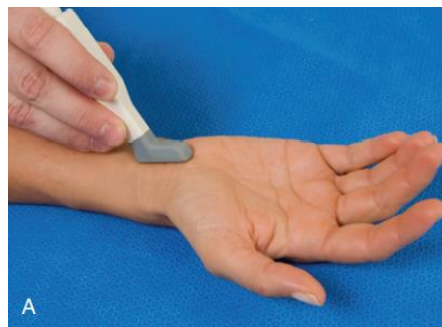

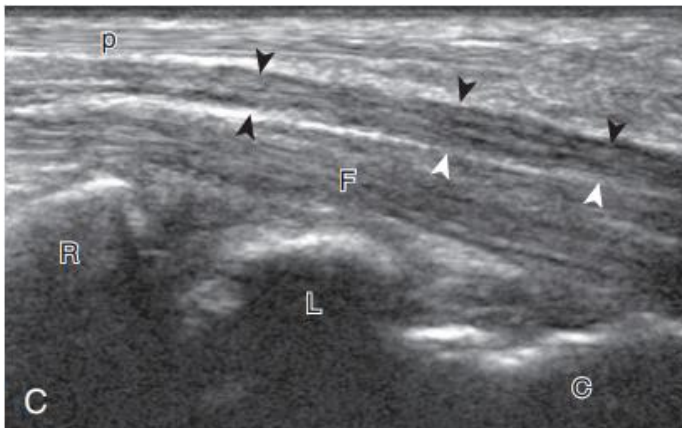

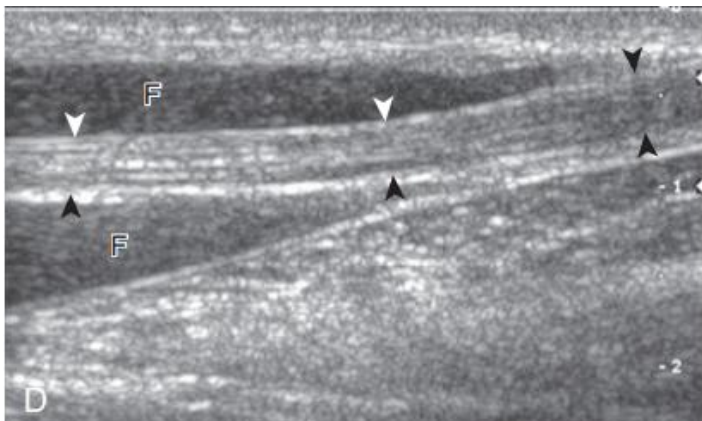

- A, Sagittal imaging over the volar wrist crease shows (B to D) the median nerve (arrowheads), flexor digitorum (F), palmaris longus (p), pronator quadratus (PQ), radius (R), lunate (L), and capitate (C). Note the median nerve proximal to the wrist crease in D, which appears **relatively hyperechoic proximally and hypoechoic distally** (left side of image is proximal).

Volar Radial Wrist Evaluation (Longitudinal)



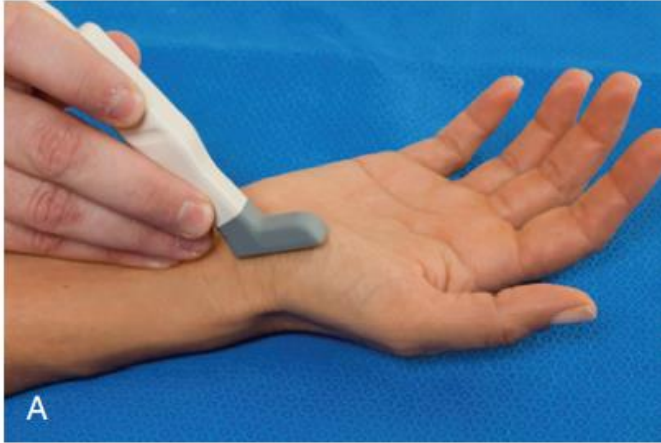

, Sagittal-oblique imaging over the thumb base show the flexor carpi radialis tendon (F) and scaphoid (S)R, Radius.



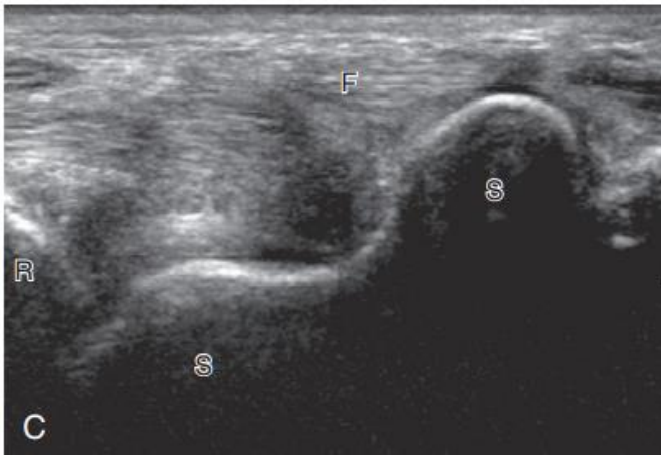

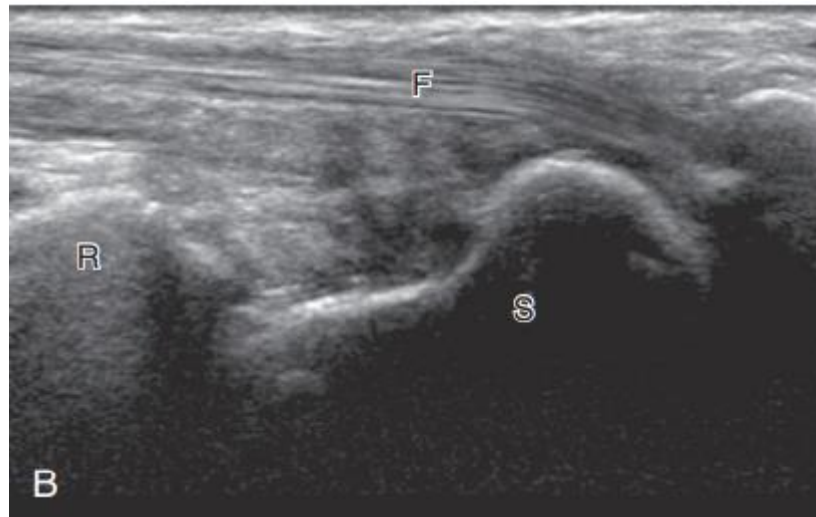

Volar Radial Wrist Evaluation (Transverse)



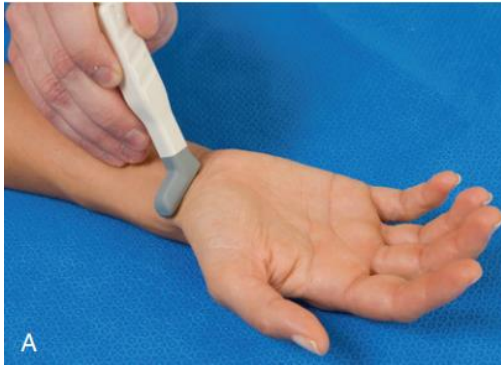

- Transverse imaging shows (B) the flexor carpi radialis tendon (F), radial artery (A), and veins (v).

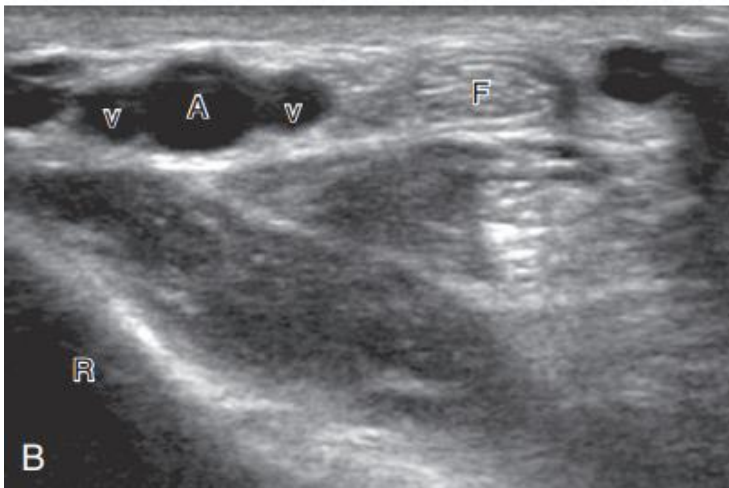

- With the **flexor carpi radialis tendon** and **radial artery** in view, the transducer is moved both proximally and distally from the radiocarpal joint to evaluate for **ganglion cysts**
- Placement of the transducer in the transverse plane **between the scaphoid and lunate** will show the normal hyperechoic and fibrillar volar component of the **scapholunate ligament**

Scapholunate ligament

- The scapholunate ligament is “U” shaped in the sagittal plane, with the open end of the U distal, and it consists of a volar portion, a thin proximal or central portion, and a thick and mechanically important dorsal portion

Guyon Canal Evaluation (Transverse)

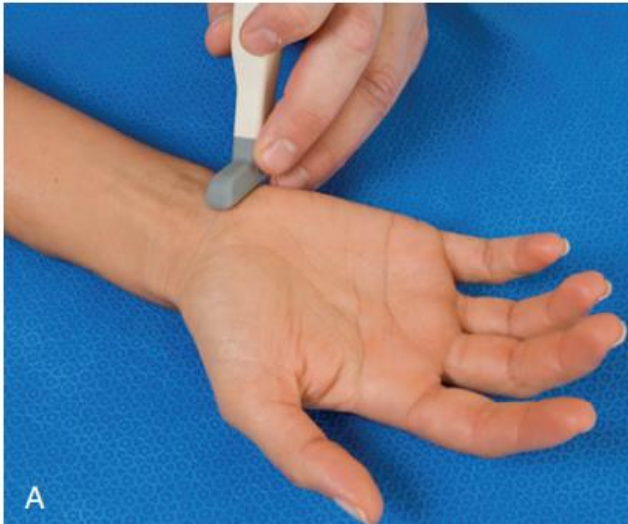

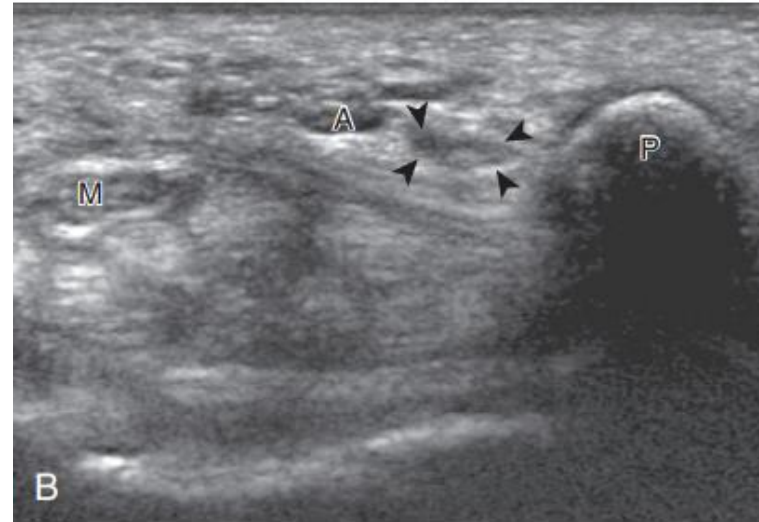

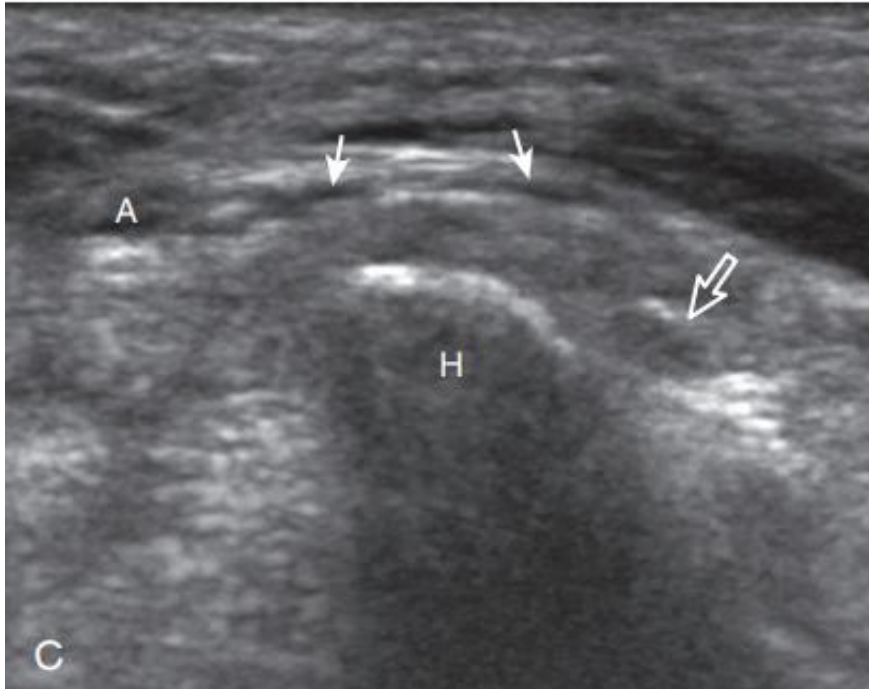

- As the transducer is moved distally, the hyperechoic and shadowing surface of the hook of the hamate is seen deep to the ulnar nerve and artery. The ulnar nerve branches, with a **deep motor branch coursing along the ulnar side of the hamate hook** and one to two predominantly sensory branches superficial to the hamate hook

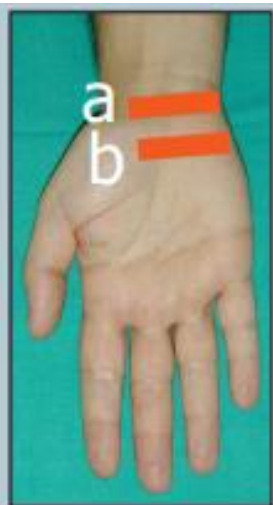

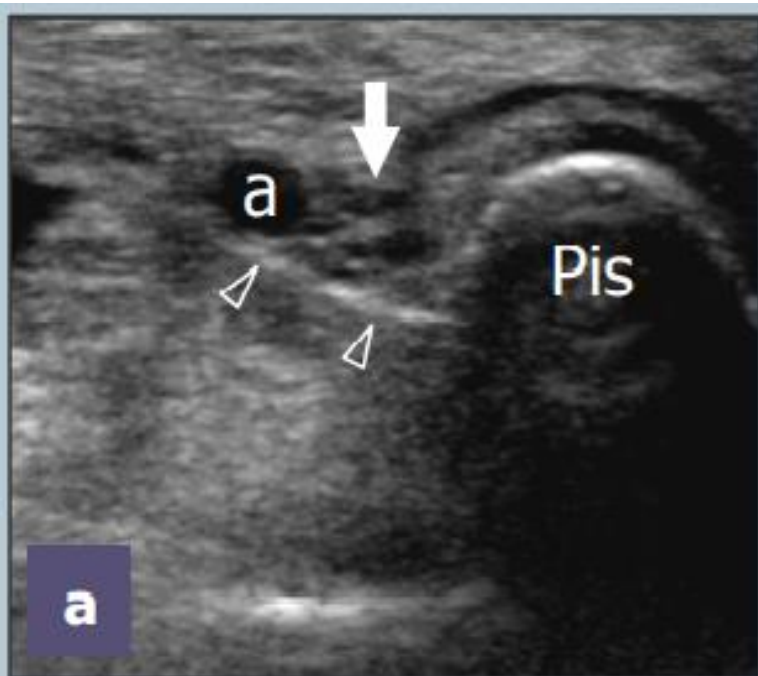

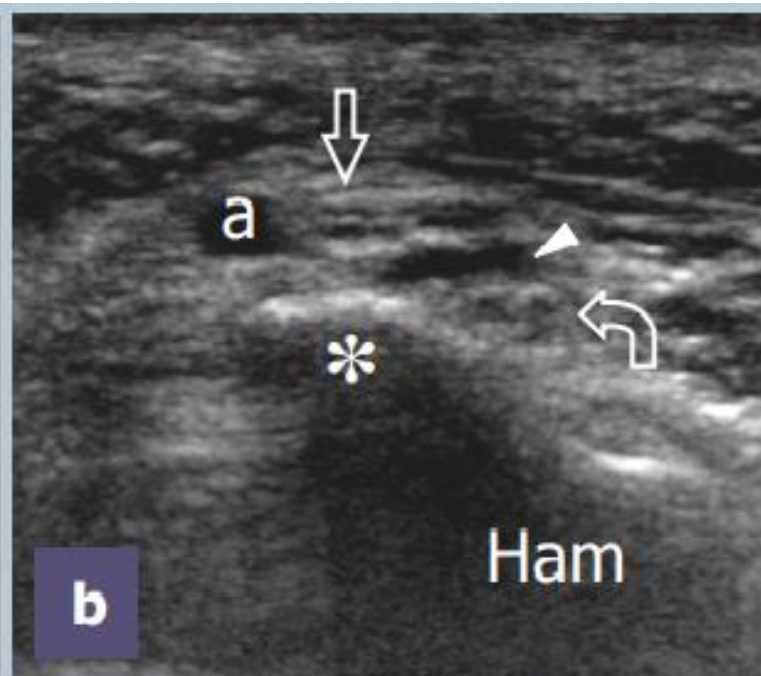

Axial? anatomy of the
thenar eminence.

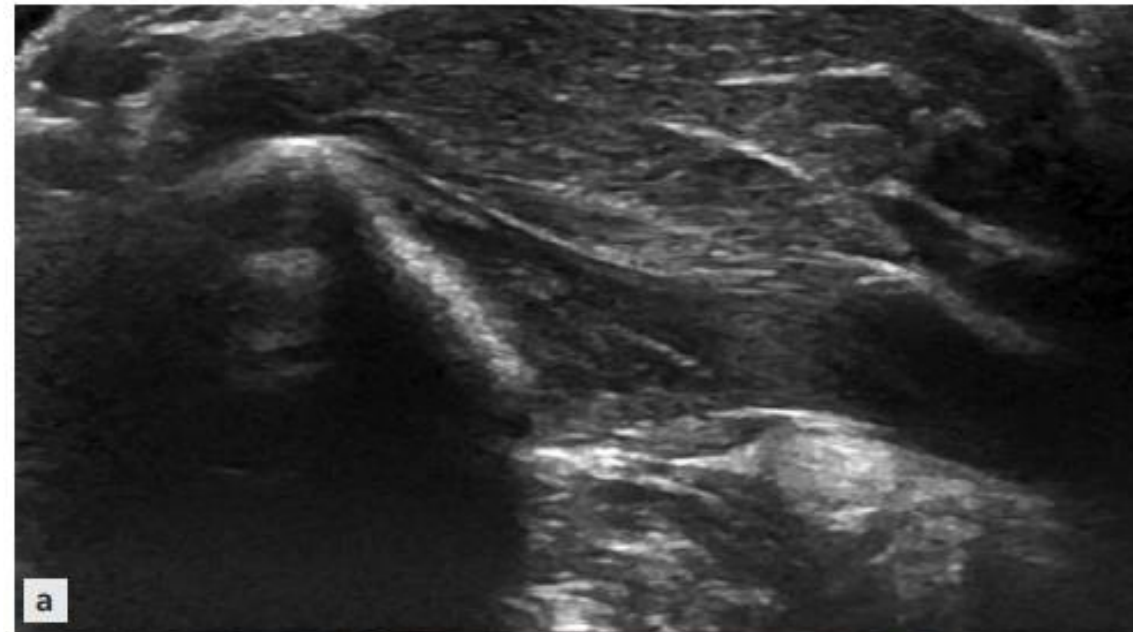

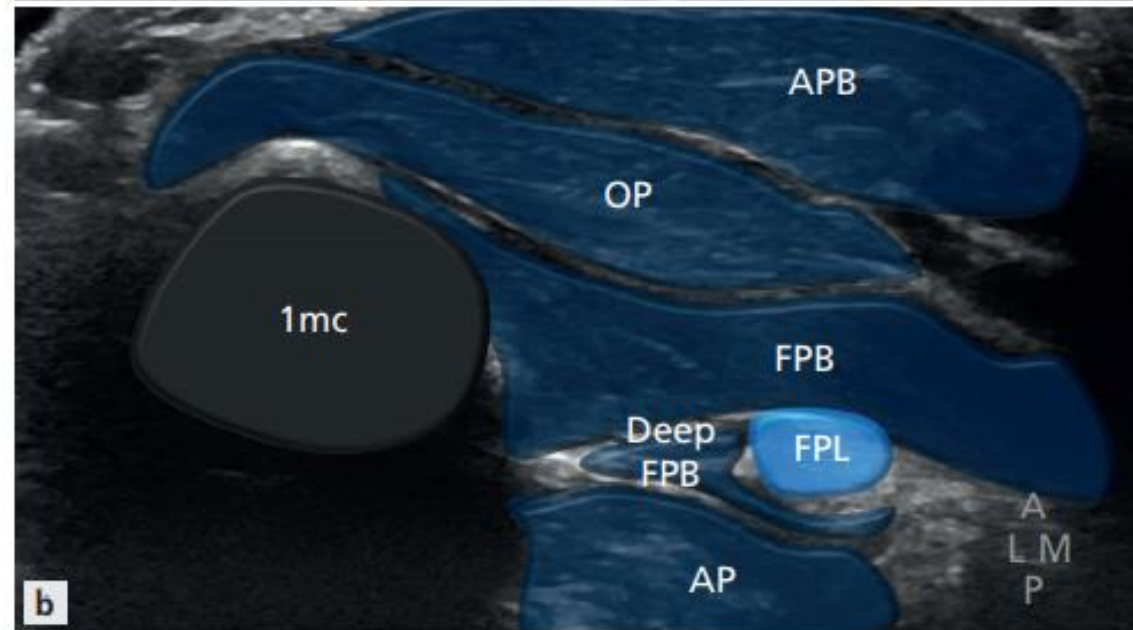

Axial? anatomy of the
hypothenar eminence.

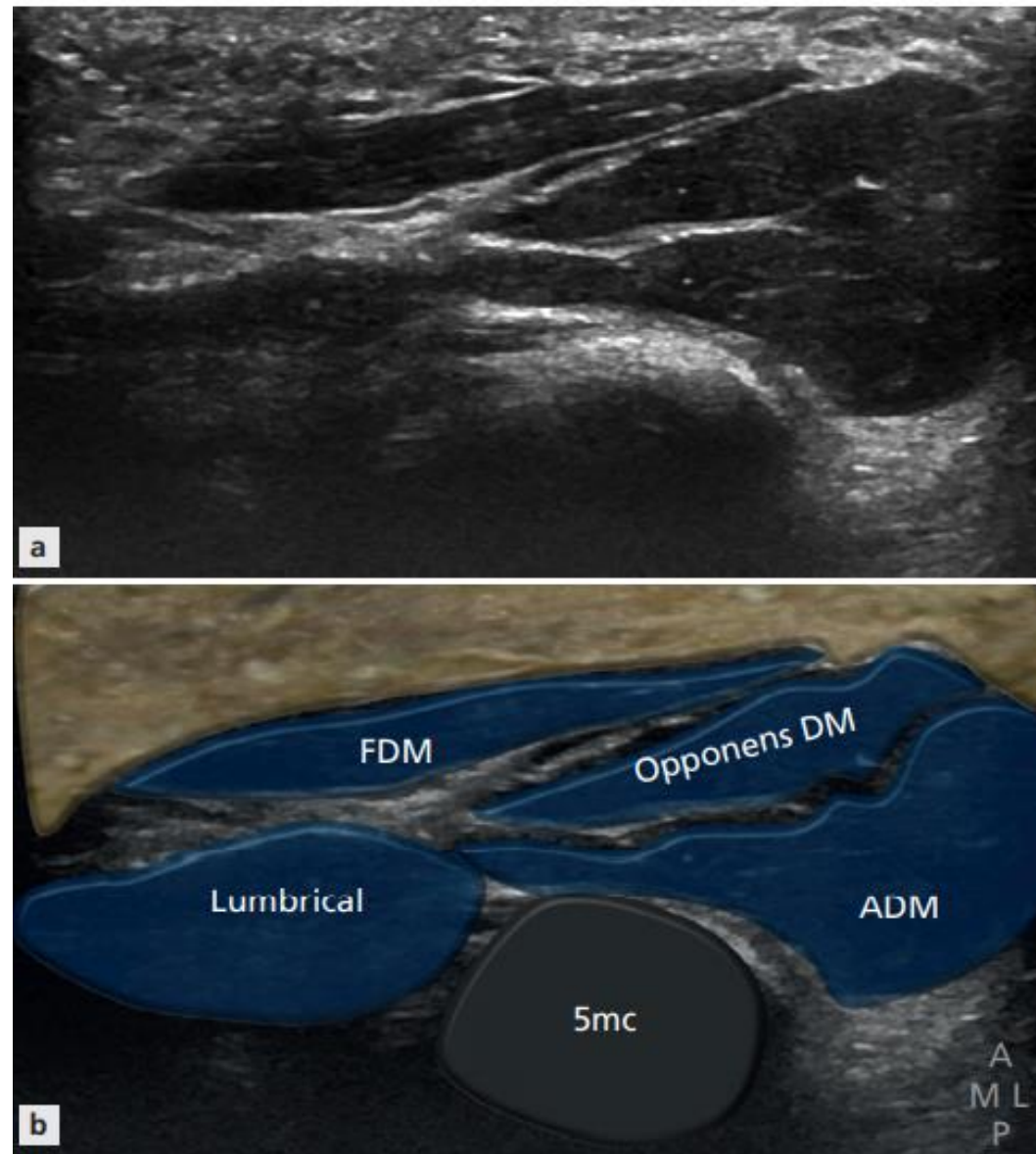

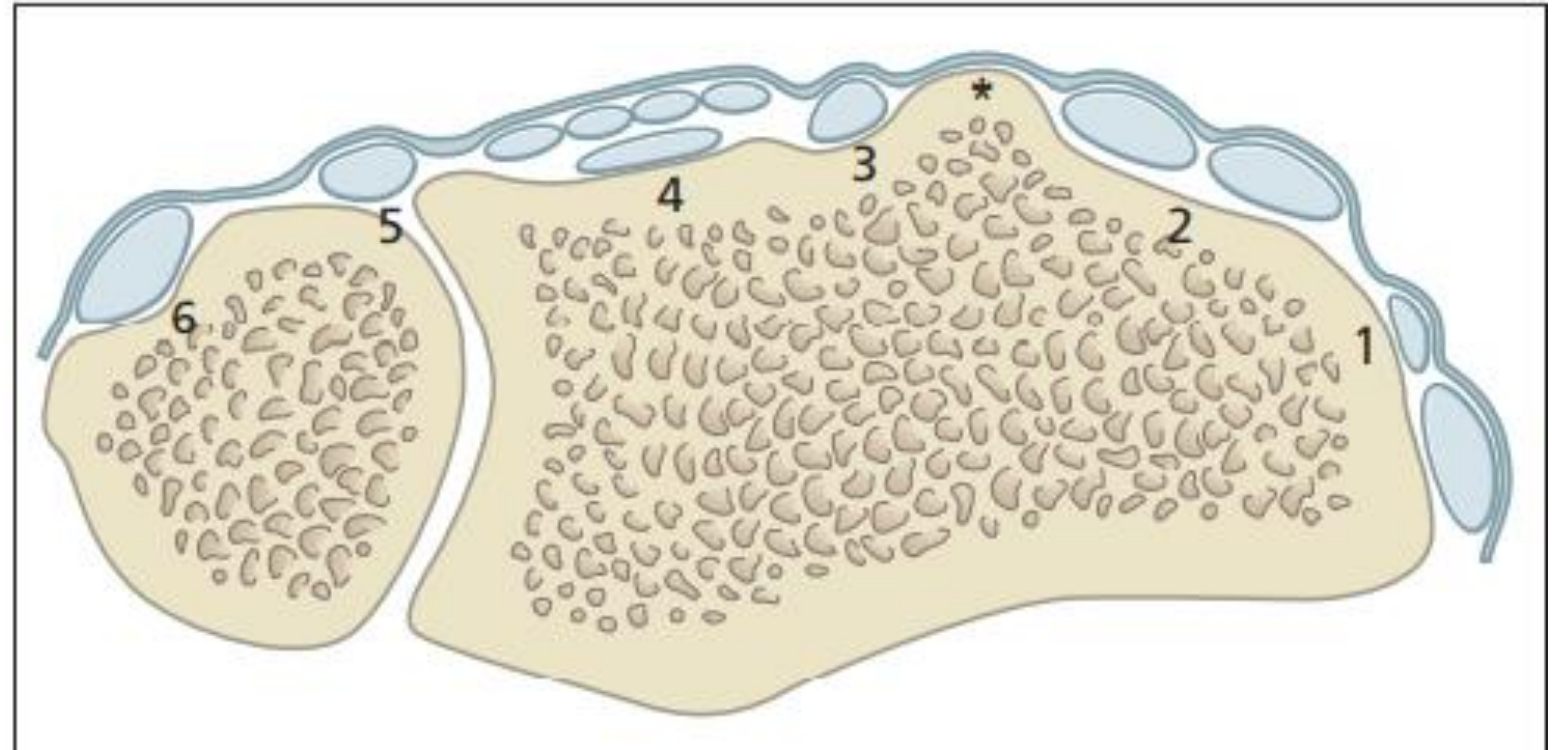

Dorsal Wrist Evaluation (Extensor Compartments 1 to 3) AXIAL

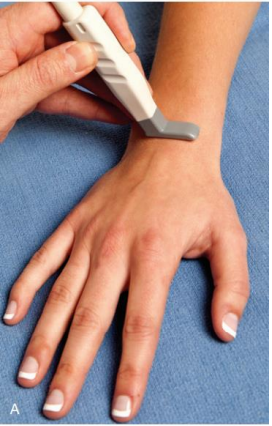

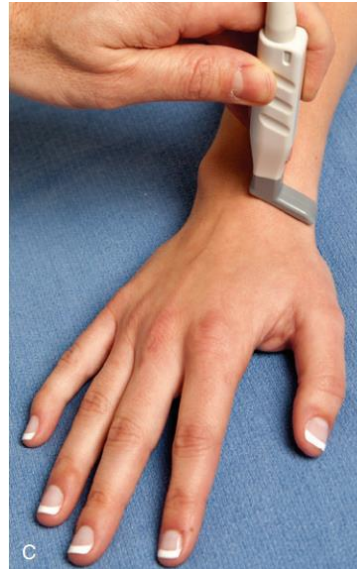

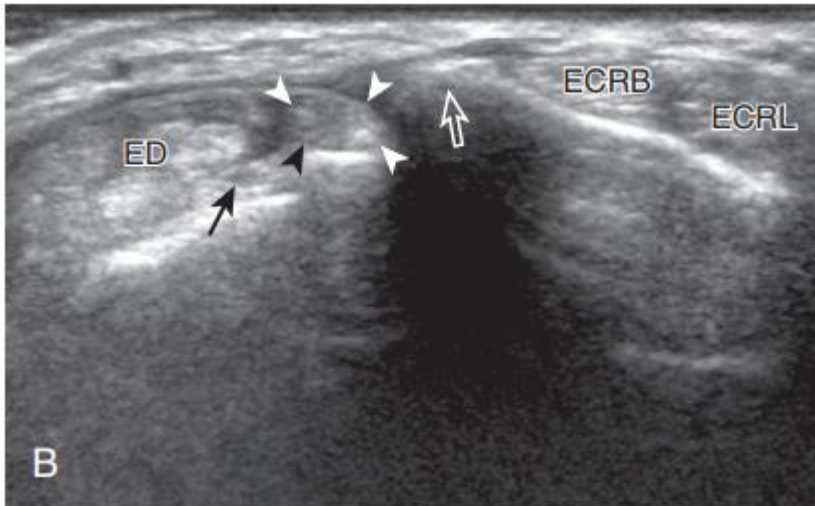

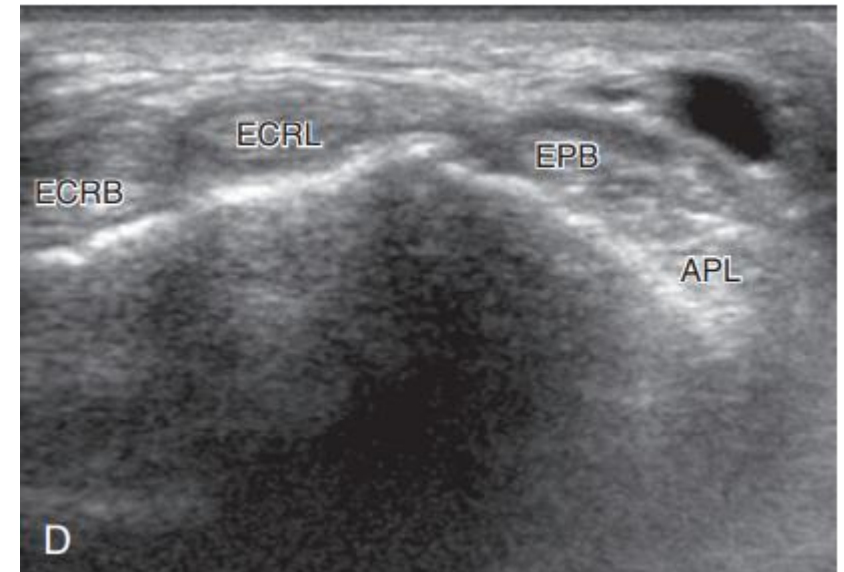

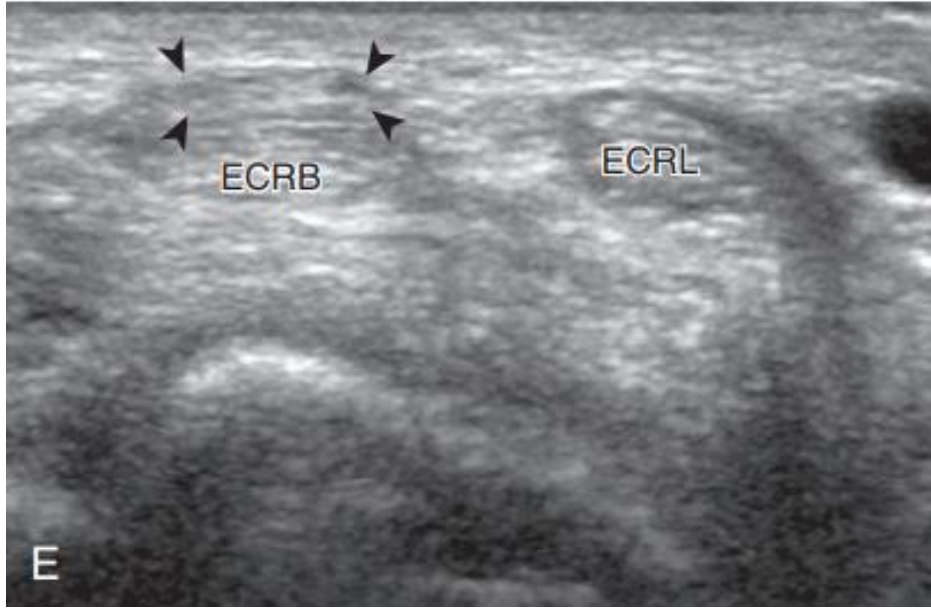

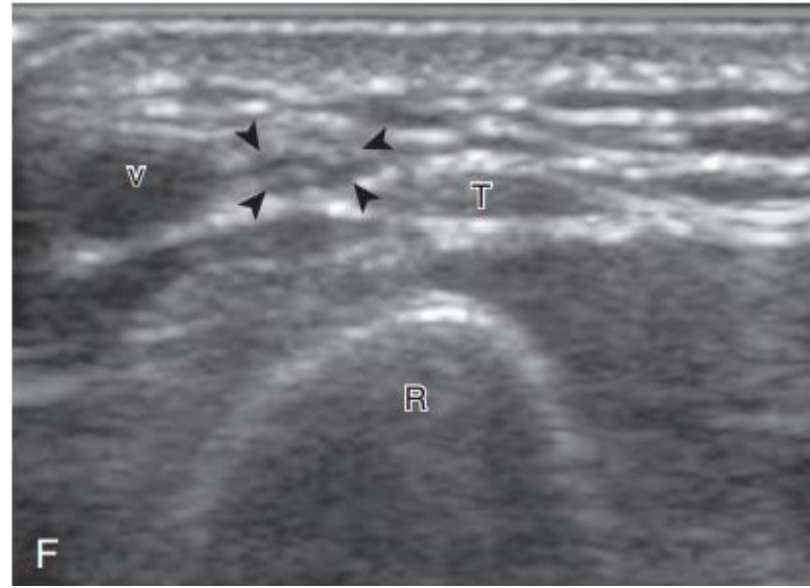

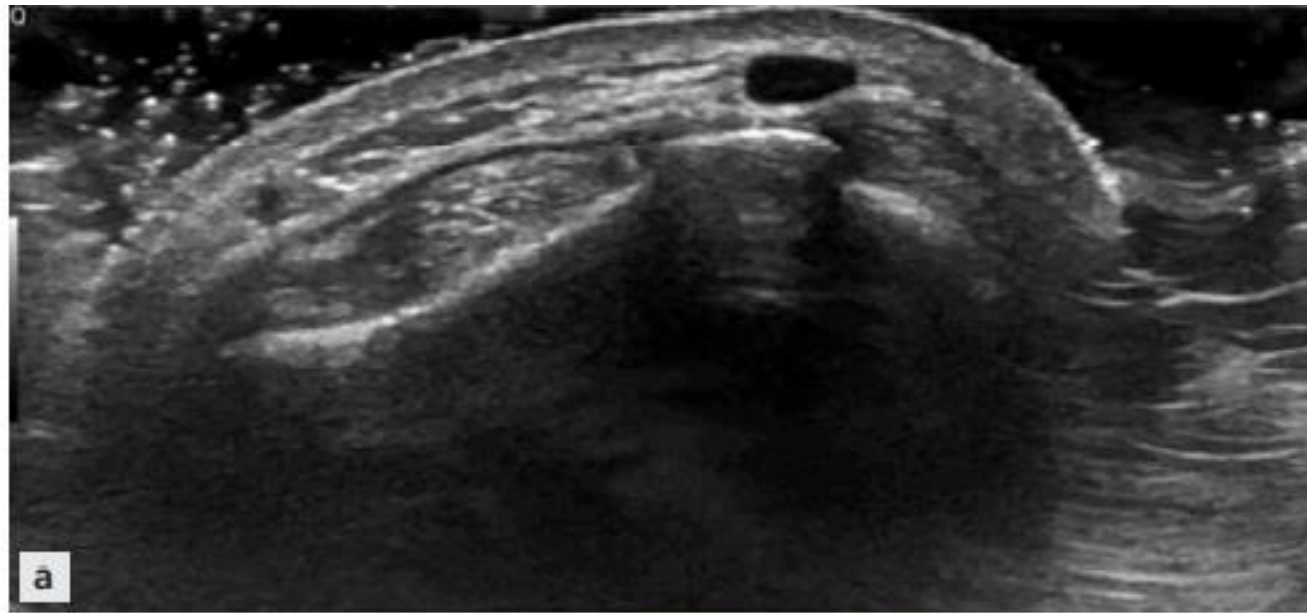

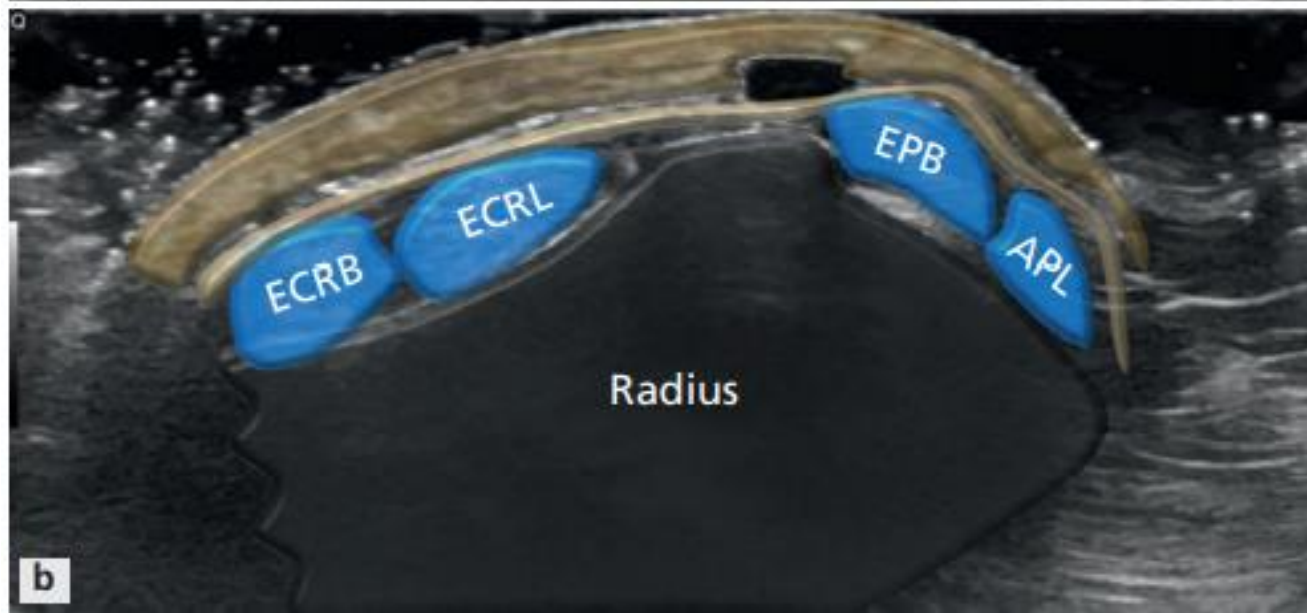

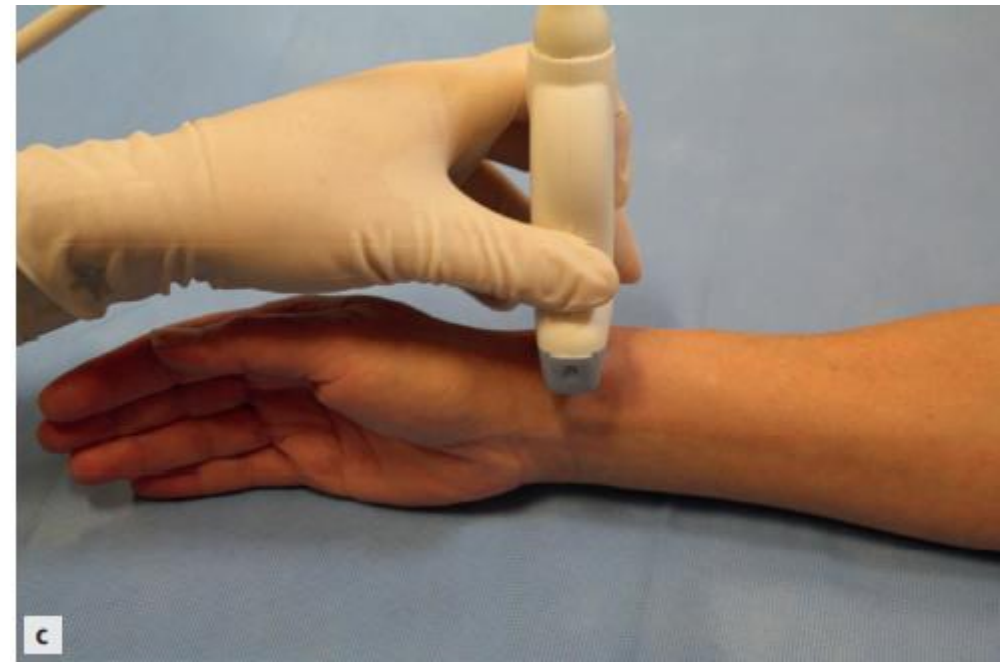

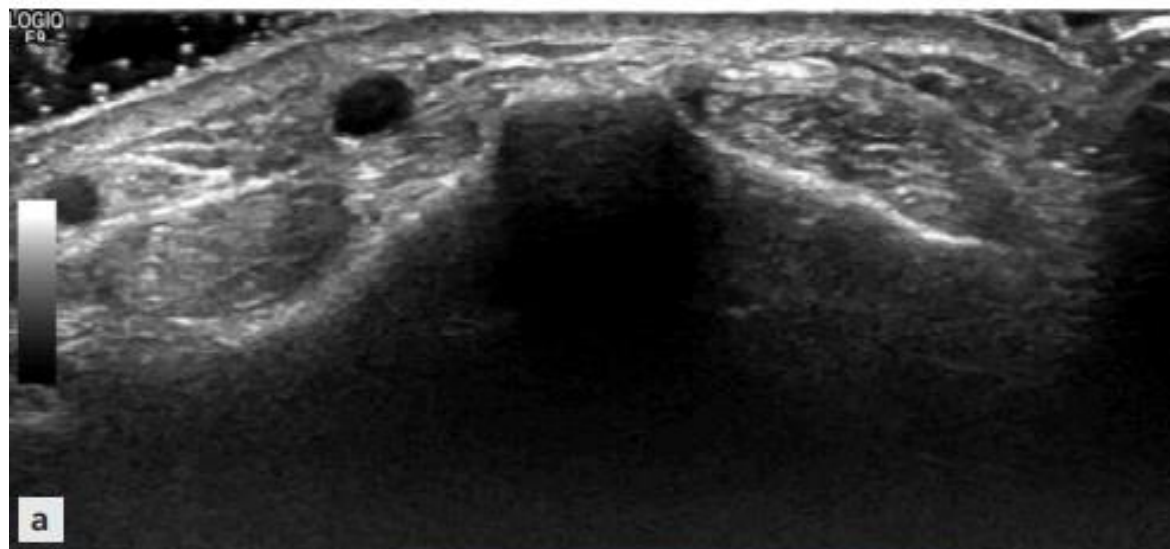

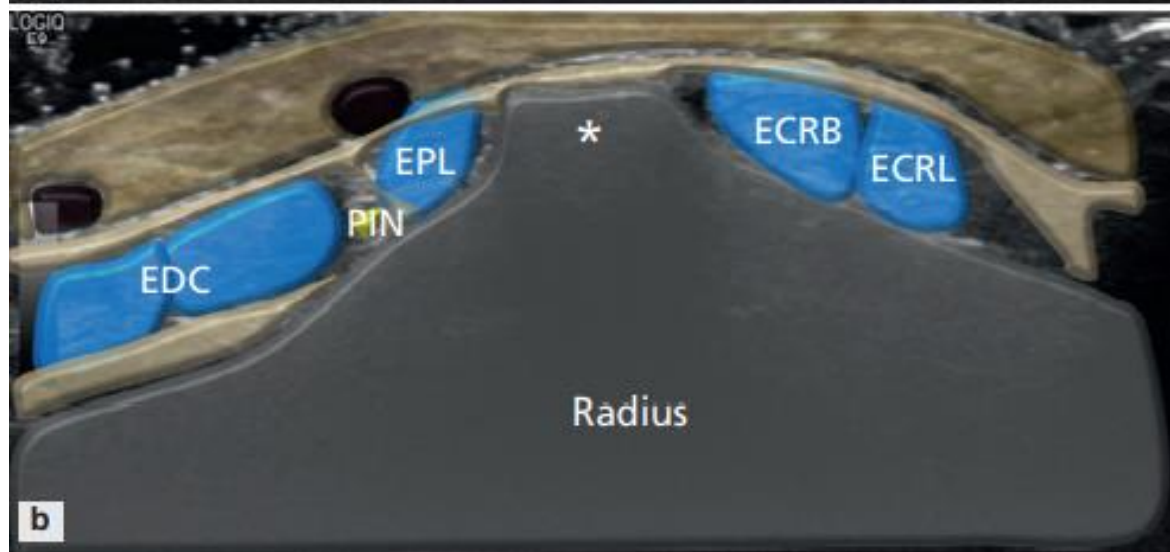

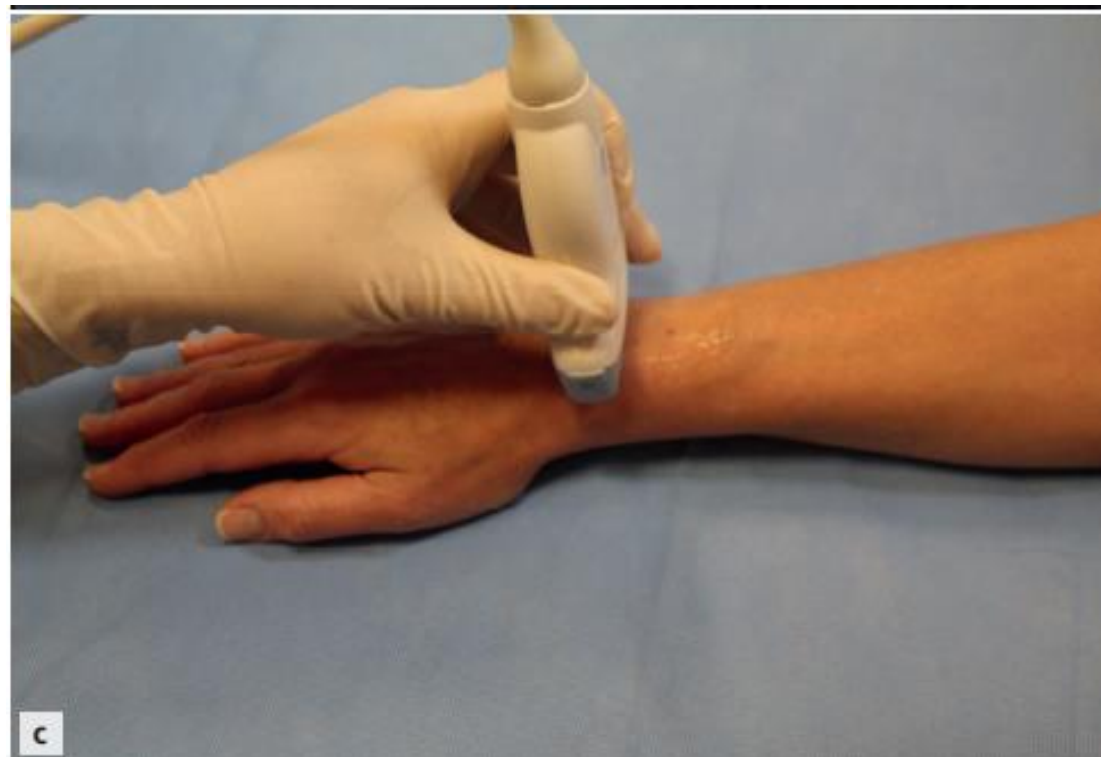

Long axis image of EC1 with the thin extensor retinaculum above it.





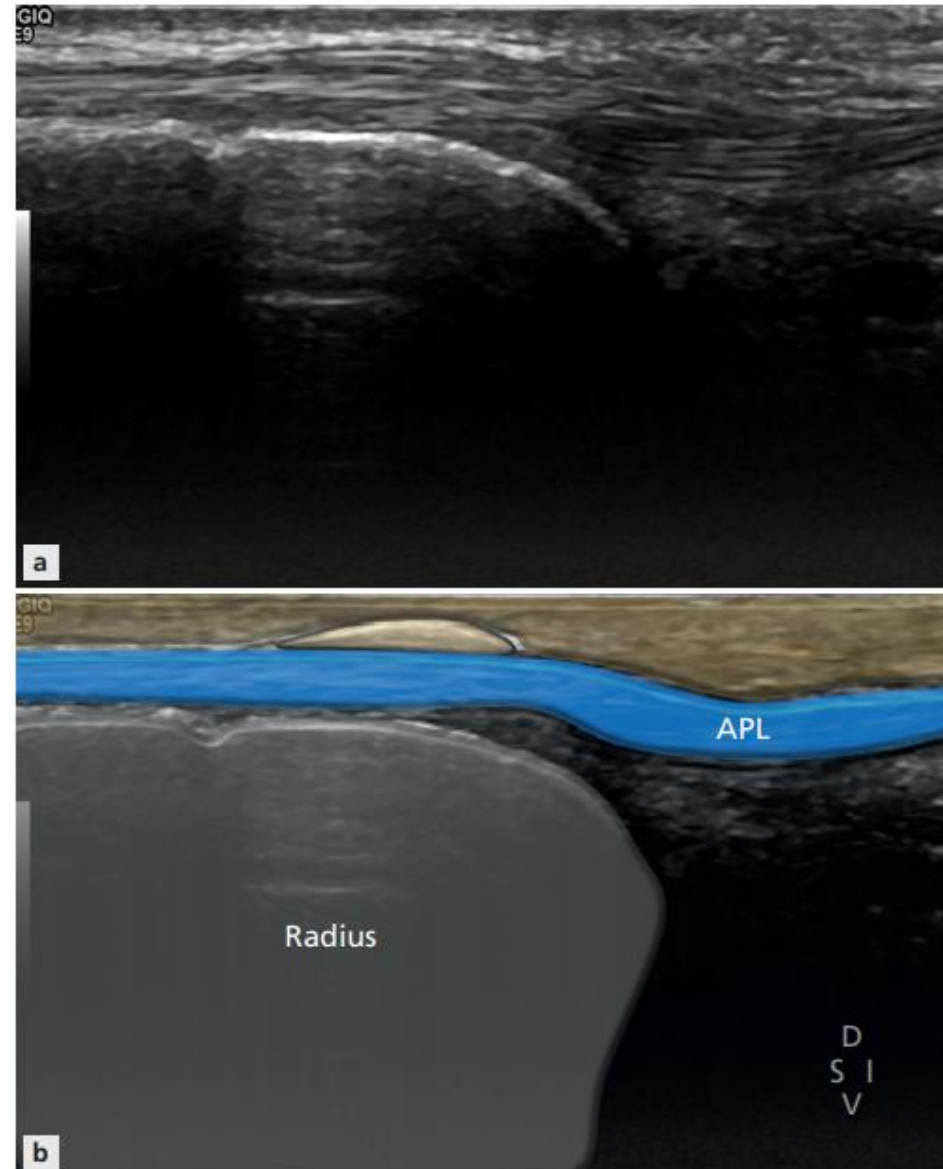

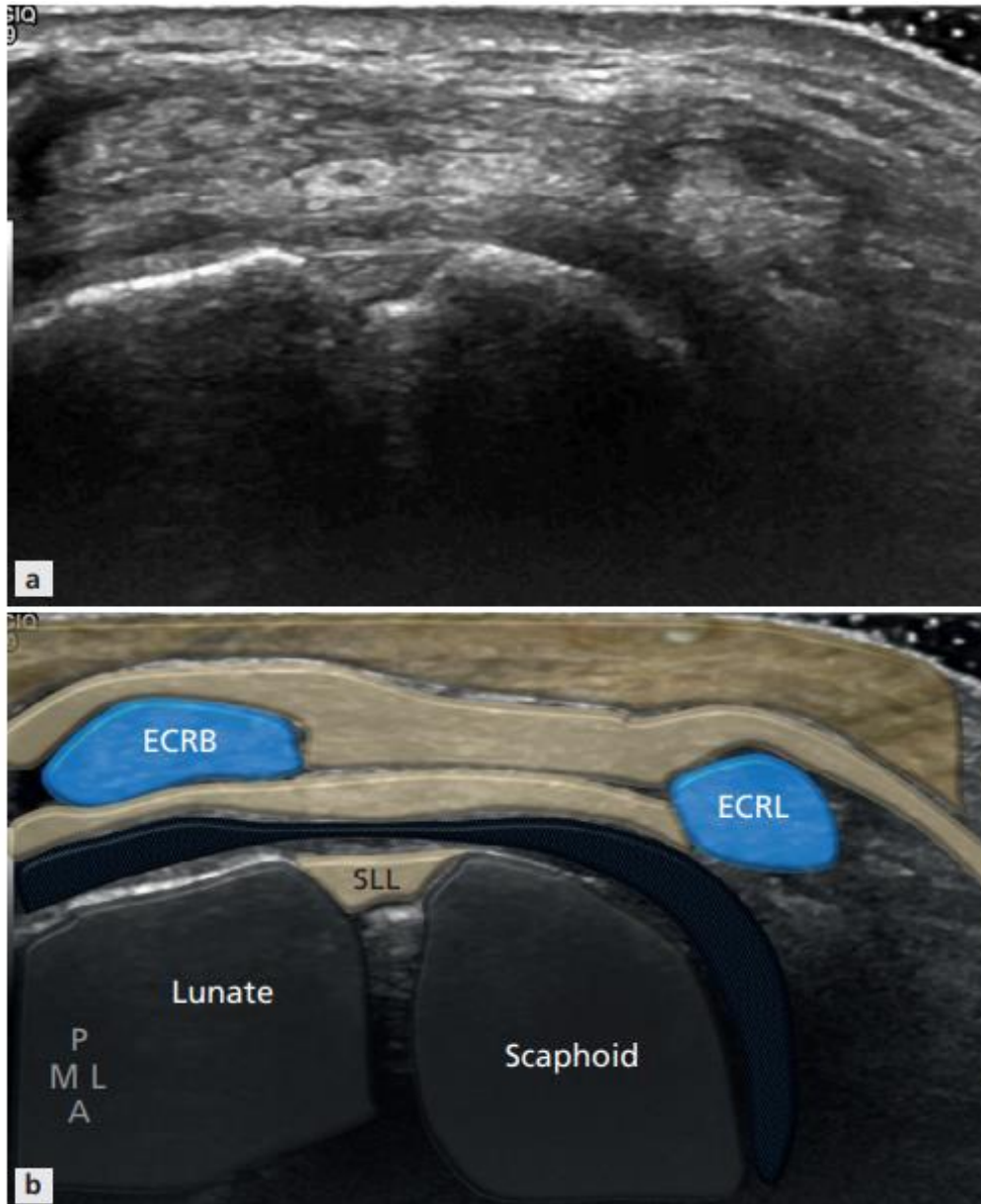

- Image over dorsal aspect of the scapholunate articulation demonstrating the short but strong scapholunate ligament.

Image of EC4 and EC5. EC5 is a single tendon, the EDM, and is a good marker for the distal radio-ulnar joint.



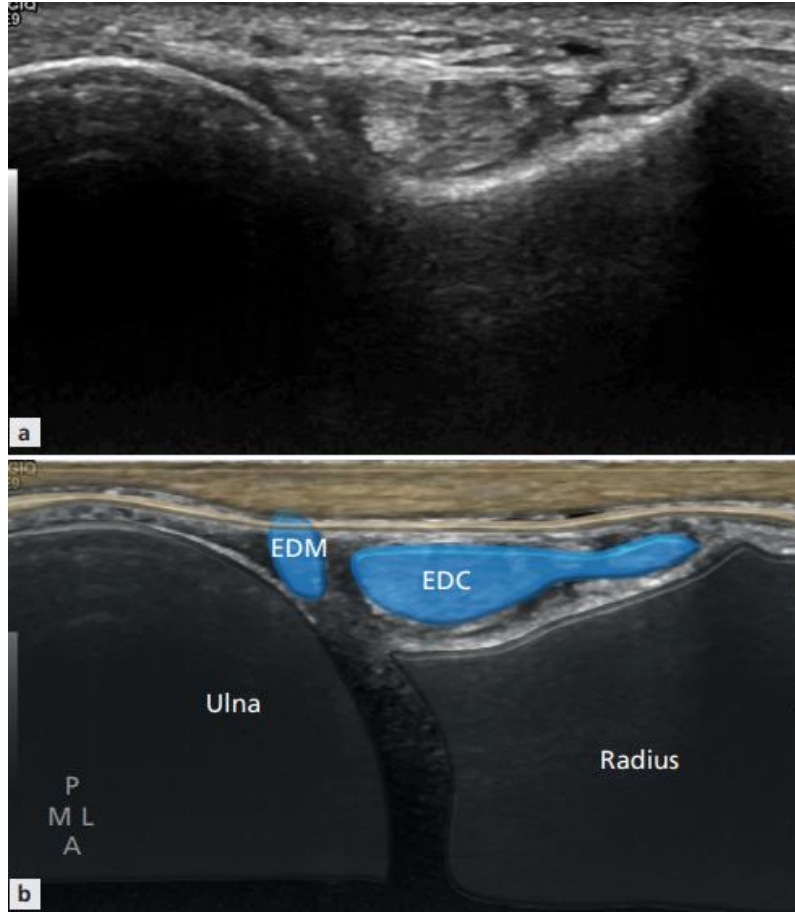

The EC5 is a good landmark for the joint.

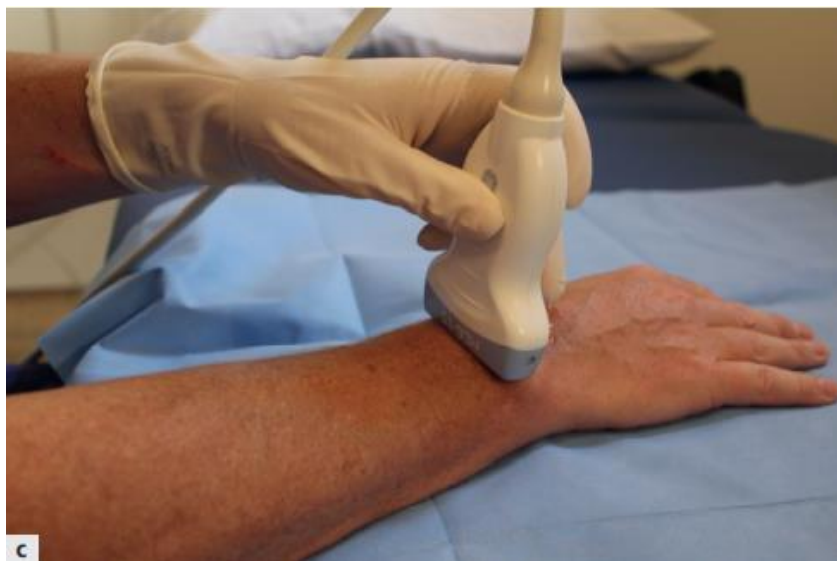

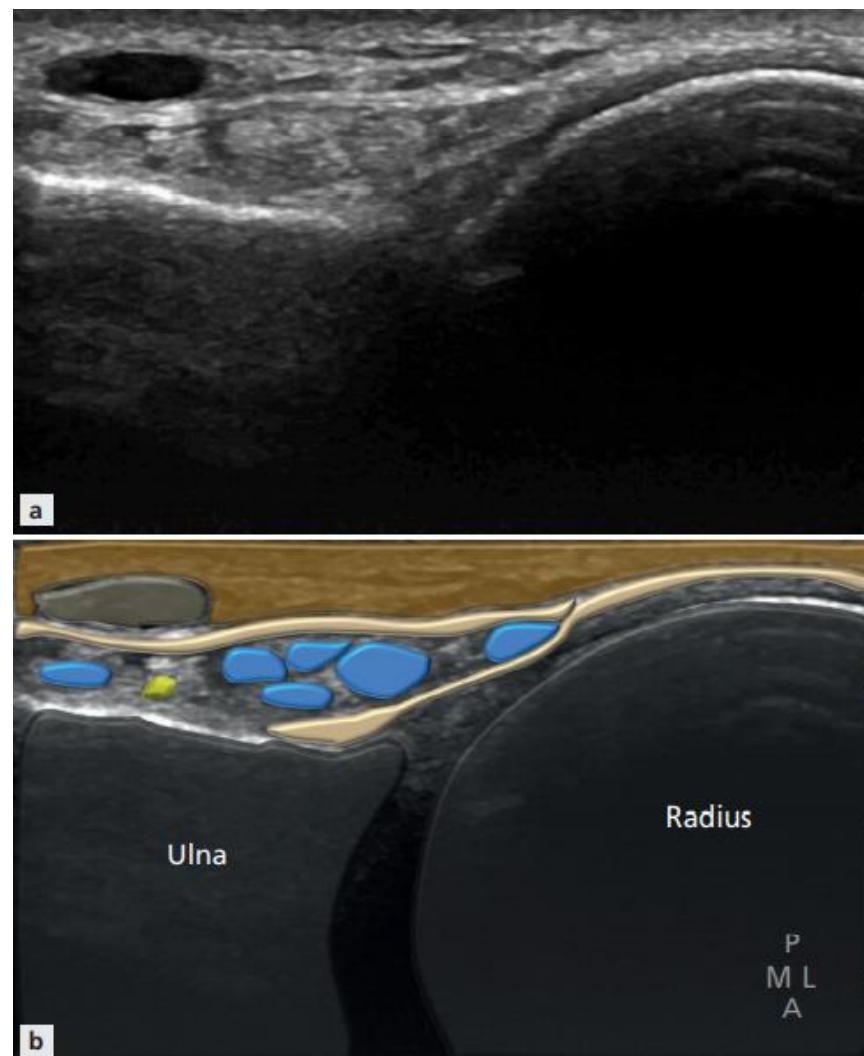

Image of the radiocarpal and midcarpal joints.
The traversing radiolunotriquetral ligament (*) is seen crossing the joint.





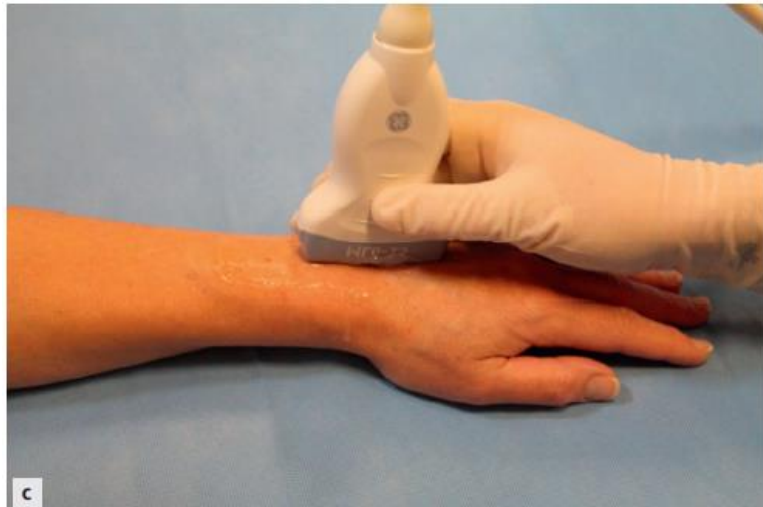

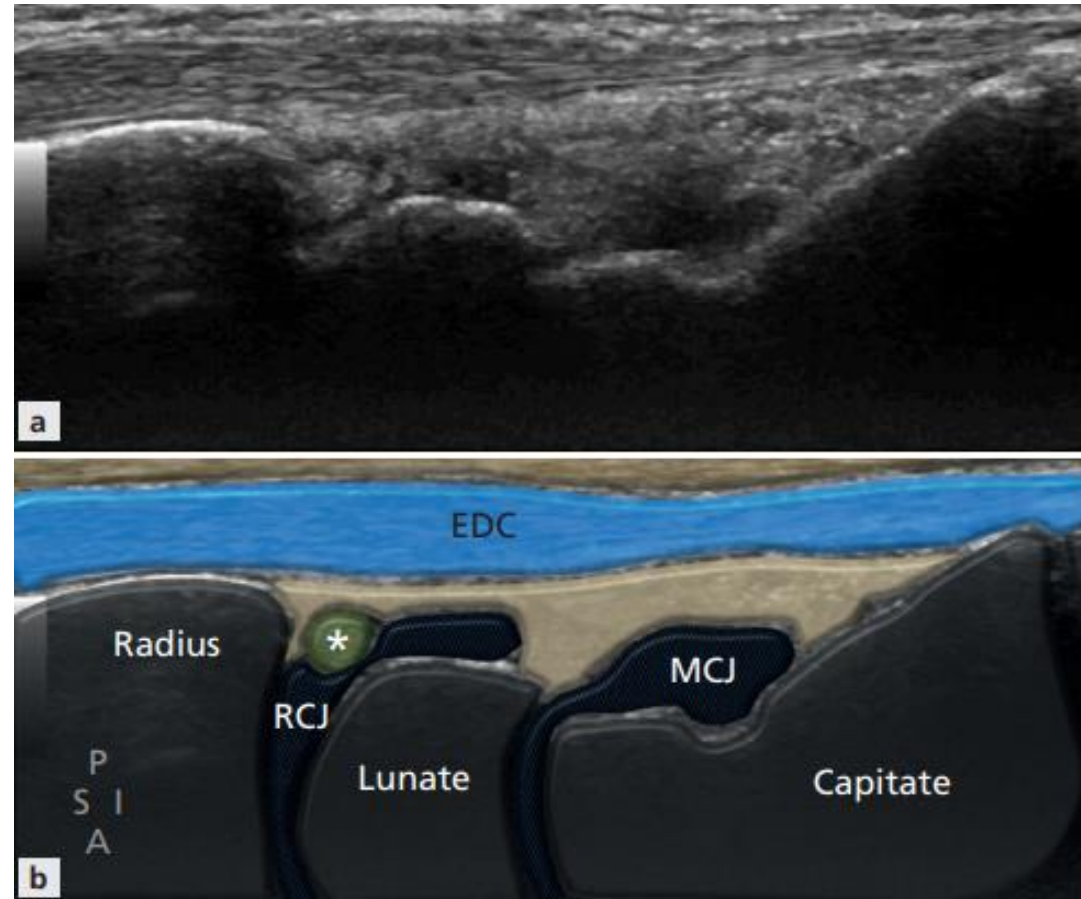

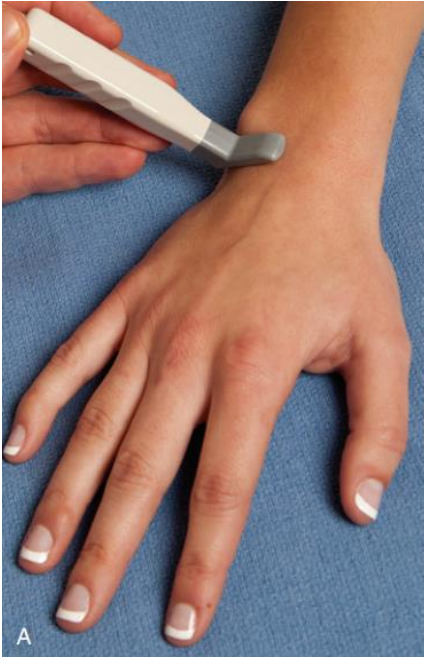

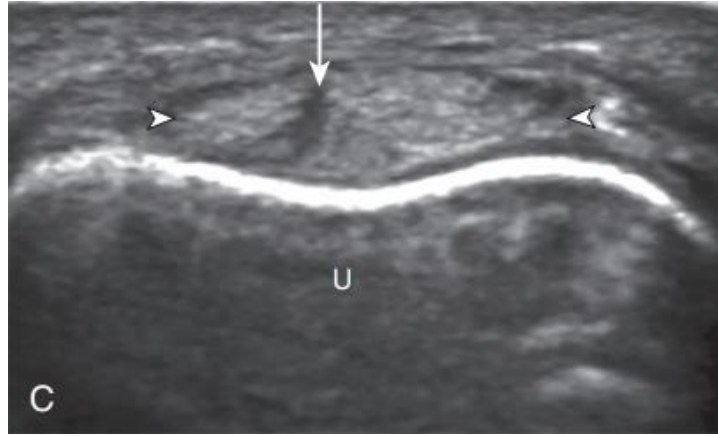

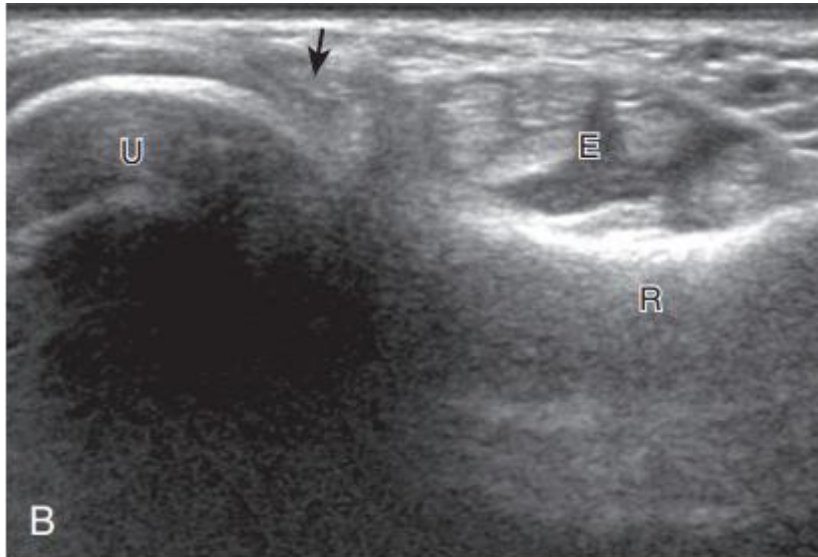

- Over the most ulnar aspect of the ulna, the **extensor carpi ulnaris** tendon is identified in a concave groove of the ulna in the sixth extensor compartment. The extensor carpi ulnaris tendon often has a normal thin hypoechoic longitudinal cleft that should not be interpreted as a tendon tear.
- The dorsal retinaculum and the deeper subsheath stabilize the extensor carpi ulnaris, with the latter attaching to the ulna. Up to 50% of the extensor carpi ulnar tendon can be located outside of the groove and still be considered normal.

Extensor carpi ulnaris is contained with the ulnar groove by a short retinaculum called the ECU subsheath.



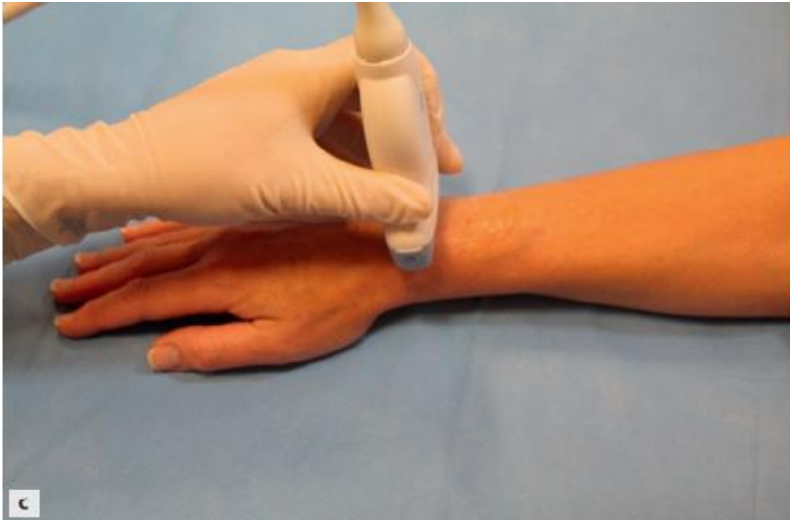

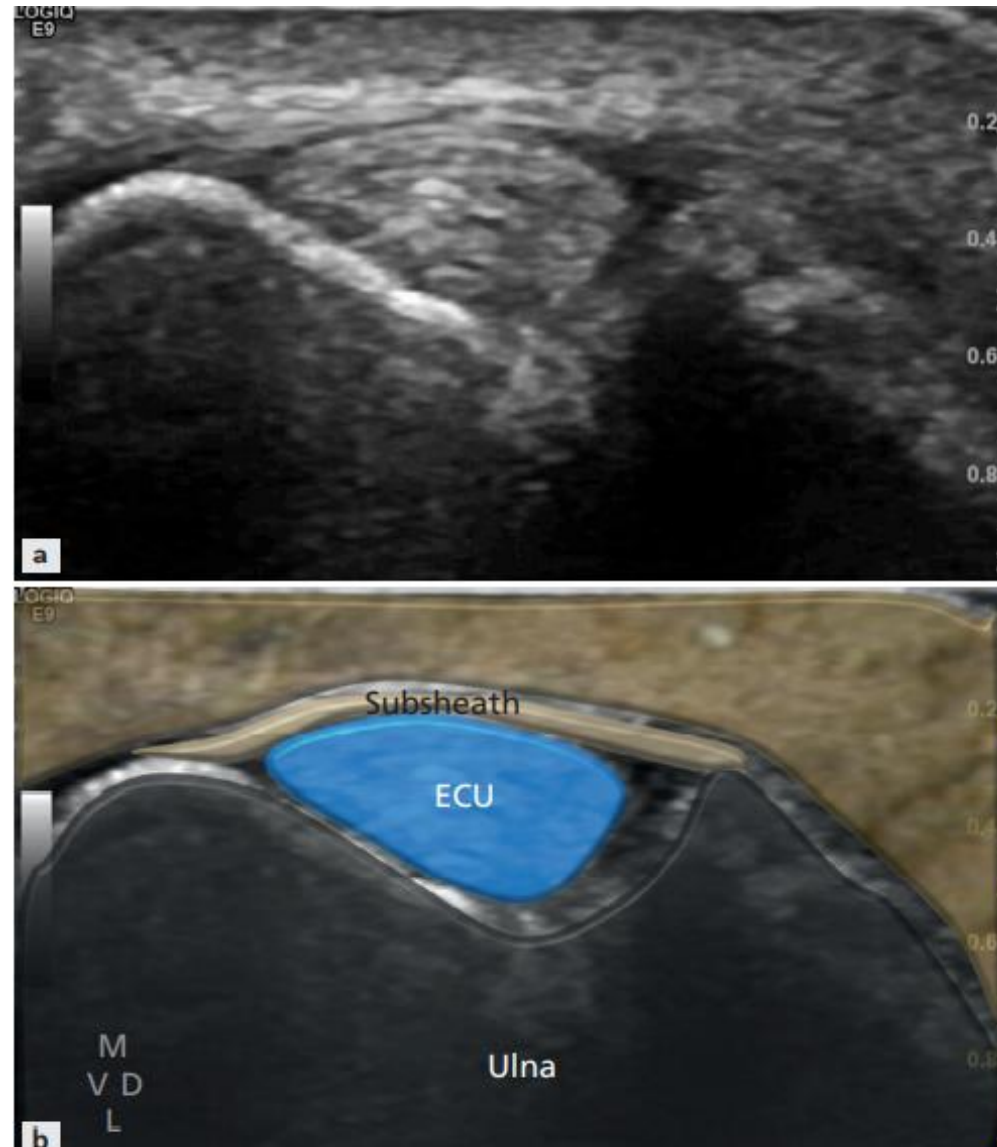

Dorsal Wrist Evaluation (Longitudinal)



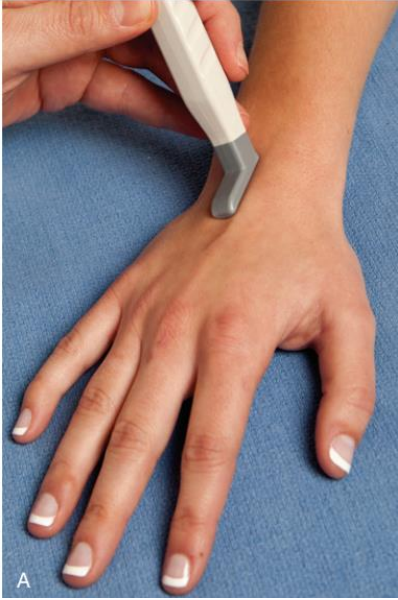

- Sagittal imaging shows (B) the extensor retinaculum (arrowheads), extensor tendons (E), and dorsal recesses of radiocarpal (arrows) and midcarpal (curved arrow) joints. C, Capitate; L, lunate; R, radius.



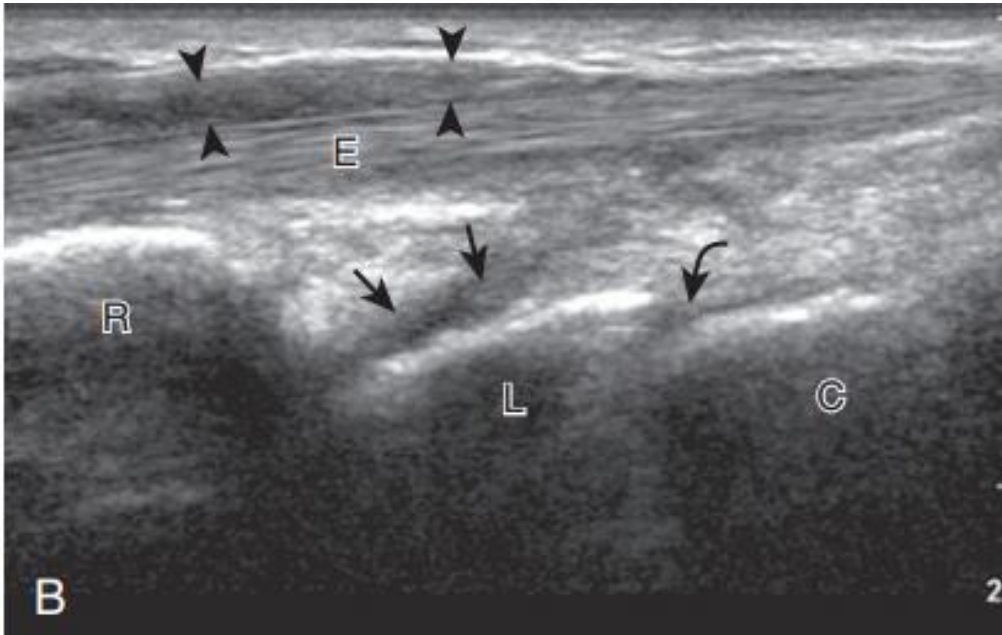

Triangular Fibrocartilage Evaluation



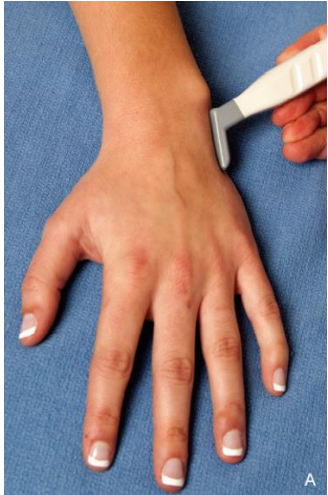

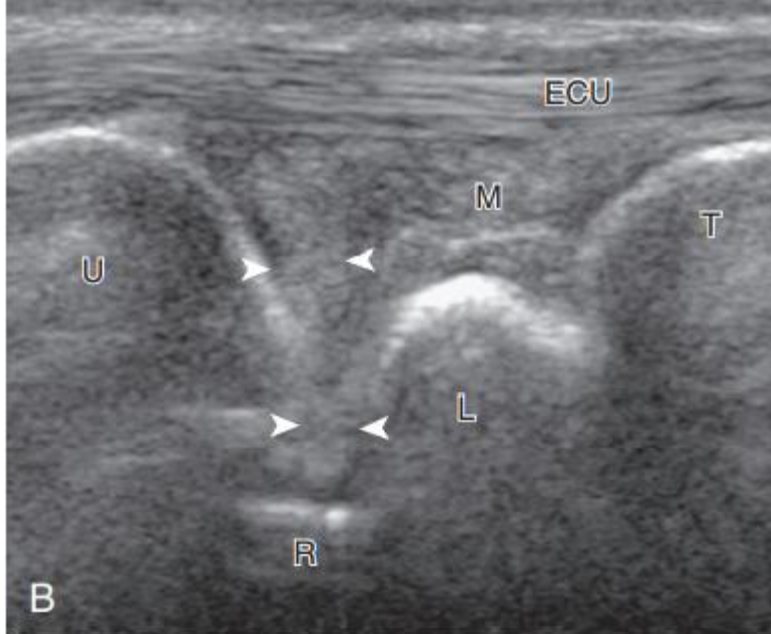

- Coronal-oblique imaging dorsal to the ulnar styloid shows (B) the triangular fibrocartilage (arrowheads) and the meniscus homologue (M). ECU, Extensor carpi ulnaris; L, lunate; R, radius; T, triquetrum; U, ulna

Joint abnormalities

- **Anechoic distention** of a joint recess typically represents **simple fluid** although possible etiologies include **degenerative, reactive, traumatic,** and **inflammatory** causes; if there is concern for **infection**, ultrasound-guided **aspiration** should be considered



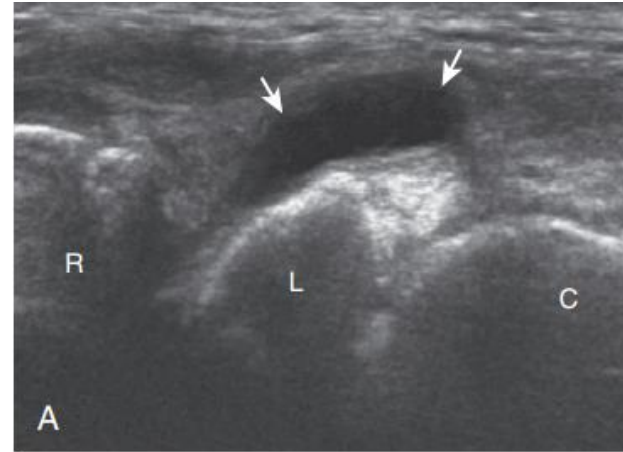

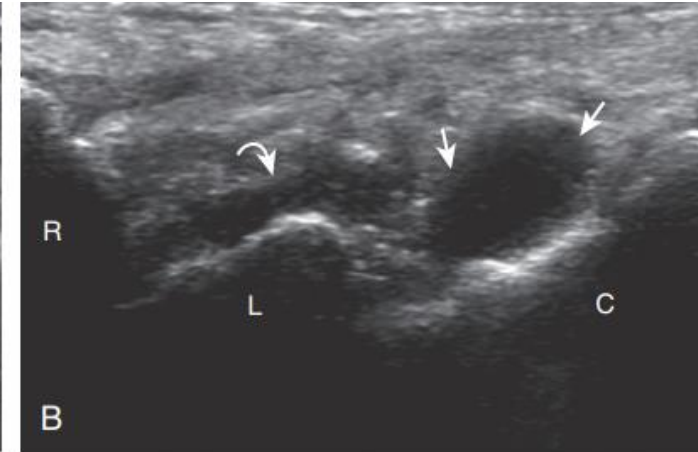

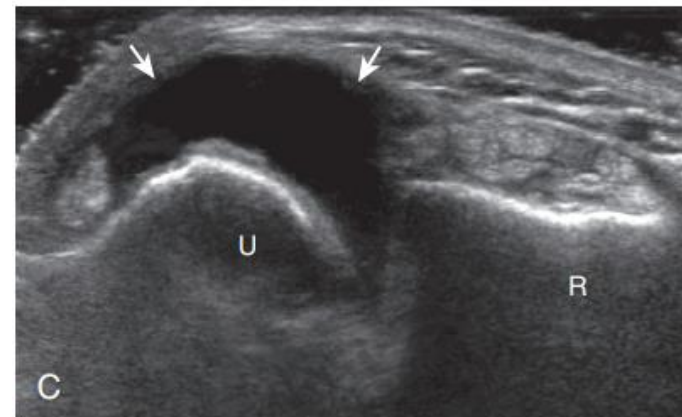

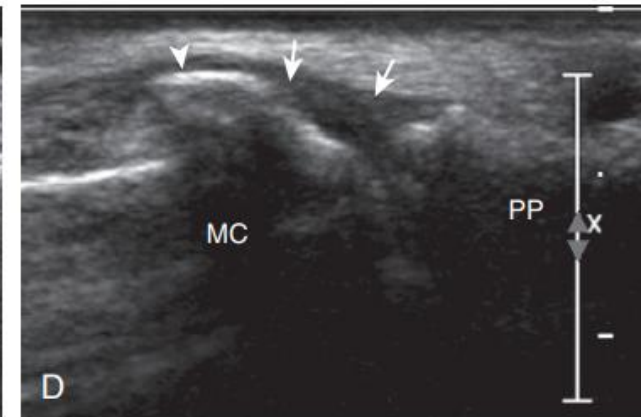

- If a joint recess distention is **not anechoic**

1-complex fluid

2-synovial hypertrophy

- both may appear **hypoechoic** or **isoechoic** compared with the overlying subcutaneous tissues

- Complex fluid

1. collapses with transducer pressure or joint movement
2. swirling of echoes within the recess
3. no internal flow on color Doppler imaging



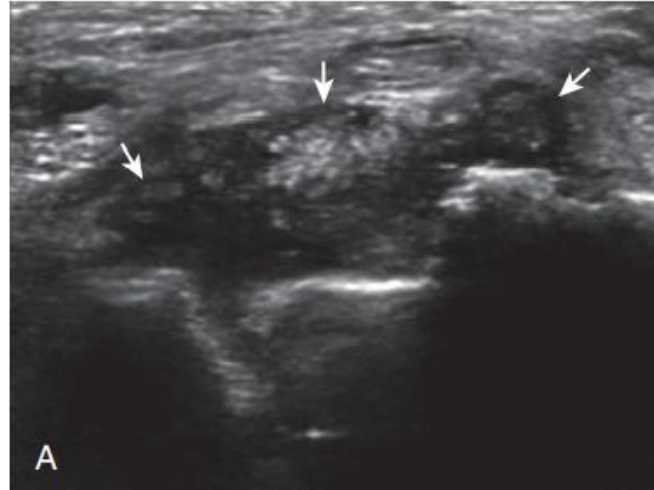

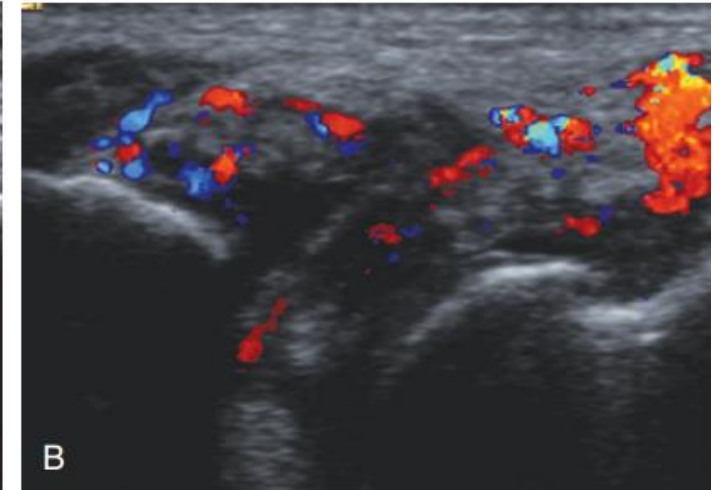

synovial hypertrophy

In contrast

- if there is
 1. no displacement
 2. little compressibility of the joint recess
 3. internal flow on color Doppler imaging



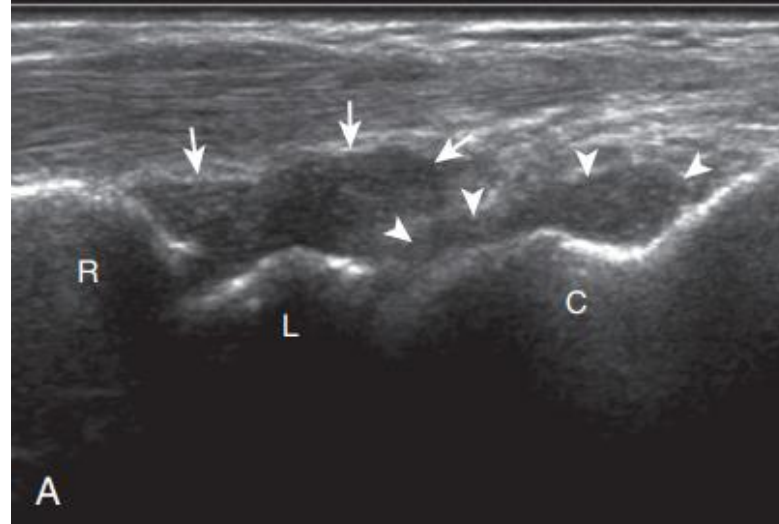

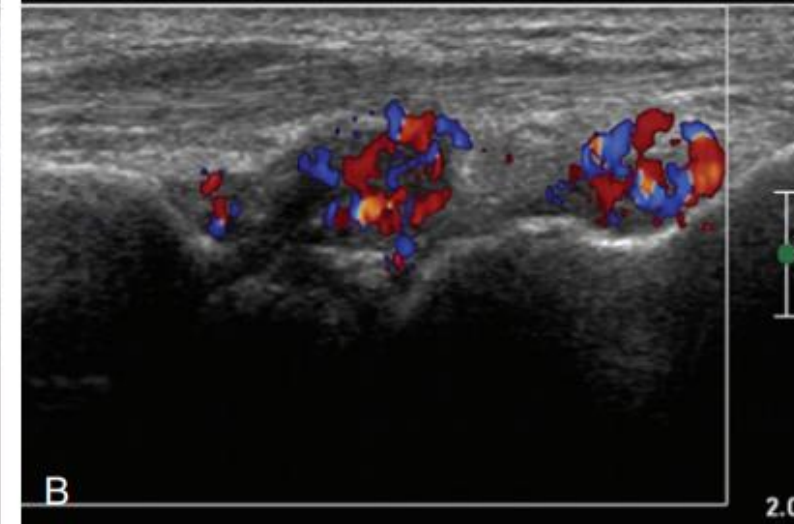

Active inflammatory synovitis

- is usually **hypoechoic** with **hyperemia** on color Doppler imaging
- When evaluating superficial structures, the transducer should be “floated” on a thick layer of gel with minimal transducer pressure so as to not compress the vascularity



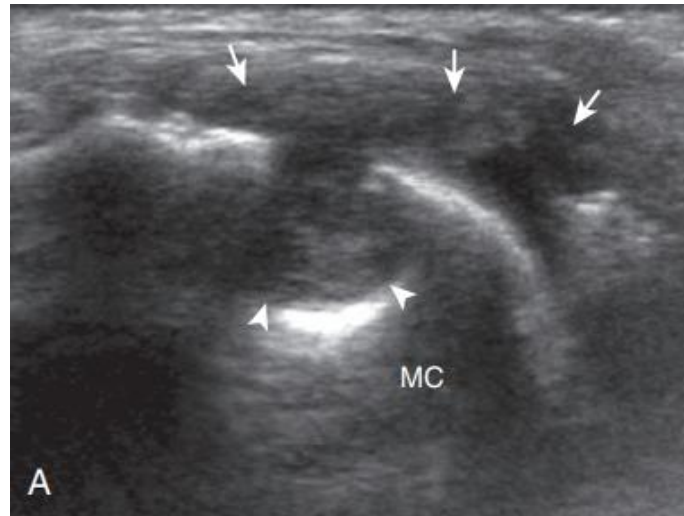

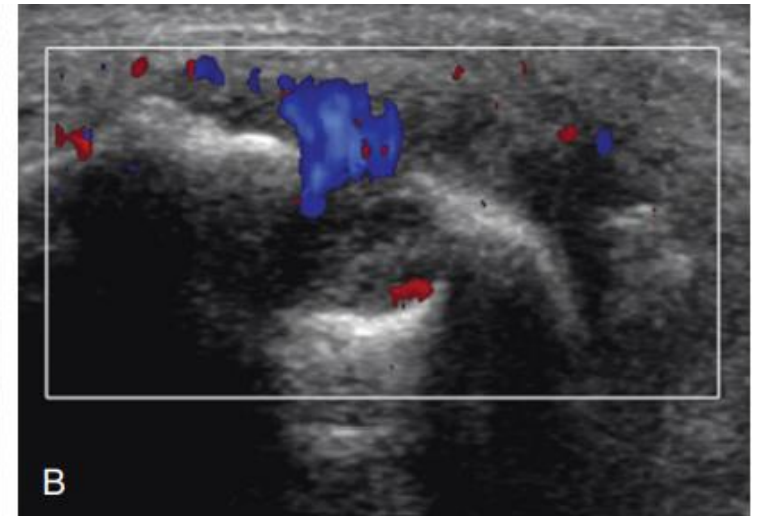

Synovial hypertrophy

- appears as **nondisplaceable** and poorly or **noncompressible** distention of a joint recess that is **hypoechoic** or less frequently **isoechoic or hyperechoic** compared with the adjacent subdermal fat

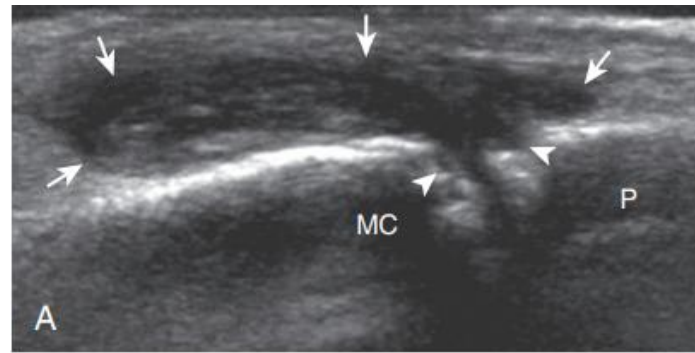

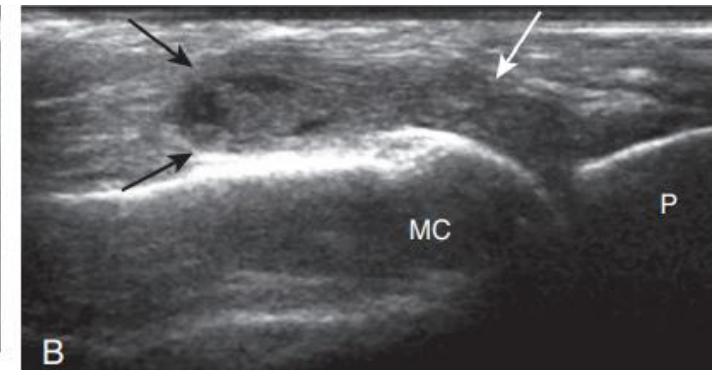

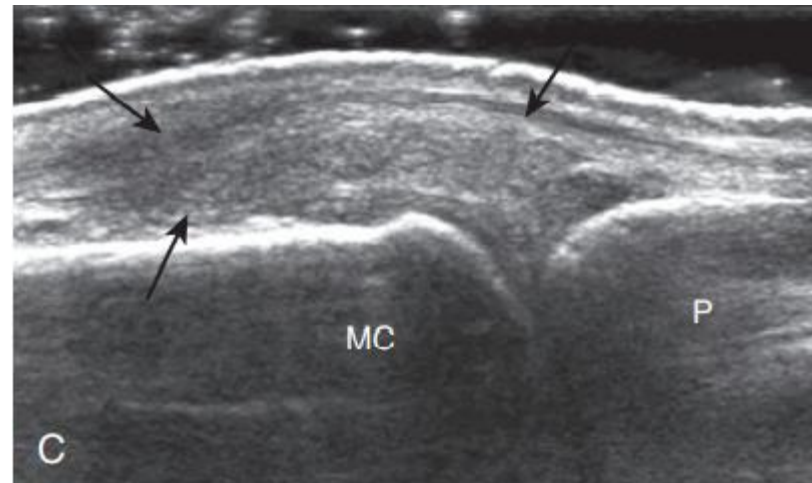

Erosion

If inflammatory synovitis is suspected, the hypoechoic hyaline articular cartilage and the adjacent bone cortex should be evaluated for **erosions** where thinning or defects of the hyaline cartilage may be identified

- While the cause for an erosion can be from many inflammatory conditions, a **large erosion** at the **second or fifth metacarpal head**, or **distal ulna**, suggests **rheumatoid arthritis** as the etiology

- A **small depression** in the dorsal metacarpal at the edge of the hyaline cartilage can be a **normal variation**, especially at the second metacarpal
- Unlike a true erosion, this cortical depression is **usually smooth and shallow (less than 2 mm) without cortical disruption**; however, the **absence of synovial hypertrophy is a critical finding to suggest a normal variation**
- cortical irregularity is normally seen at the **lunate** and **triquetrum** related to vascular channels and can simulate erosion

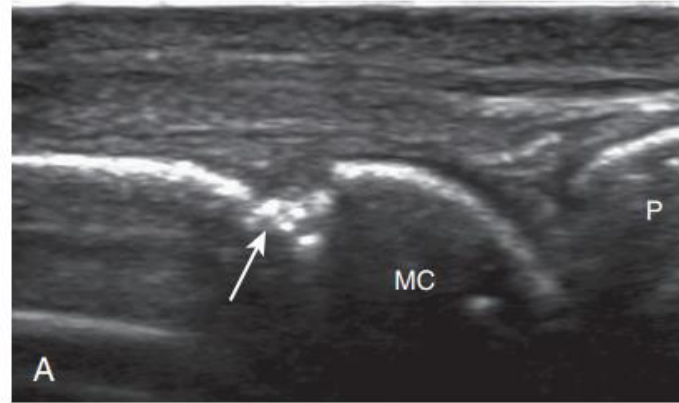

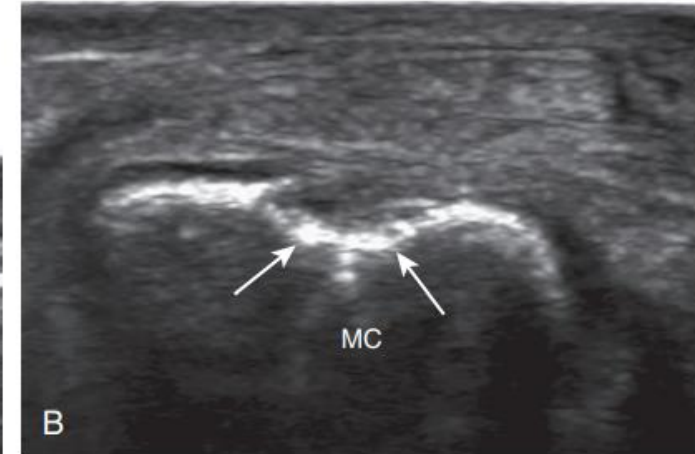

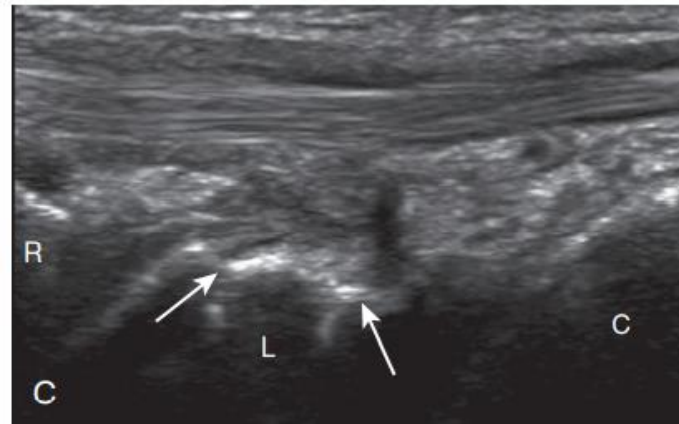

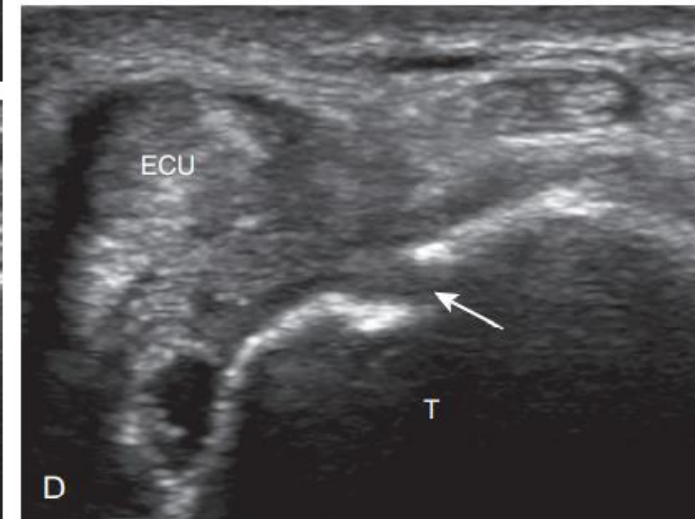

Protocol for inflammatory arthritis screening mainly RA

- the metacarpophalangeal joints of each **index** and **long** fingers,
- the three joints of each wrist,(RC, RU, mid carpal)
- the **fifth metatarsophalangeal joint** of the **foot**
- Focused assessment at any symptomatic site
- although other protocols additionally include the **proximal interphalangeal joints of the index and long** fingers
- Screening for **synovial hypertrophy** with **hyperemia** and **erosions** increases the likelihood of an inflammatory arthritis

Tendon and muscle abnormalities

- **Tenosynovitis** is characterized by distention of the synovial sheath around the tendon
- **Similar to a joint recess**, distention of a tendon sheath may be predominantly **anechoic**
- **NOT anechoic**,
 1. **complex fluid**
 2. **synovial hypertrophy**



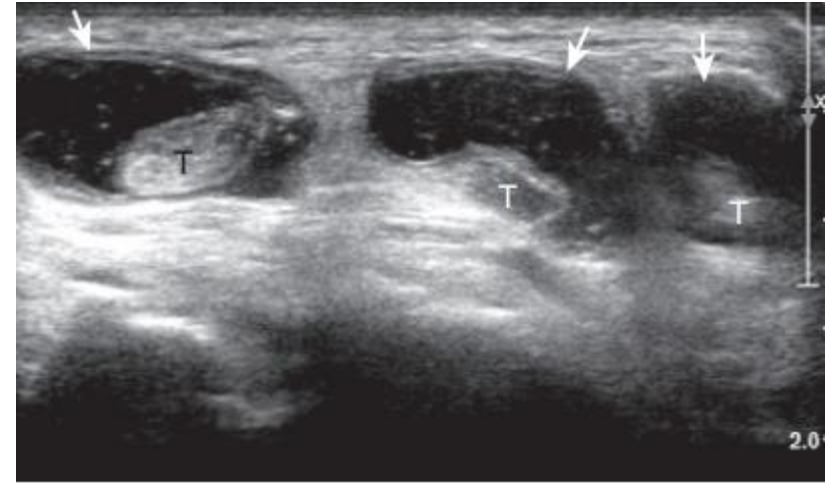

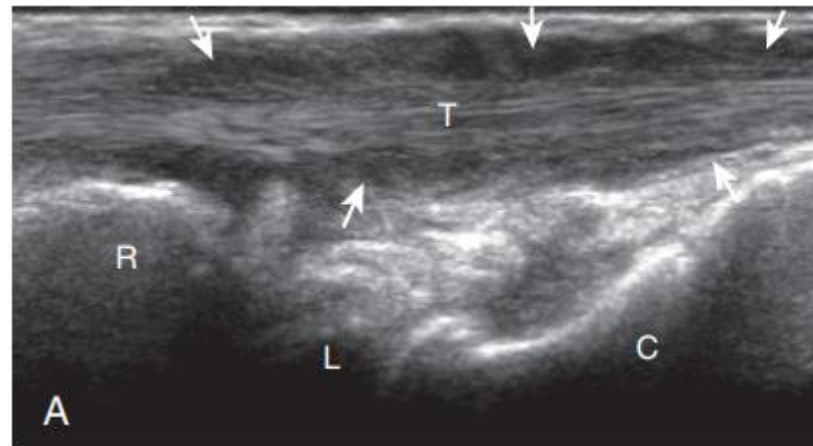

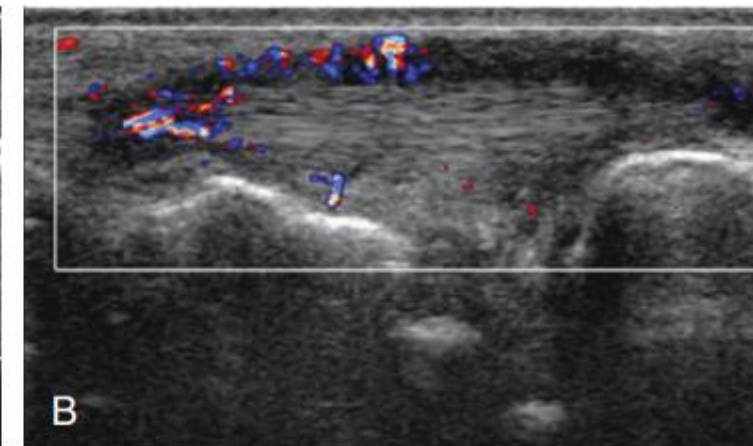

Complex fluid

1. Compressibility
2. movement of internal echoes with transducer pressure,
3. and lack of flow on color Doppler imaging suggest

synovial hypertrophy

1. non-compressibility
2. No movement in internal echoes
3. flow on color Doppler imaging

Synovial hypertrophy

- is most commonly **hypoechoic**, or **less commonly isoechoic** or **hyperechoic** compared with subdermal fat
- Tenosynovitis may cause **erosion** of an adjacent bone, such as the **ulnar styloid with rheumatoid arthritis**

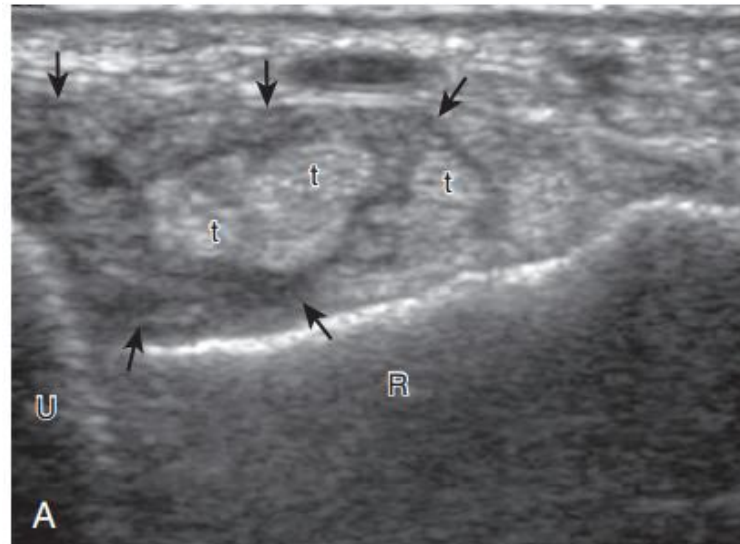

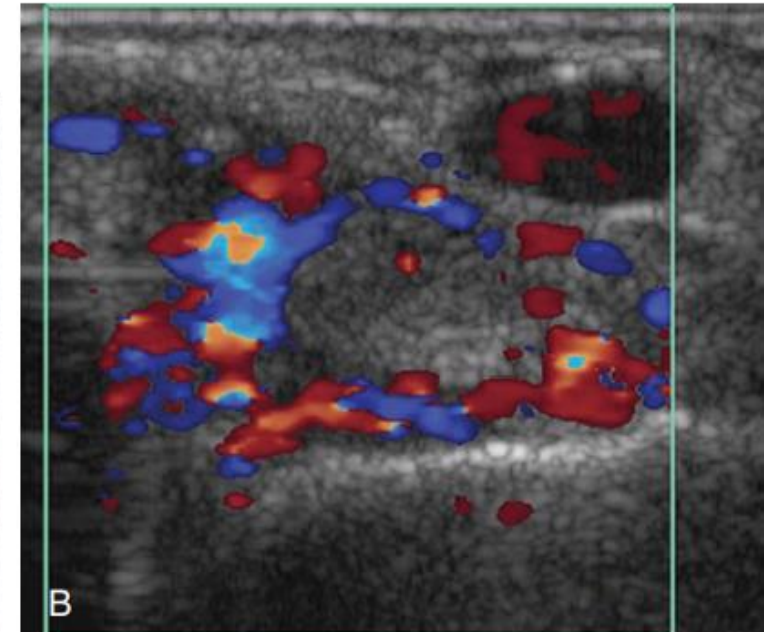

Screening in RA

- the **extensor carpi ulnaris** and **second flexor tendon**, can indicate early disease and further progression

Tendinosis

- Tendinosis represents tendon **degeneration**, typically from **overuse**, and is characterized by **hypoechoic tendon enlargement without** disruption of tendon fibers



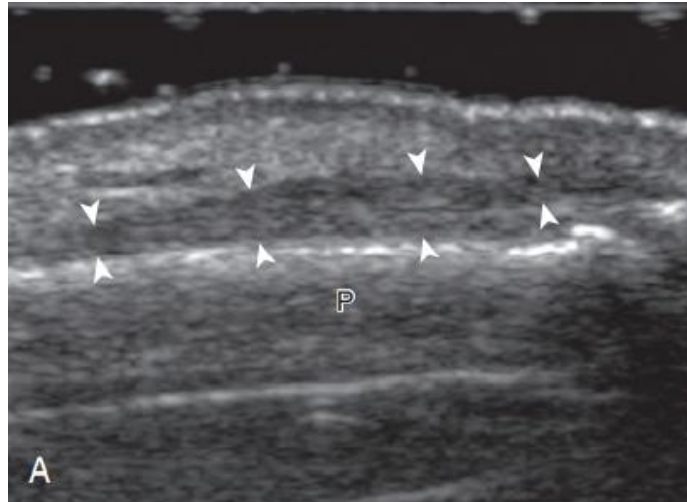

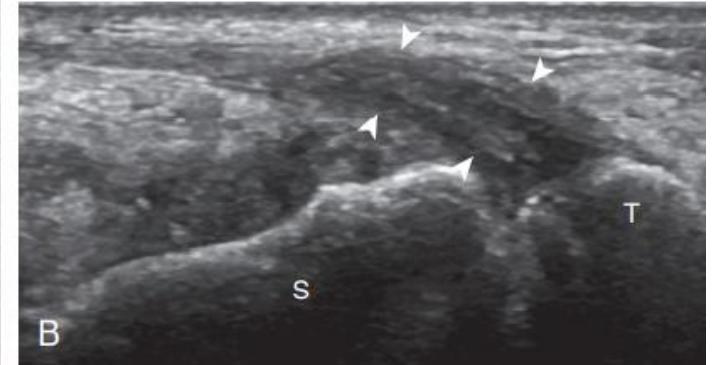

Partial tendon tear

- The finding of **incomplete hypoechoic or anechoic** tendon fiber disruption indicates partial-thickness tendon tear



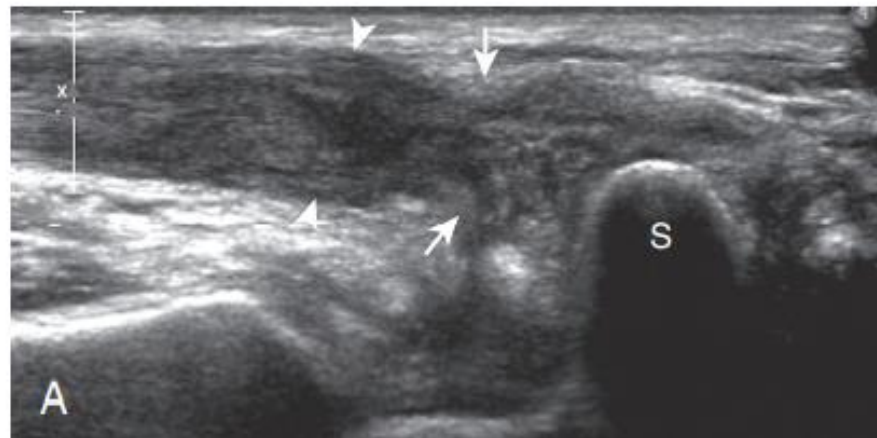

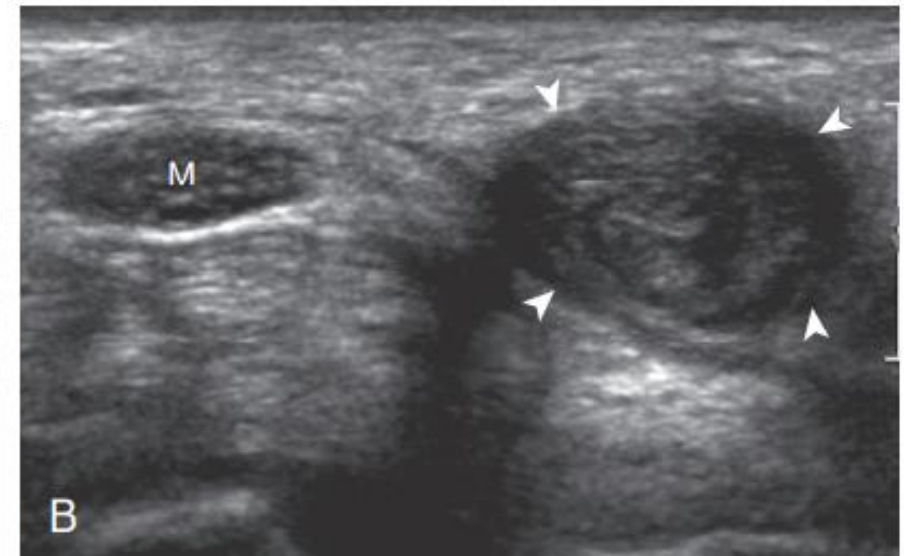

Full thickness Tendon Tear

- The finding of **complete fiber disruption** indicates a full-thickness tendon tear

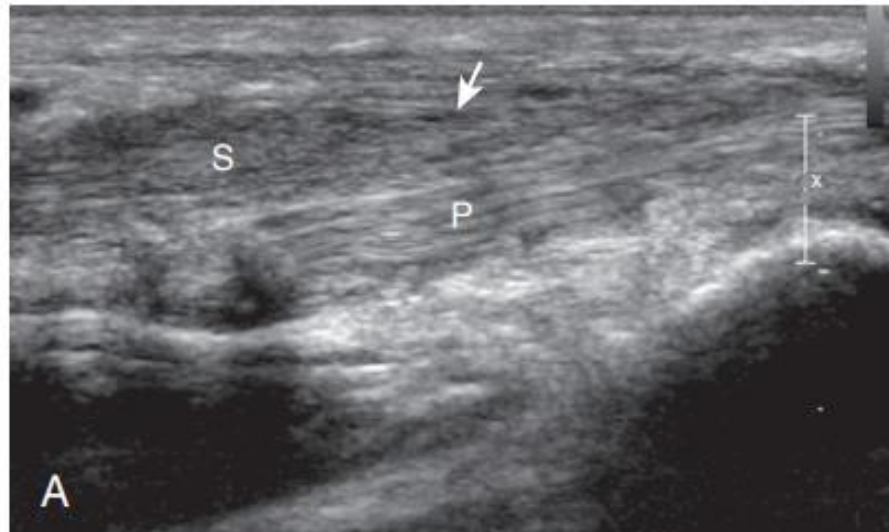

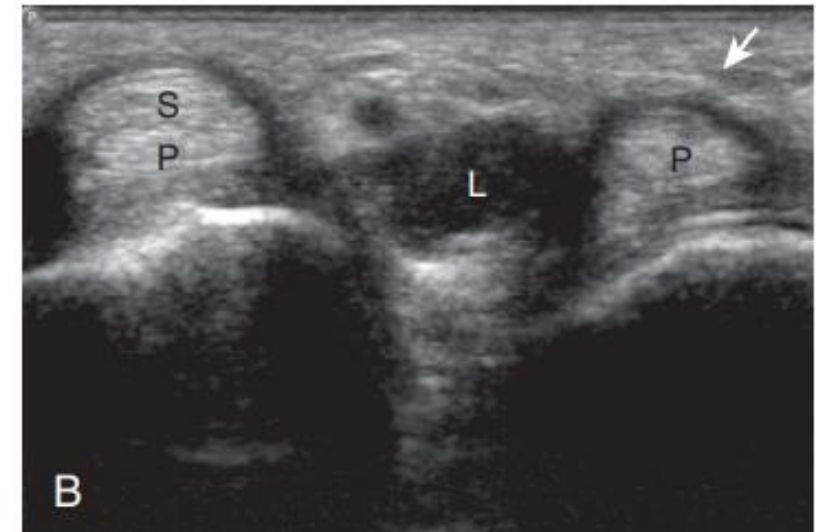

Trigger finger

- impaired flexor tendon gliding is caused by tendon constriction due to thickening of the A1 pulley with possible cyst formation, pulley hyperemia, tendinosis, and tenosynovitis

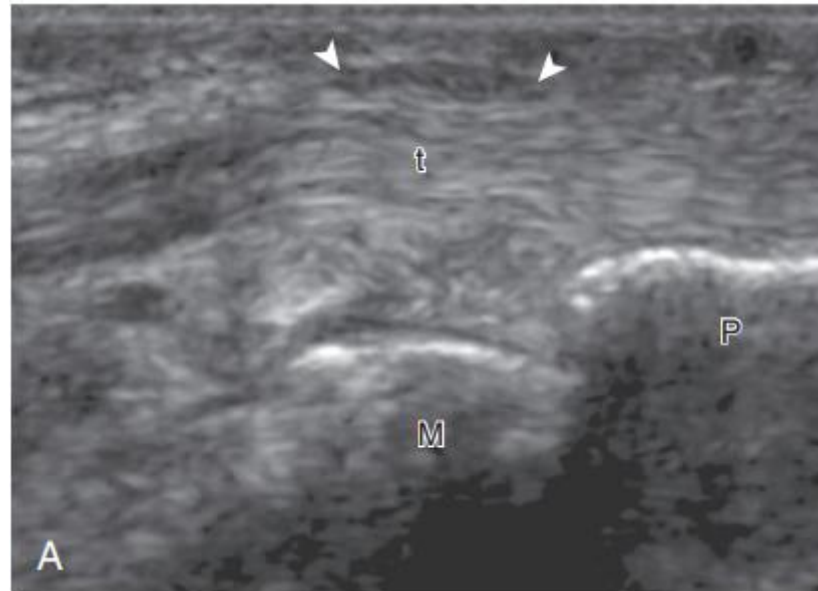

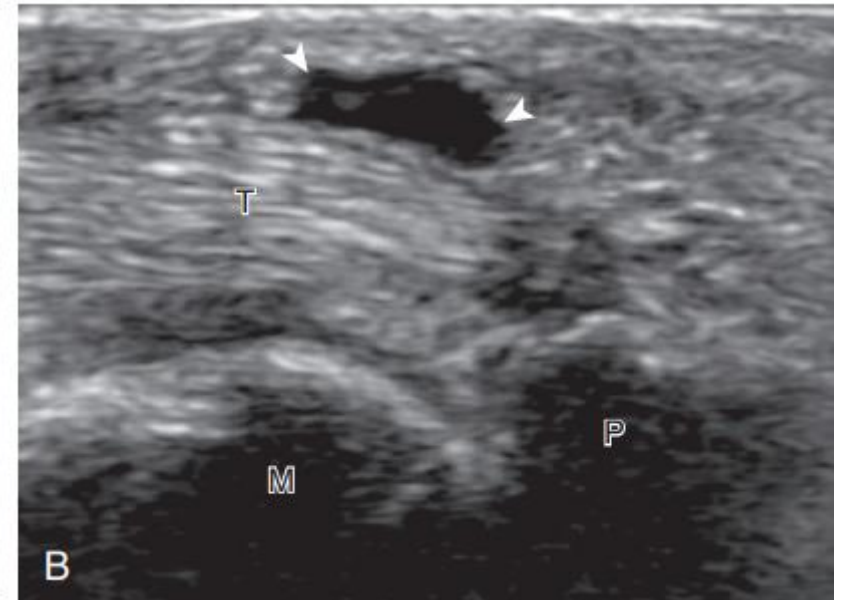

CTS(other technique)



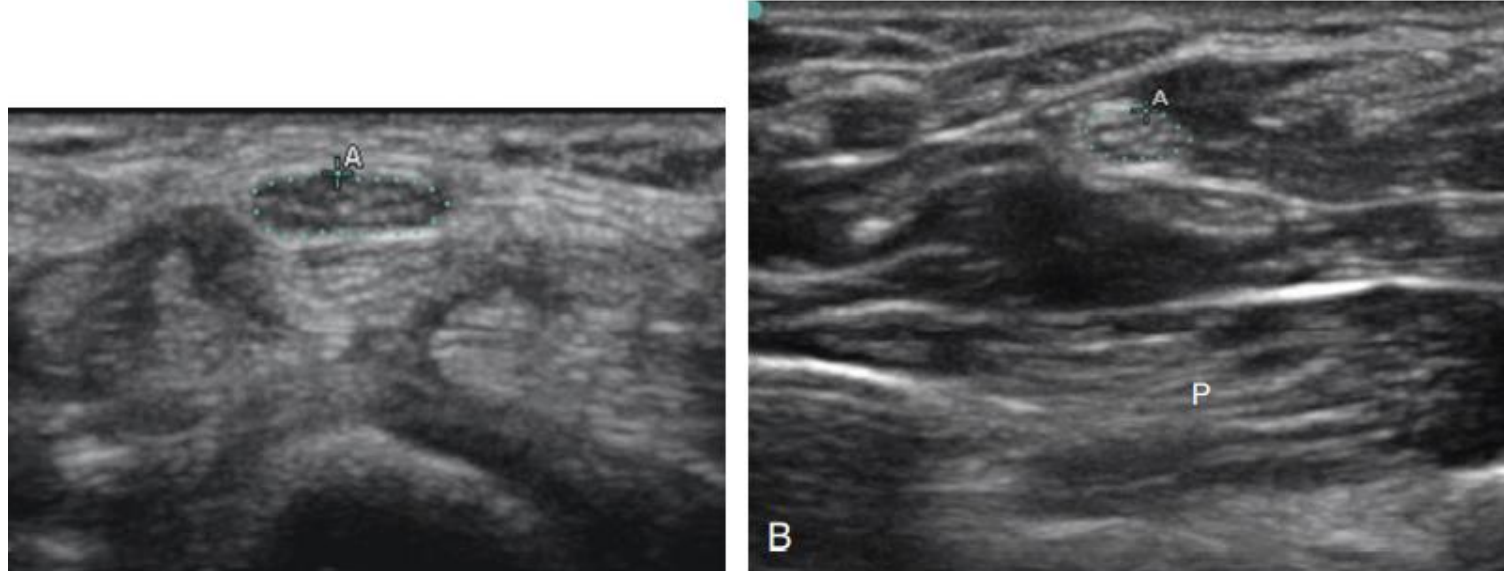

- Carpal Tunnel Syndrome: Measurement Technique. Ultrasound images in short axis to the median nerve at the level of (A) carpal tunnel and (B) pronator quadratus (P) show the circumferential trace method of calculating median nerve area which was greater than 2 mm² difference comparing proximal to distal.

Bifid median



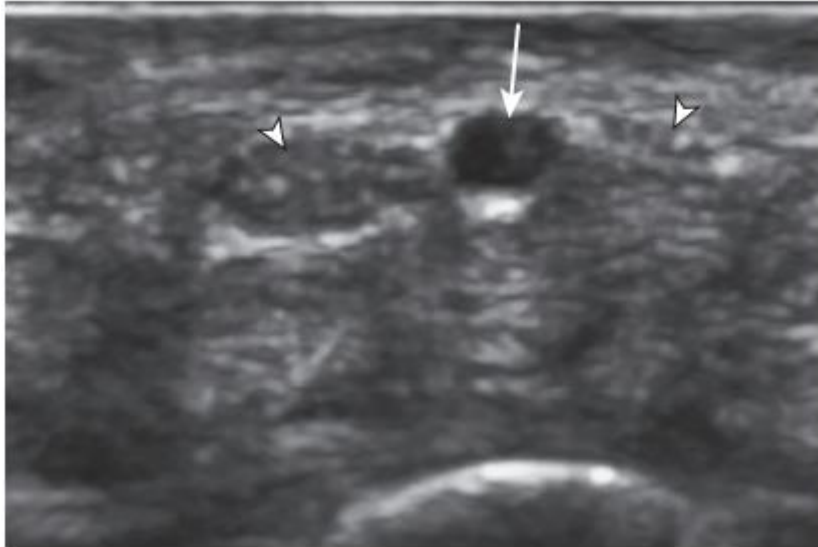

- Bifid Median Nerve and **Persistent Median Artery**.
Ultrasound image in short axis shows bifid median nerve (arrowheads) and a large persistent median artery (arrow).

CTS and ganglion cyst



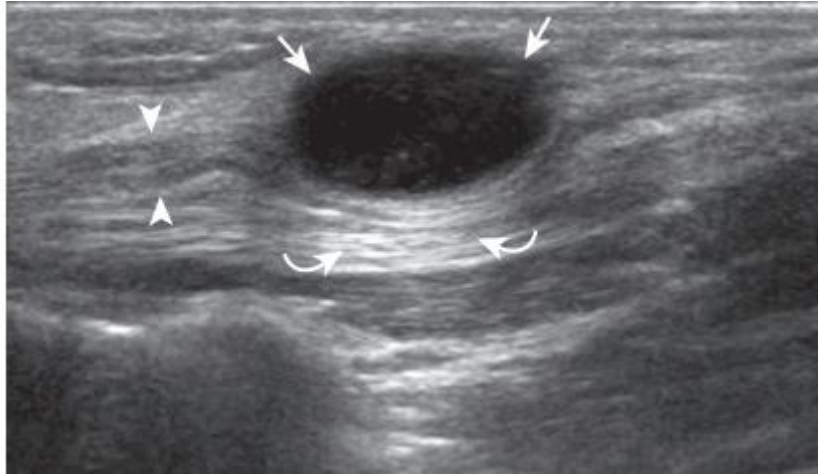

- Carpal Tunnel Syndrome: Ganglion Cyst. Ultrasound image in long axis to the median nerve (arrowheads) shows an anechoic ganglion cyst (arrows) with increased through-transmission (curved arrows)

CTS with tenosynovitis



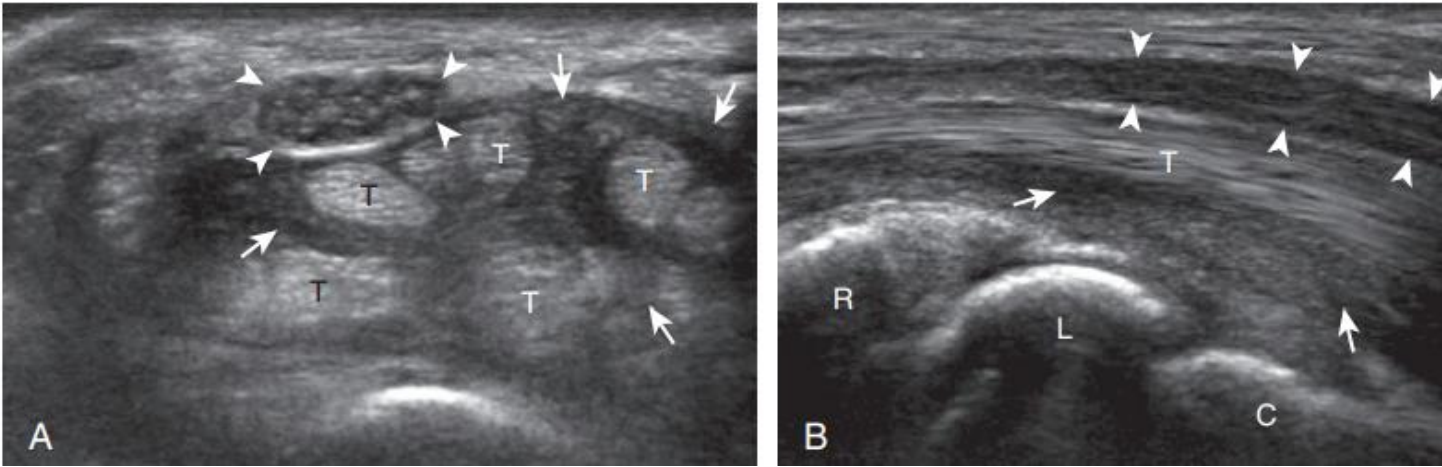

- Carpal Tunnel Syndrome: Tenosynovitis. Ultrasound images in (A) short axis and (B) long axis to the median nerve show hypoechoic nerve enlargement (arrowheads). Note hypoechoic synovial hypertrophy (arrows) surrounding the flexor tendons (T). C, Capitate; L, lunate; R, radius.

Fibrolipomatous Hamartoma



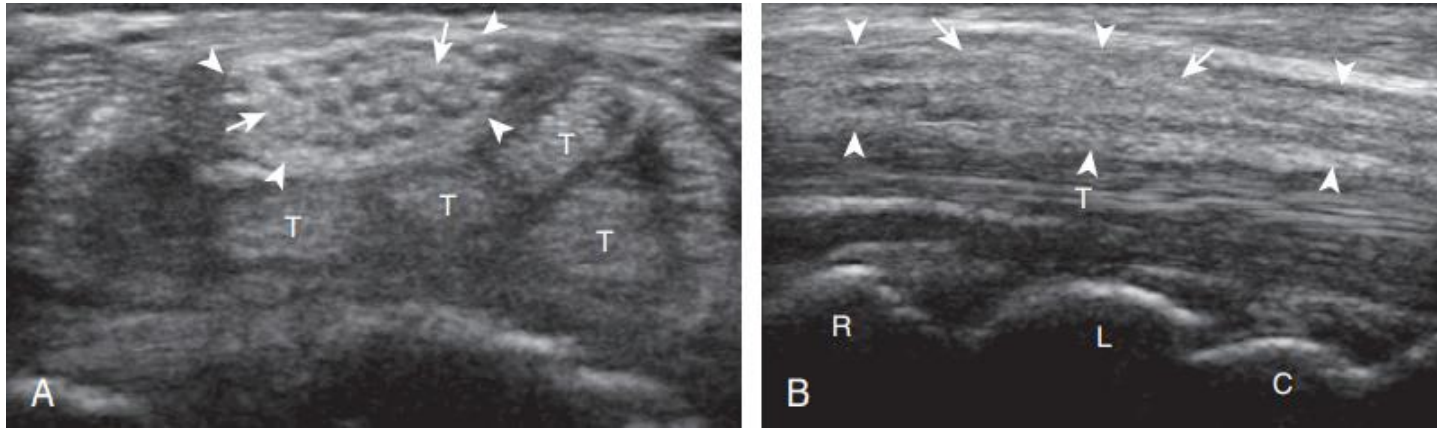

- Fibrolipomatous Hamartoma of the Median Nerve. Ultrasound images in (A) short axis and (B) long axis to the median nerve (arrowheads) show hyperechoic fibrofatty tissue (arrows) interspersed between the hypoechoic nerve fascicles. C, Capitate; L, lunate; R, radius; T, flexor tendons

Ulnar nerve entrapment



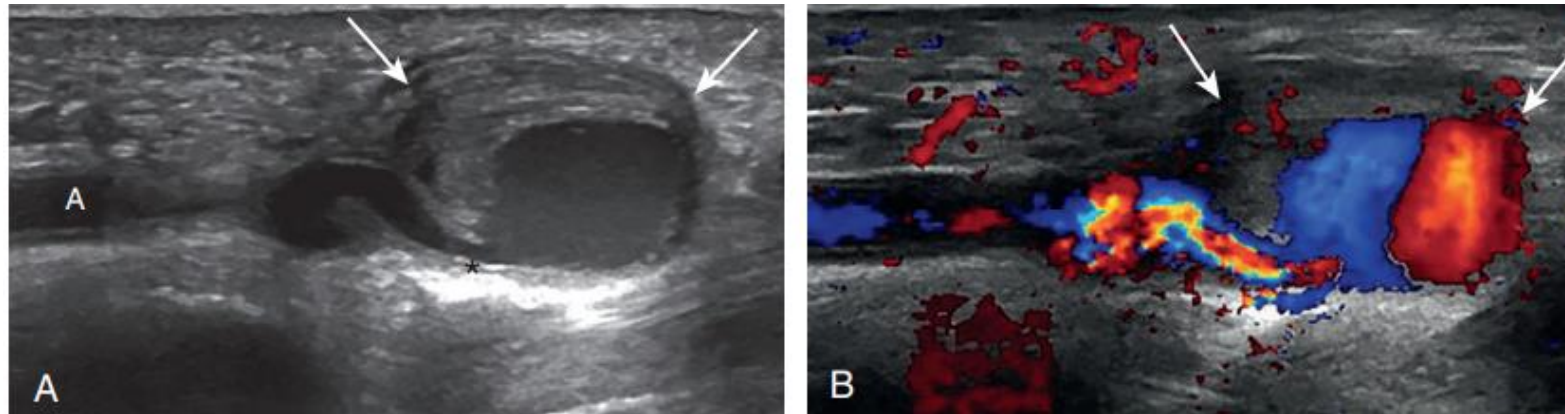

- Aneurysm: Ulnar Artery. Ultrasound image (A) in long axis to the ulnar artery shows heterogeneous aneurysmal enlargement (arrows) continuous with the ulnar artery (A). Note to-and-fro flow pattern on (B) color Doppler image

Hypothenar Hammer Syndrome



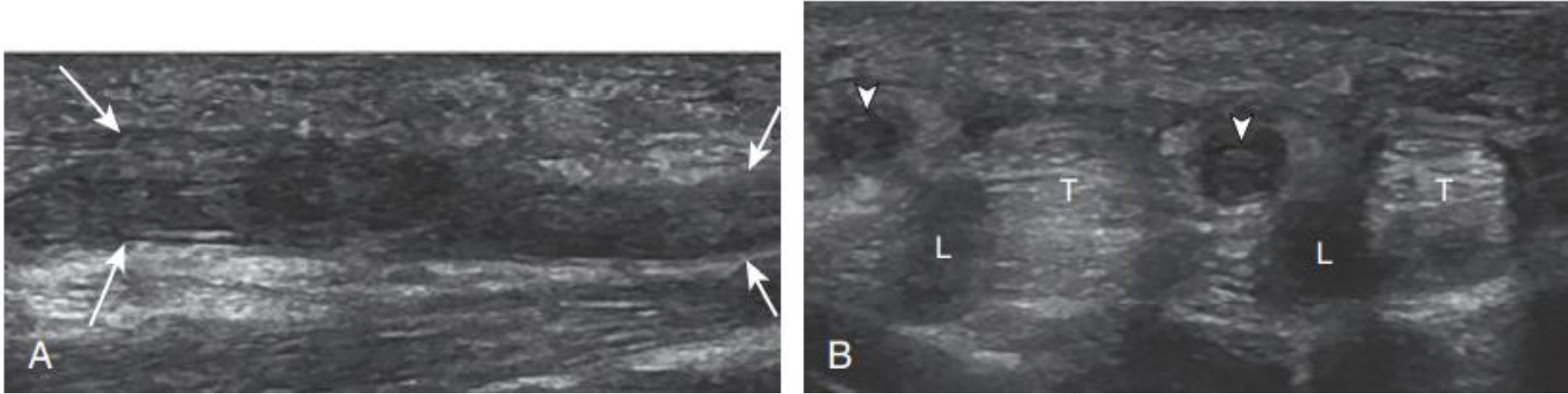

- Hypothenar Hammer Syndrome. Ultrasound images in long axis (A) to ulnar artery shows **noncompressible hypoechoic thrombus**. Note distal thrombosis of common digital arteries (arrowheads) in (B). T, Flexor digitorum tendons; L, lumbricals.

Ganglion cyst

1. multilocular
2. hypoechoic or anechoic
3. non-compressible



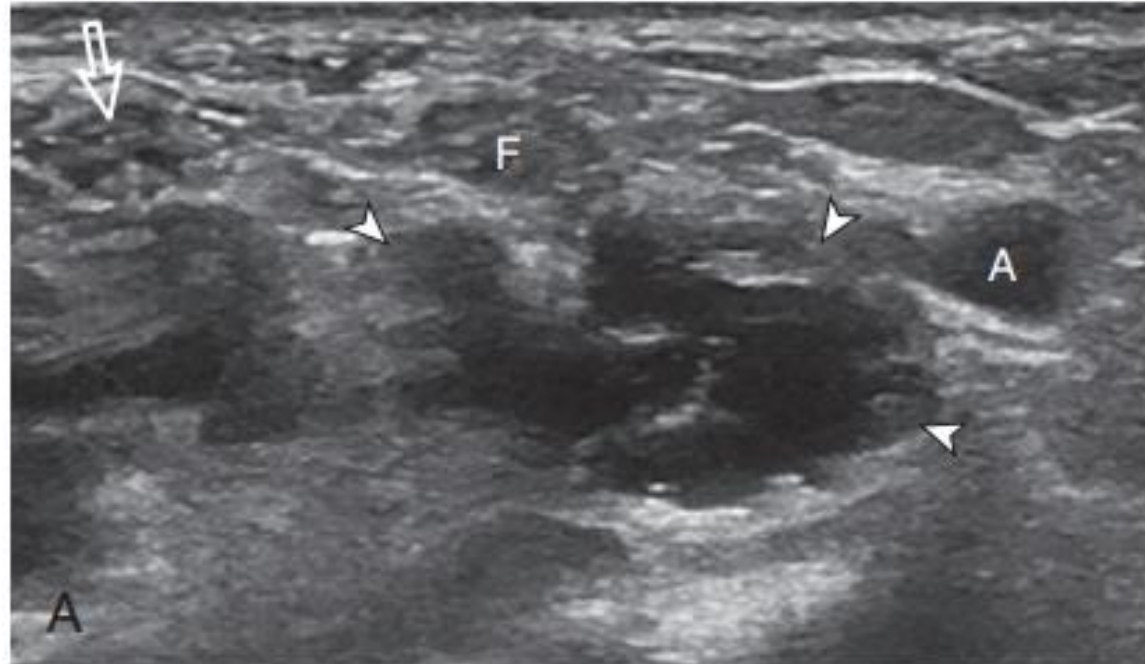

Ganglion cyst cont..

- Many ganglion cysts are located **dorsal**, adjacent to the **scapholunate** ligament
- A dorsal ganglion cyst should be differentiated from a distended dorsal wrist **joint recess** as both have similar anatomic locations; with wrist movement or transducer pressure, a **joint recess typically collapses**, whereas a **ganglion cyst is non-compressible**
- Another very common and often underreported site for ganglion cysts is **volar, between the radial artery and the flexor carpi radialis** tendon, originating from the radiocarpal joint **between the radius and scaphoid** and extending proximally

Volar ganglion cyst



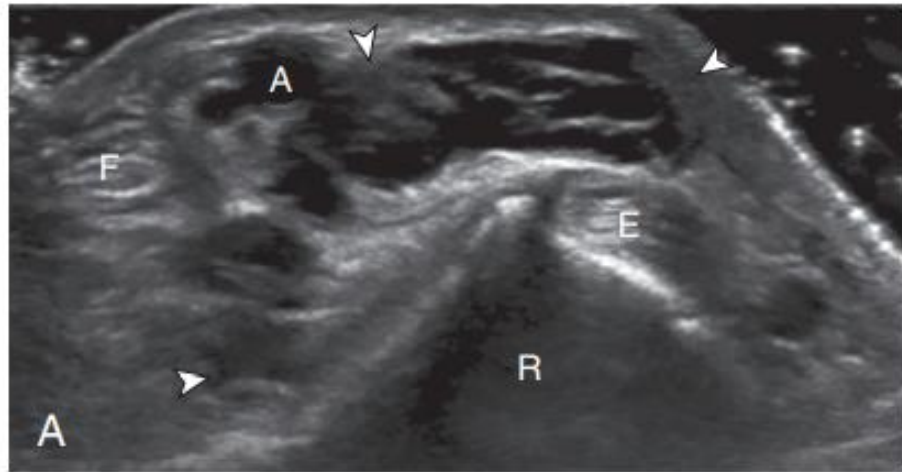

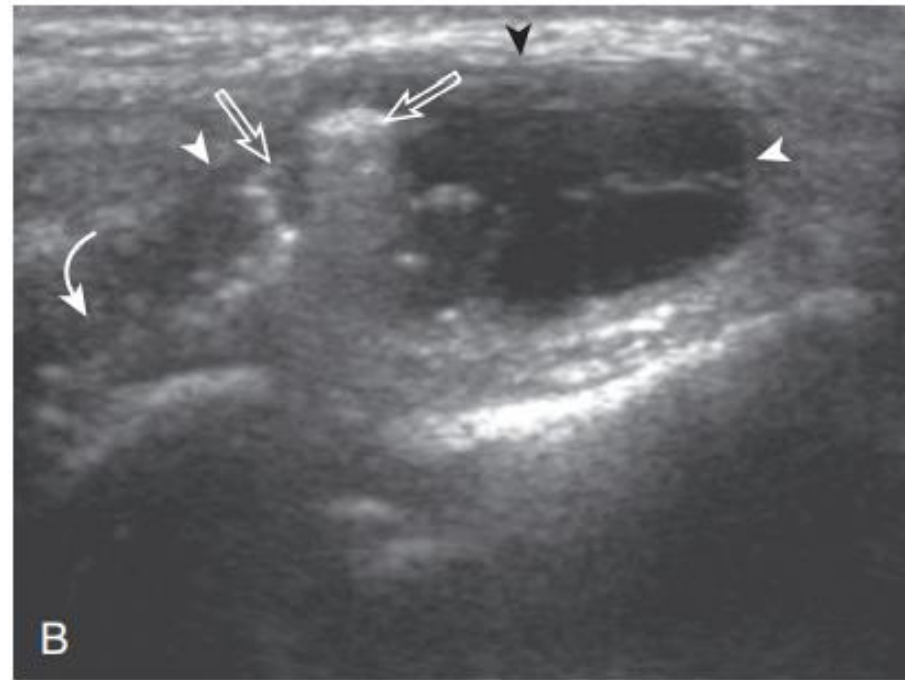

Thank you