



اداره راه هوایی

دکتر علیرضا علا

متخصص طب اورژانس

دانشیار دانشگاه علوم پزشکی تبریز



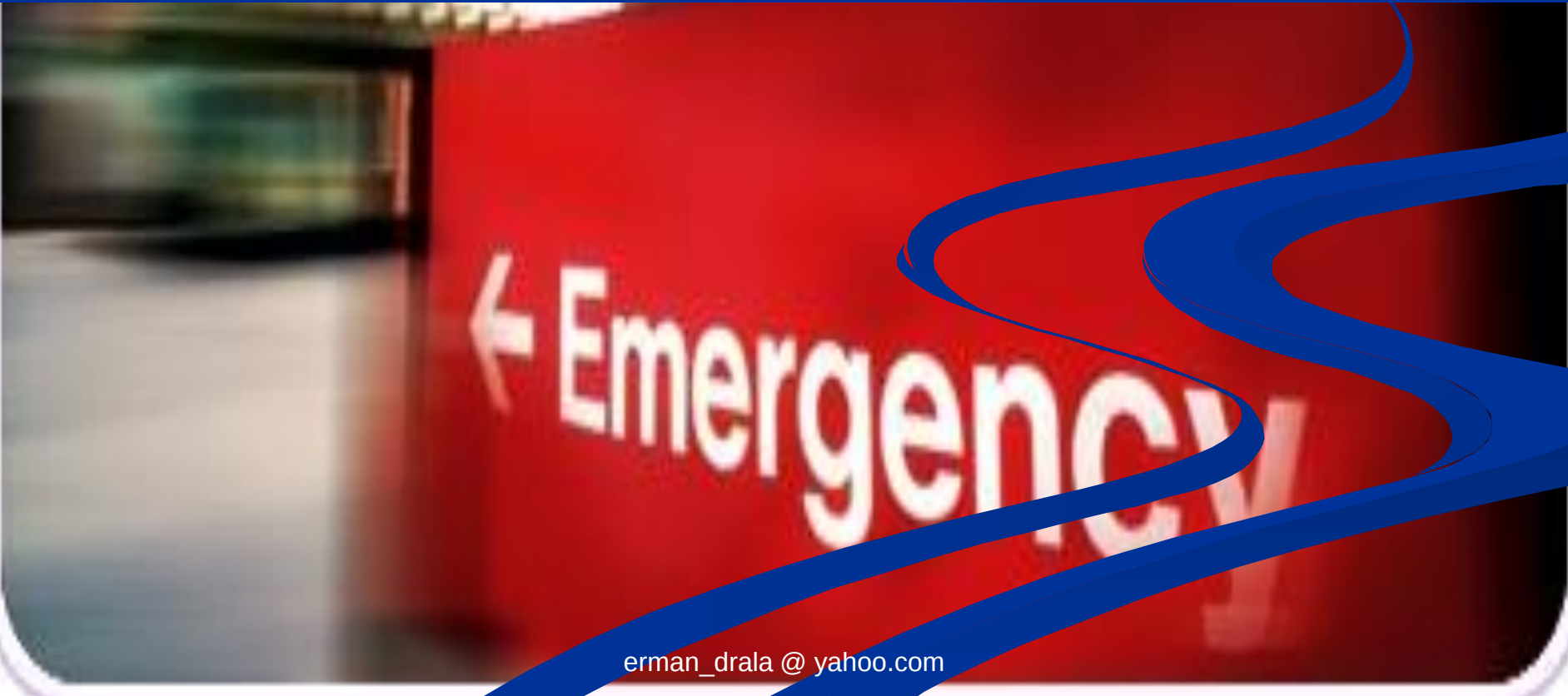

← Emergency

Airway Management



Upper-Airway Anatomy:

- *Nose*
- *Mouth*
- *Nasopharynx*
- *Oropharynx*
- *Larynx*
- *Trachea*

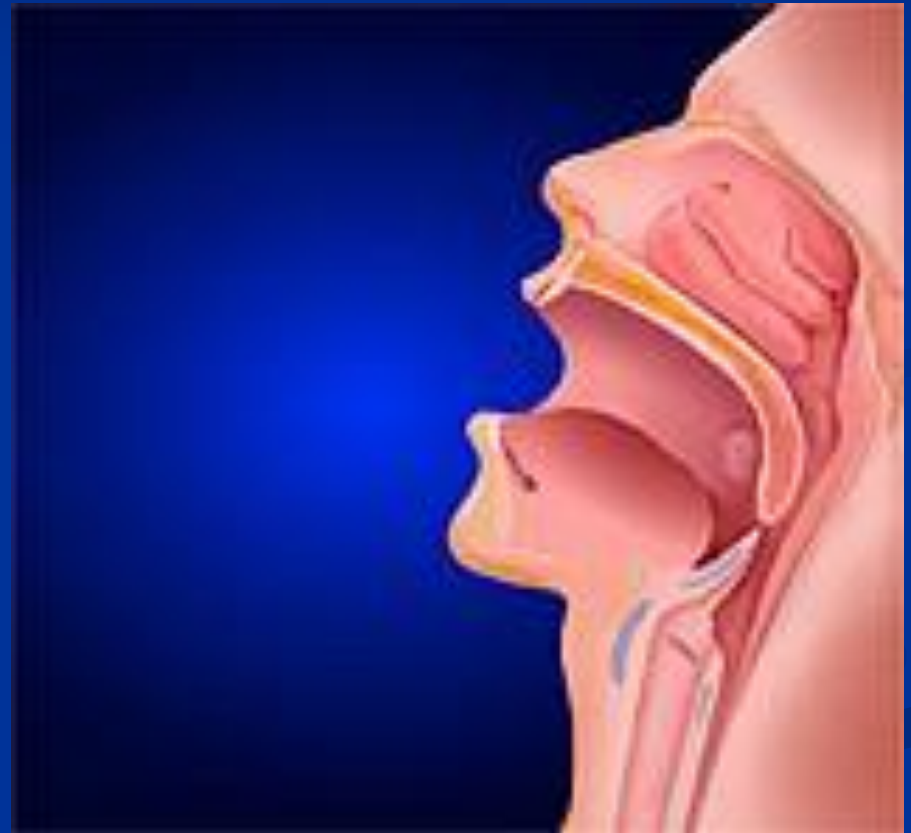

Airway Maneuvers:

(Primary Airway Management)

- *Head Tilt-Chin Lift*
- *Jaw Thrust*

Head tilt-Chin Lift:



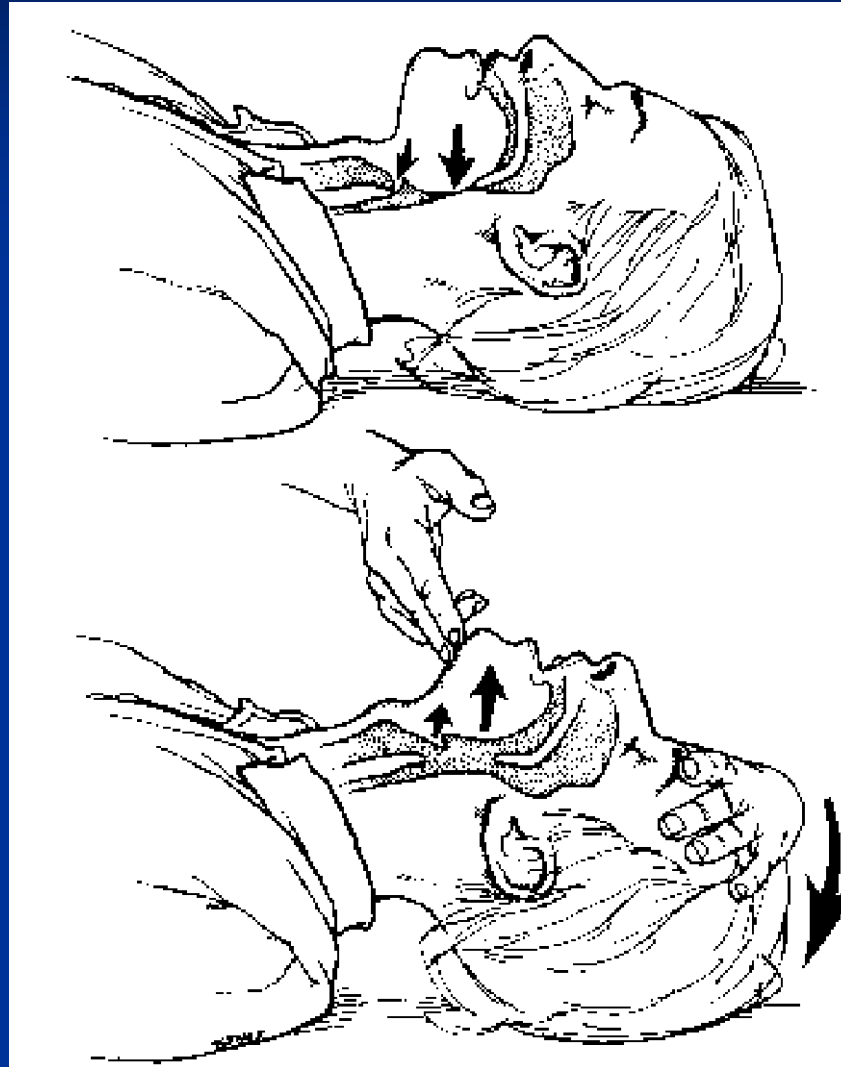

Jaw Thrust:



Airway Devices:

(Secondary Airway Management)

- *Oropharyngeal Airway*
- *Nasopharyngeal Airway*
- *Bag-Mask Ventilation*
- *Laryngeal Mask airway(LMA)*
- *Esophageal-Tracheal Combitube*
- *Orotracheal Intubation*

Oropharyngeal Airway:

Choose The Best One

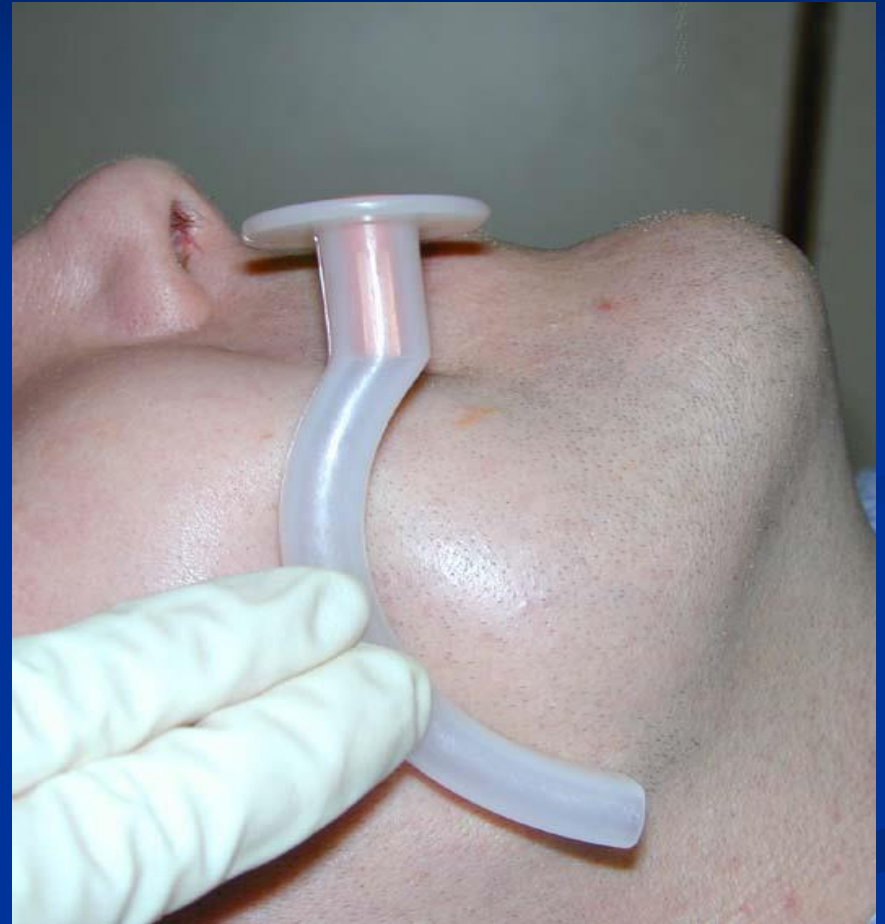

Do Not Use It In CONSCIOUS Patients.

erman drala @ yahoo.com

Technique:

A. Insertion



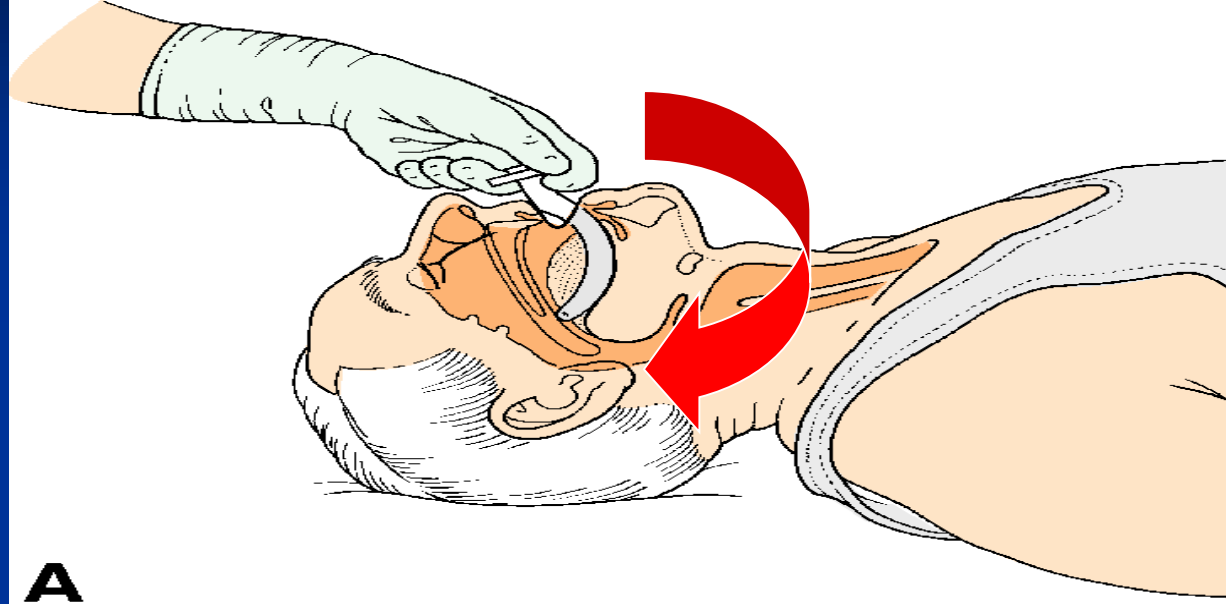

A

B. Rotation (180°)



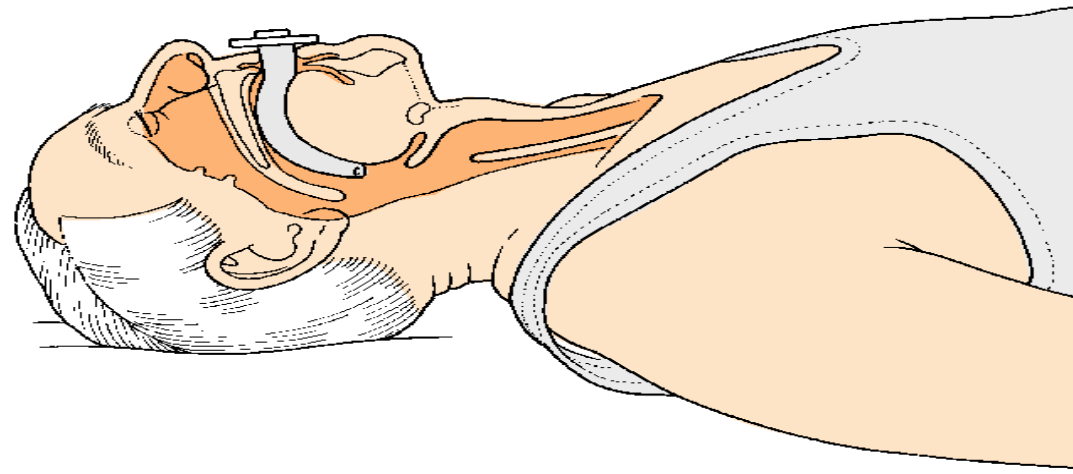

B

Nasopharyngeal airway:

Choose The Best One



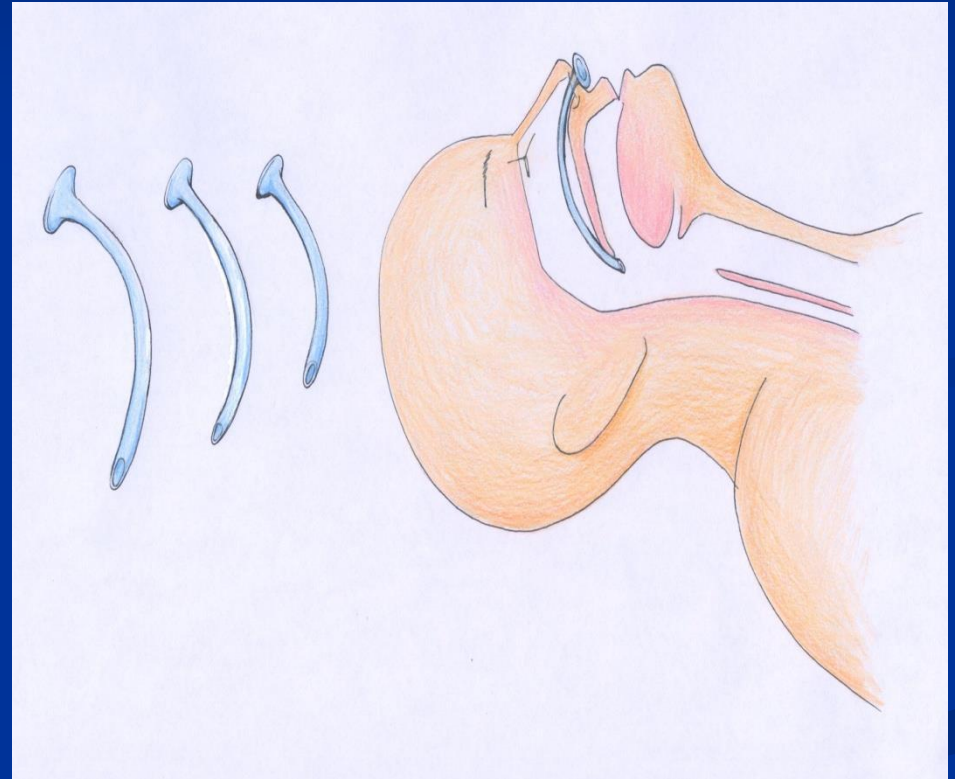

Do Not Use It In Skull Bass Ex. Patients.

Bag-Mask V.





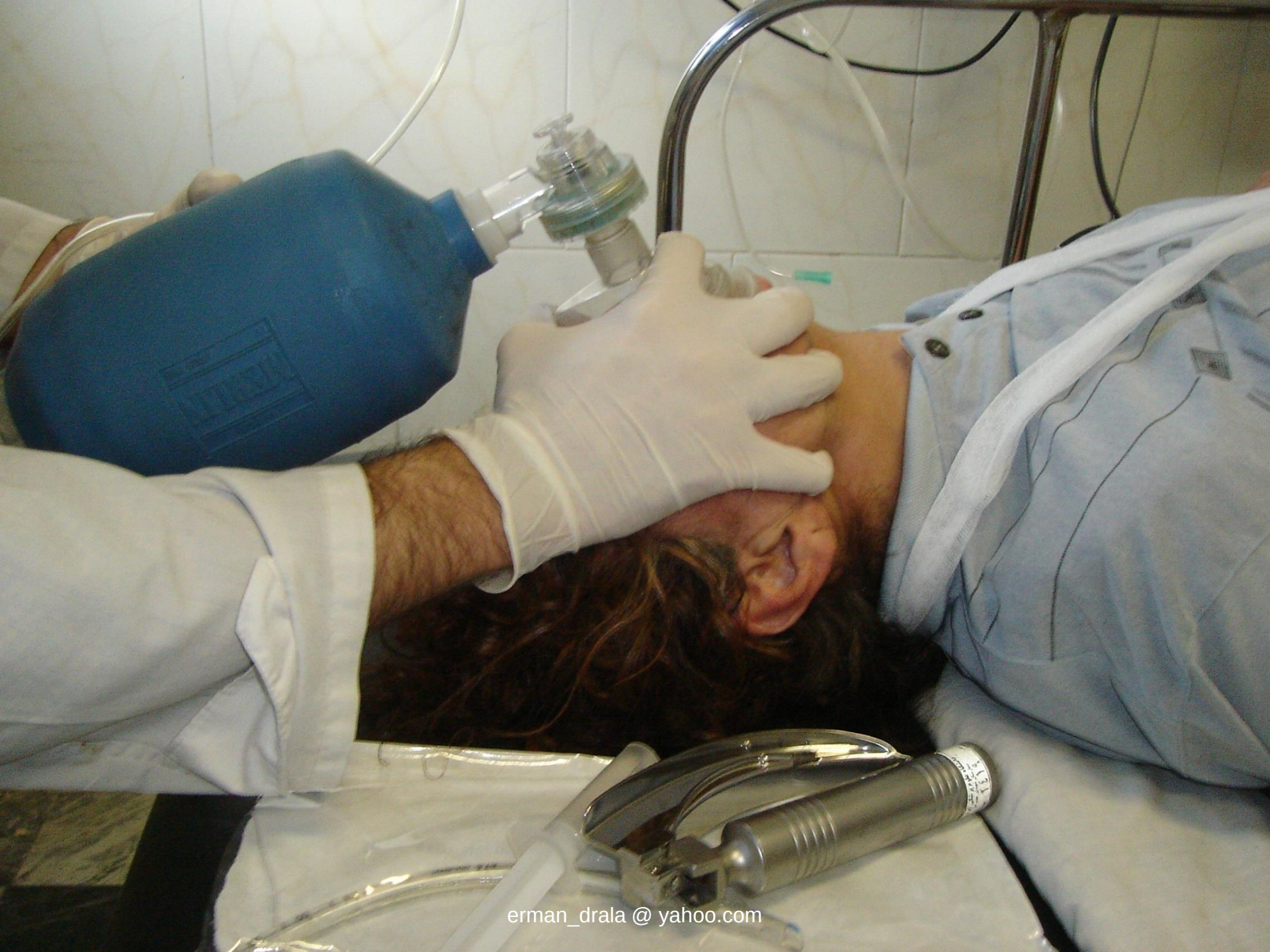

Laryngeal Mask Airway (LMA):

Choose The Best One



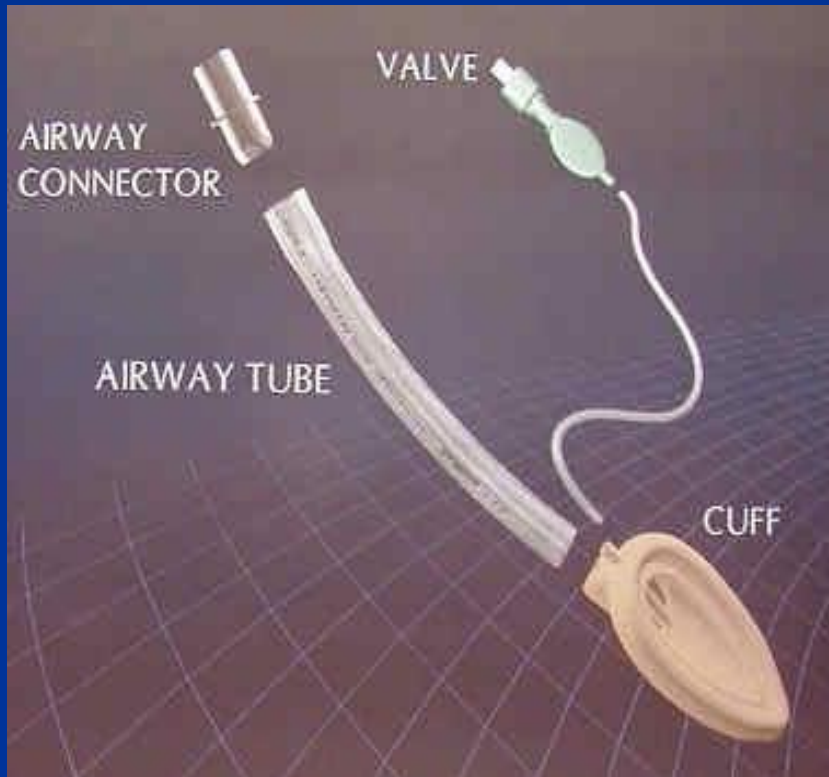

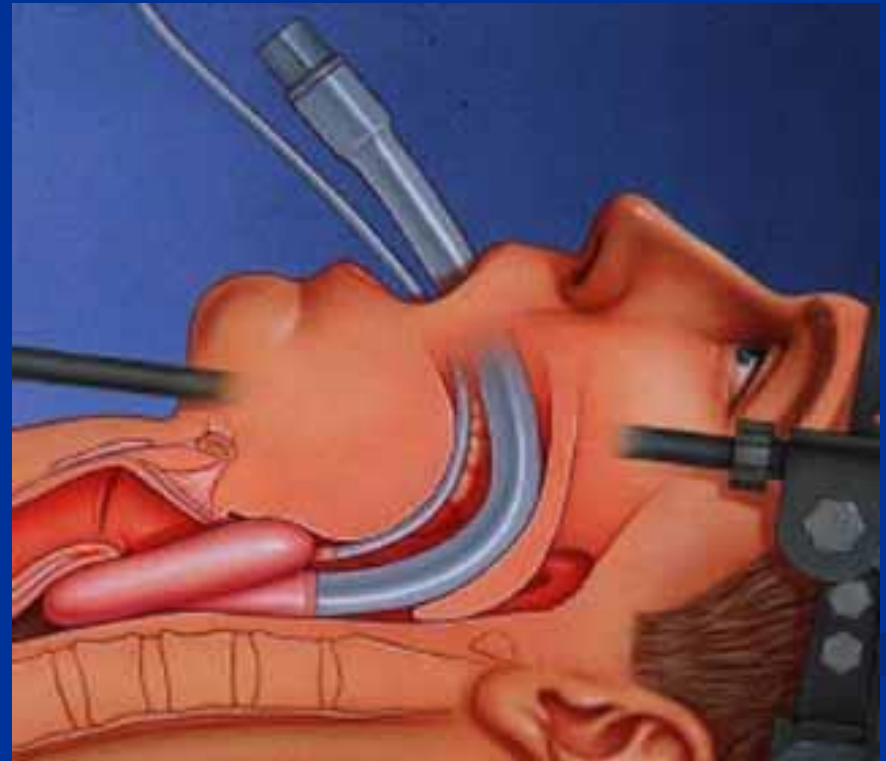

LMA In Your Hand:



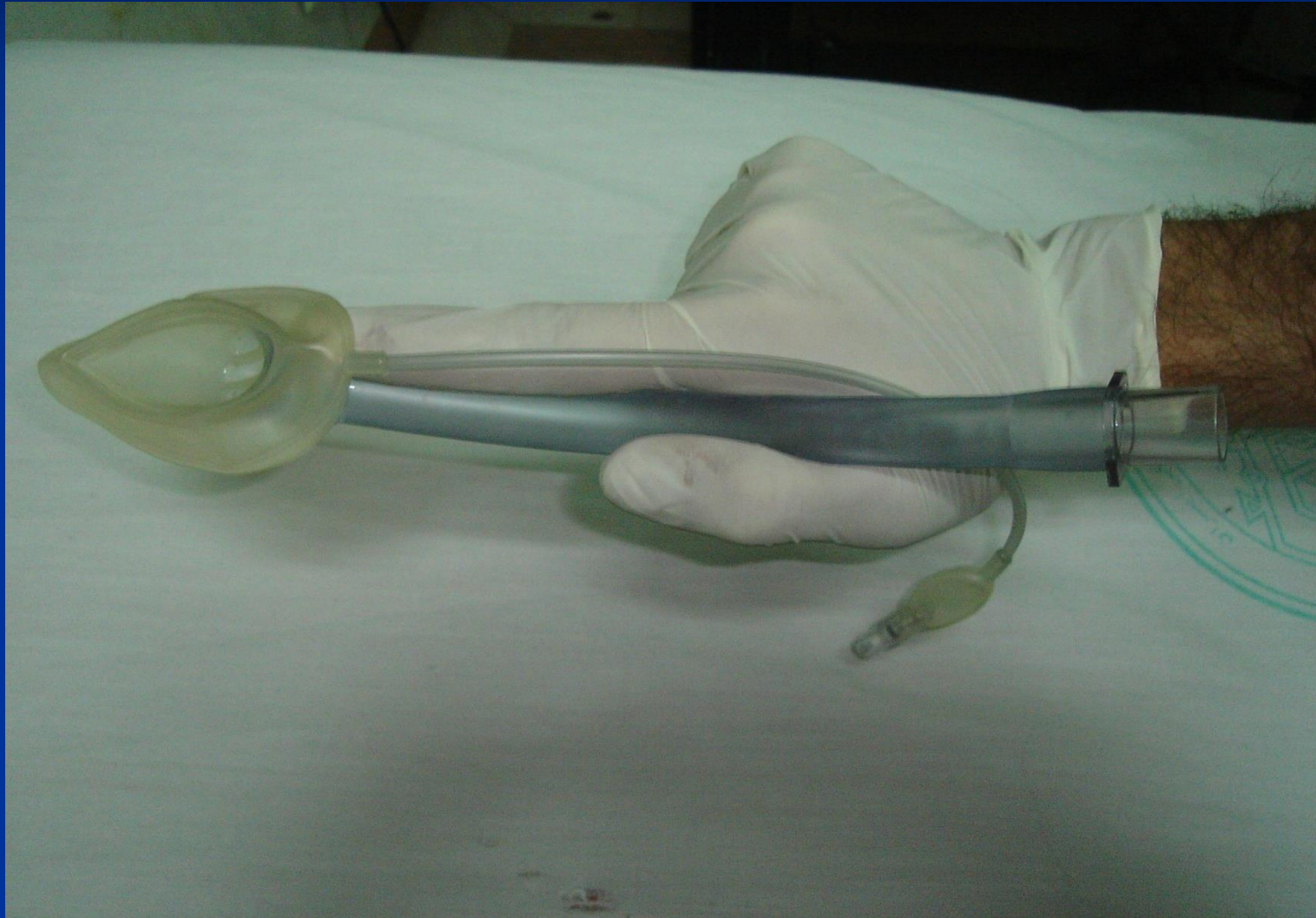

LMA Insertion Technique:



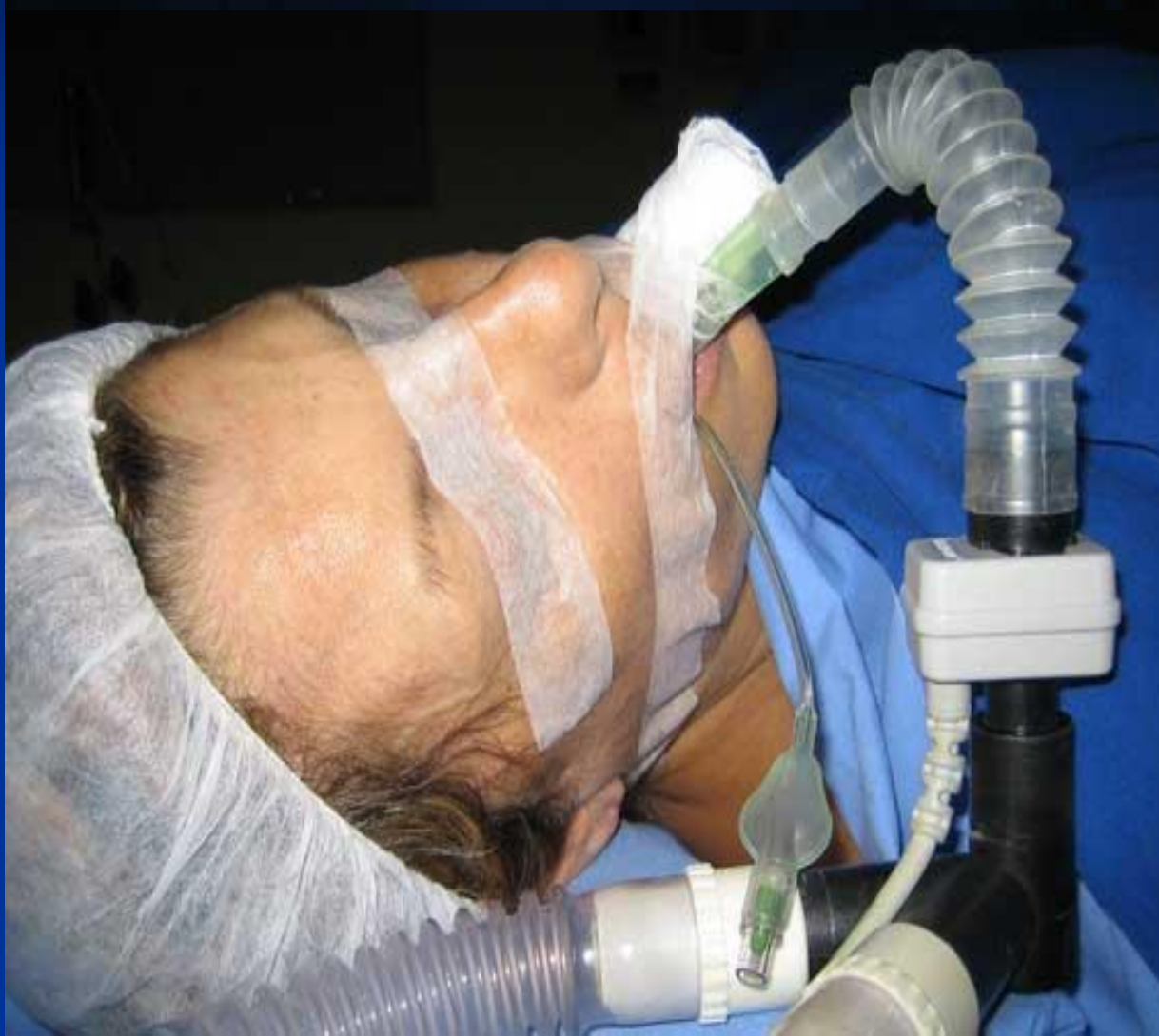

Esophageal Tracheal Combitube:



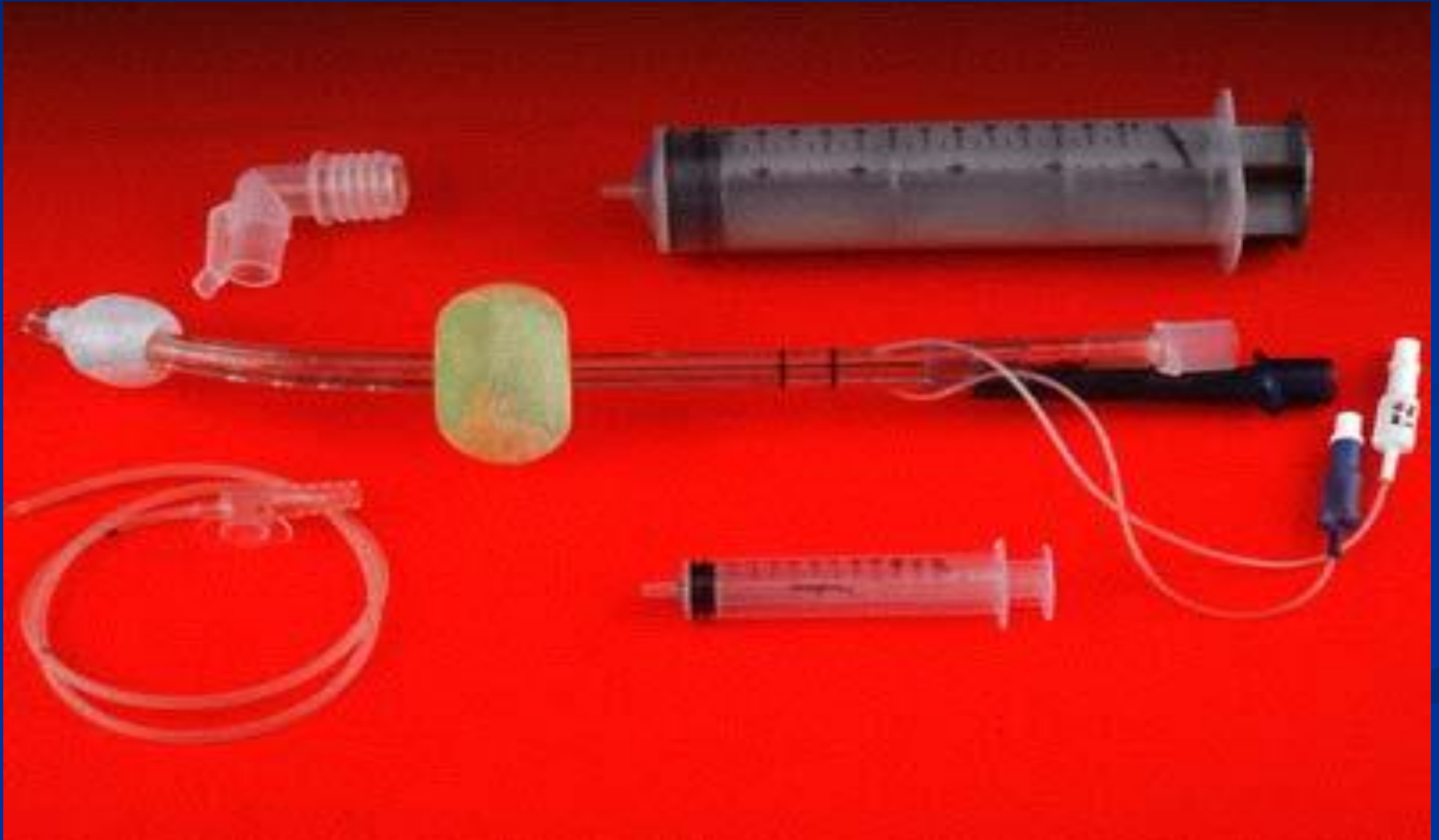

Esophageal Tracheal Combitube:



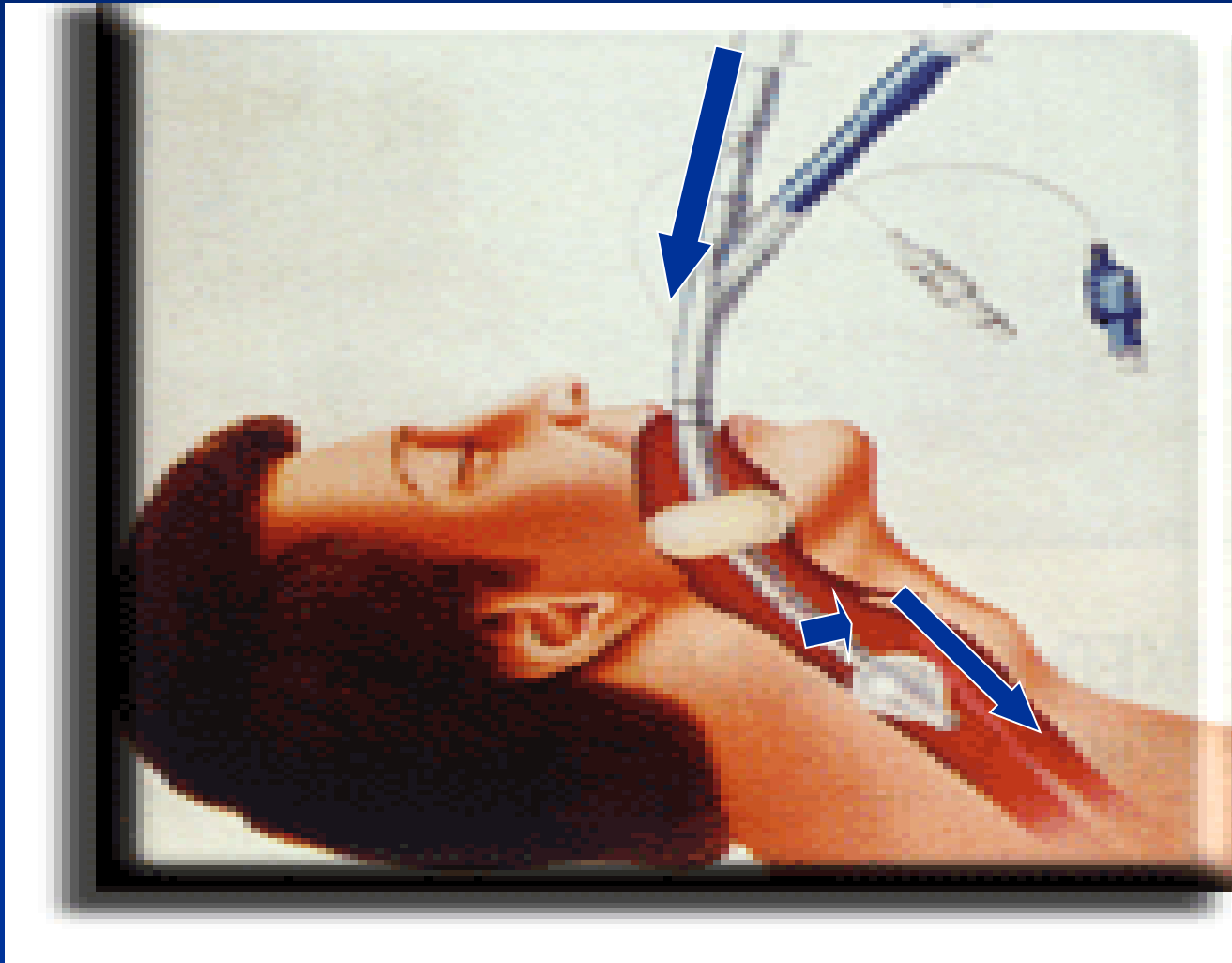

Orotracheal Intubation:

■ *Indications:*

- 1. Hypoxemia*
- 2. Hypoventilation*
- 3. Muscle Fatigue*
- 4. Airway Protection*
- 5. Threatened Airway*
- 6. Out Of ED Facilities*

Prepare Laryngoscope:



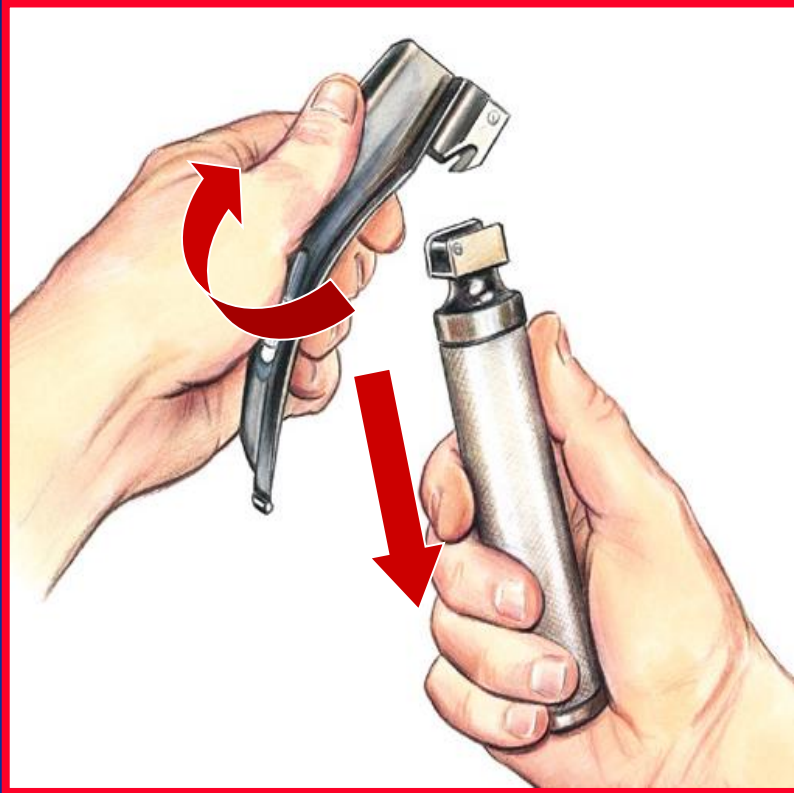

Laryngoscope Should Be In Your LEFT Hand

Prepare Patient:



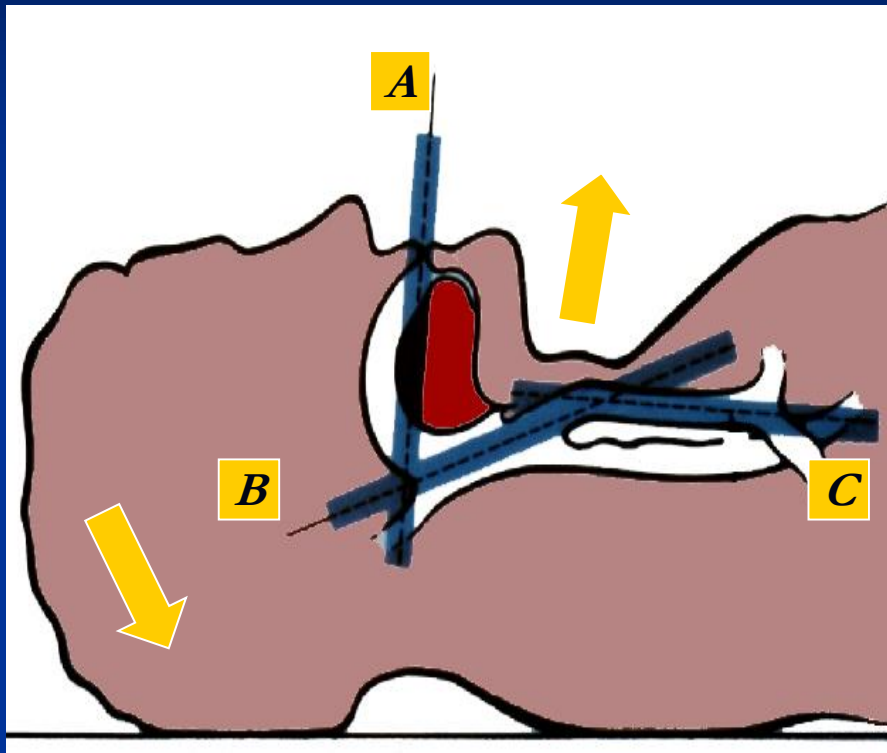

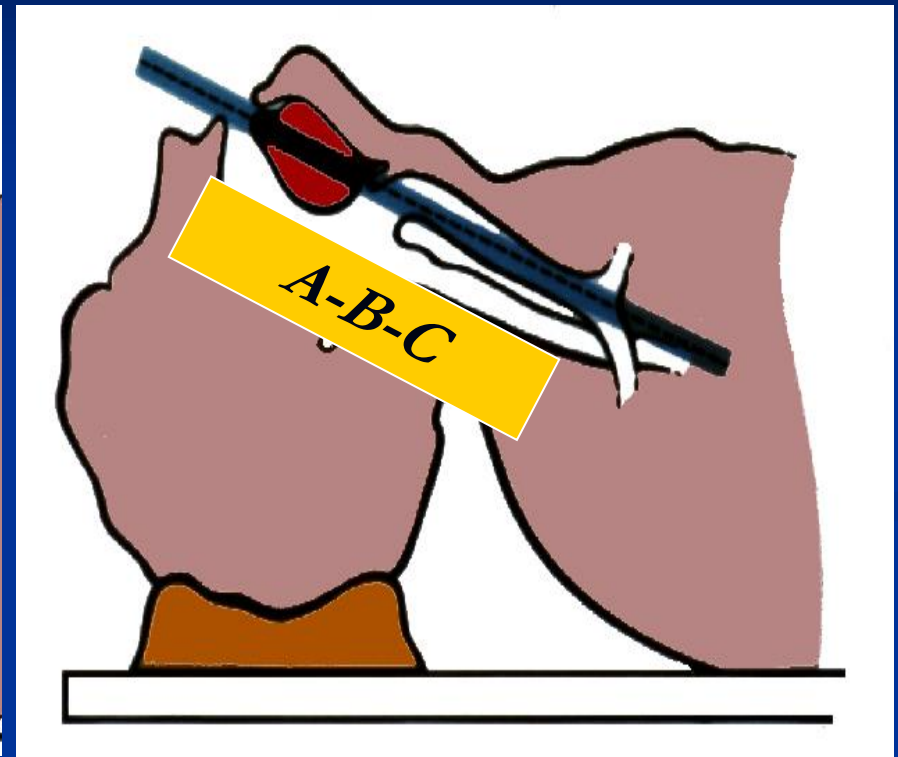

Extend-the-head-on-neck (“look up”): aligns axis A relative to B

Flex-the-neck-on-shoulders (“look down”): aligns axis B relative to C

How To Intubate?

- 1. Insert The Laryngoscope In **RIGHT** Side Of Mouth.*
- 2. When You See The Epiglottis Push It **UP & FORWARD.***
- 3. **Now**, You Can See The Vocal Cords.*



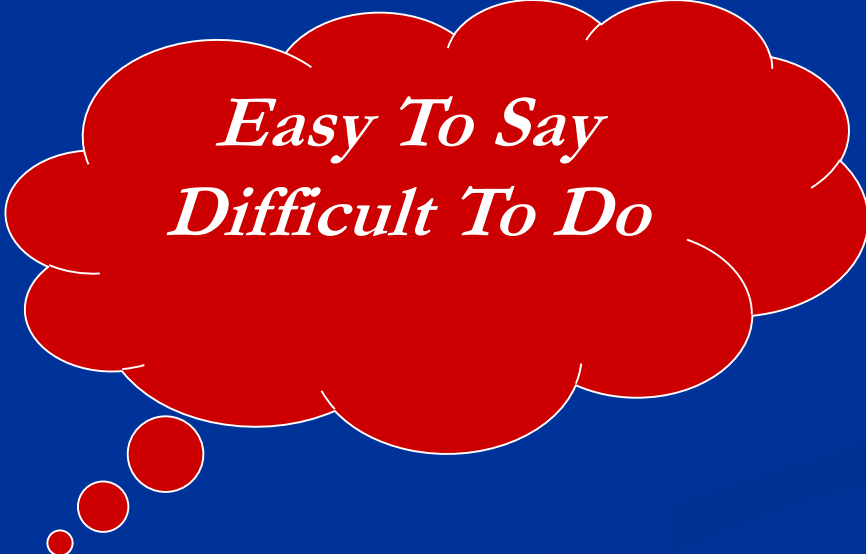

*Easy To Say
Difficult To Do*

True Intubation:



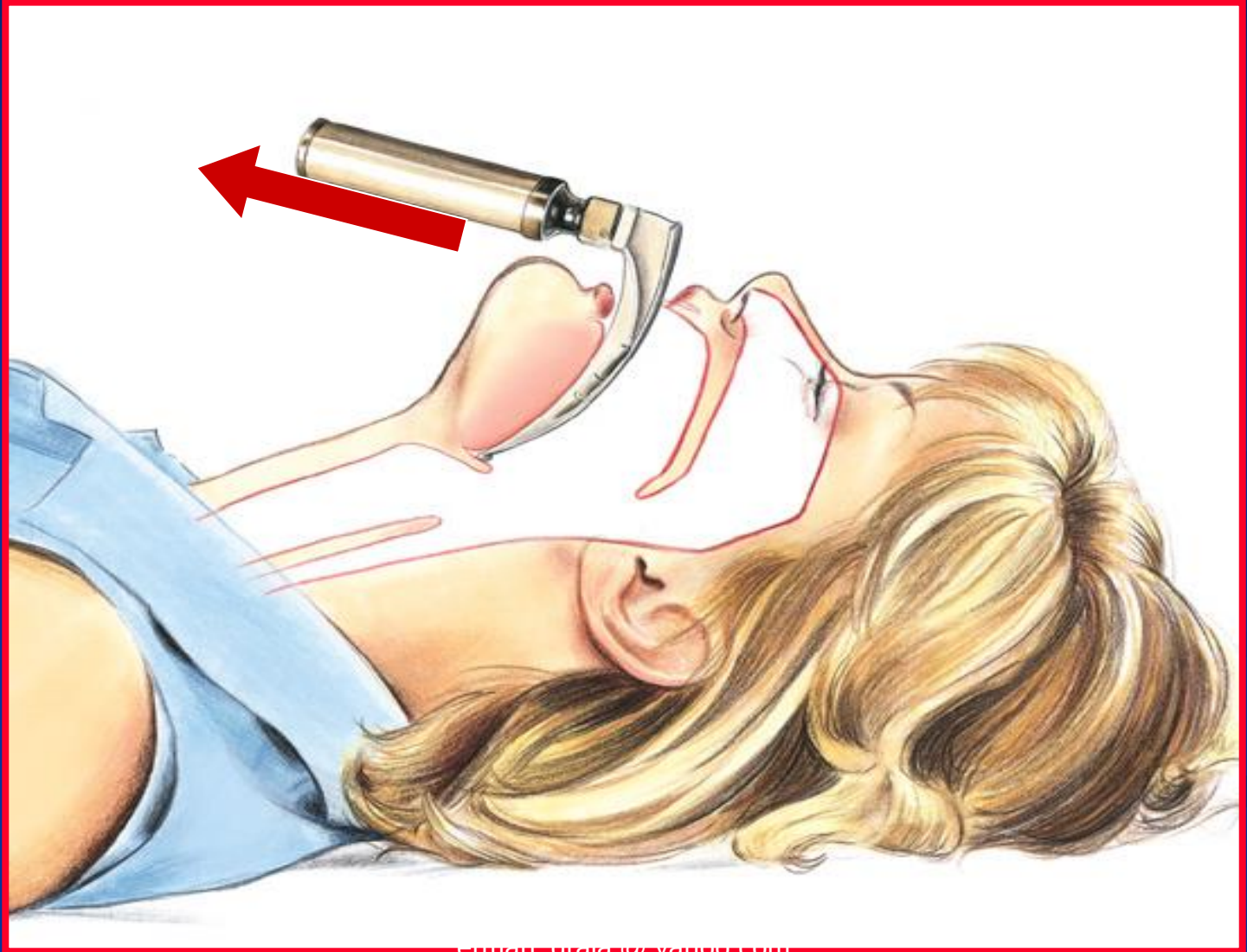

Vocal Cords To Mouth:









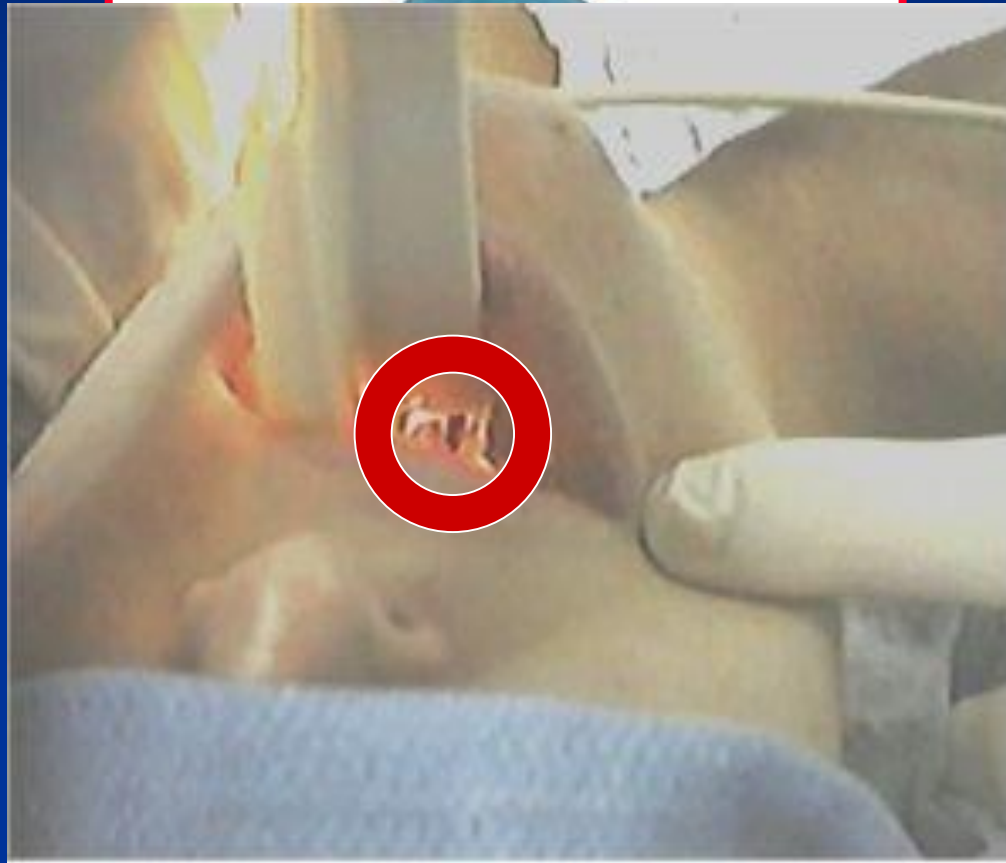

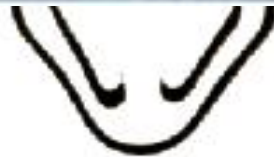

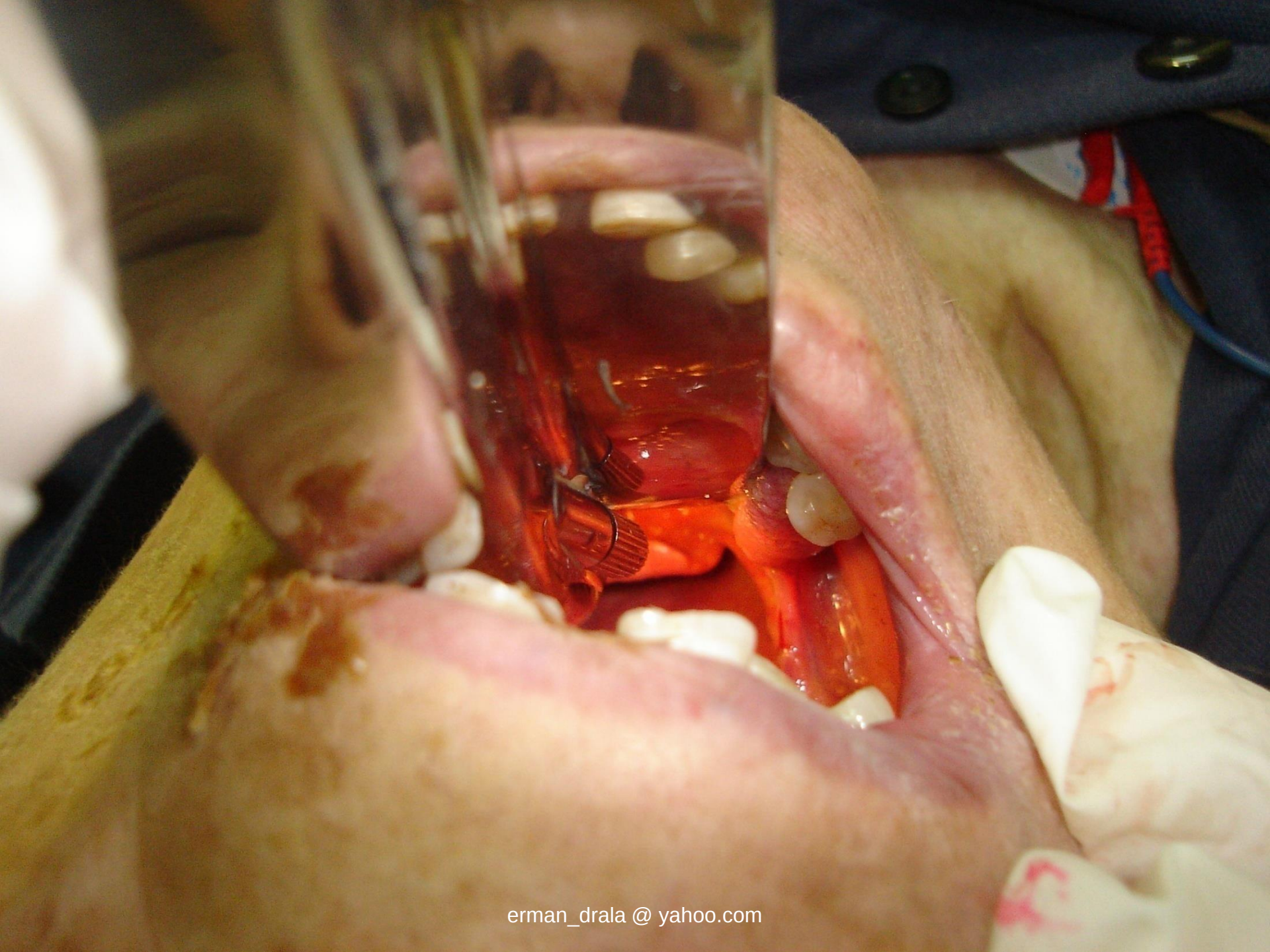

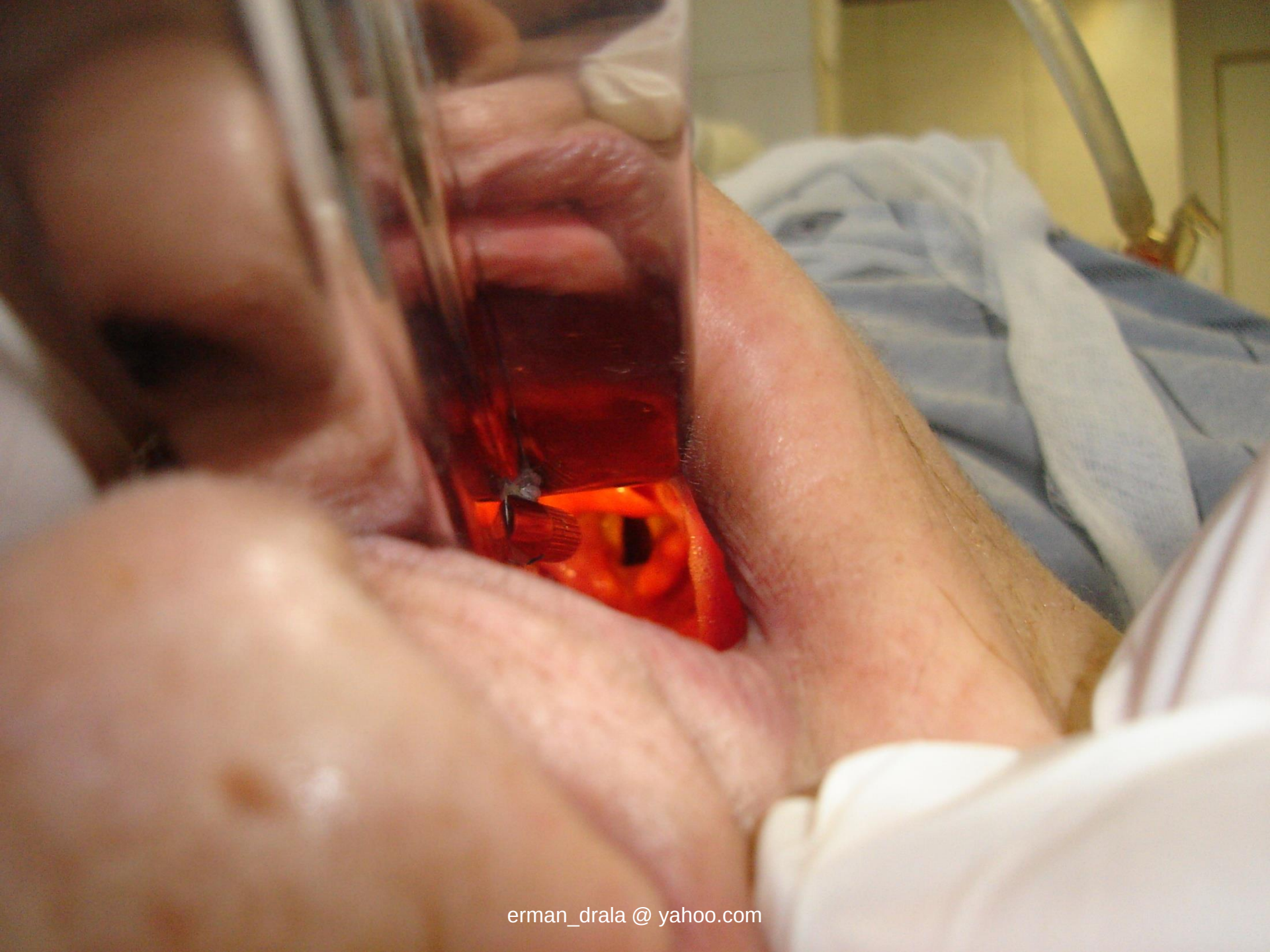

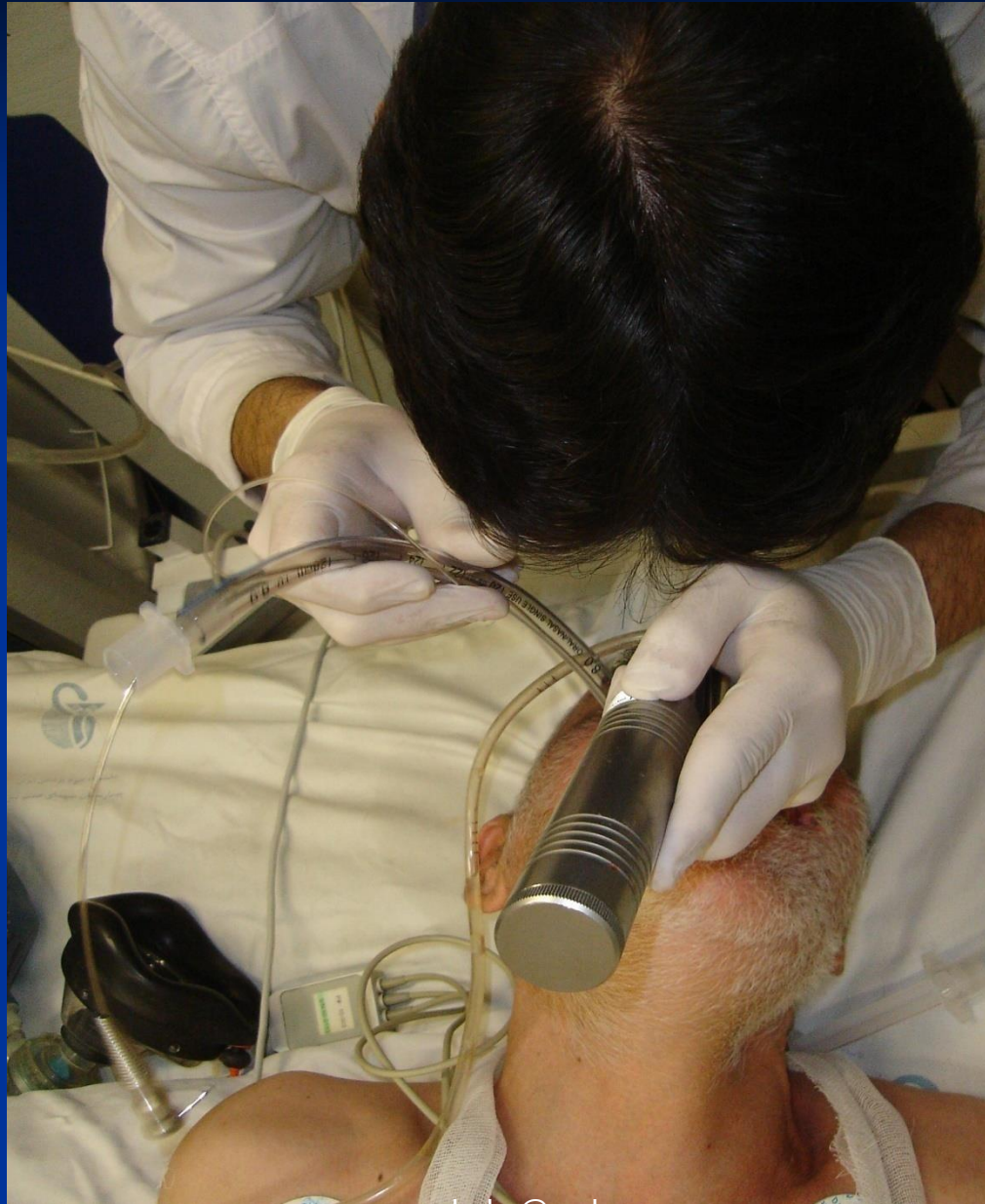

Intubation By Glidoscope:



- *Difficult Intubation*
- *Intubation Training*

And Now
A Surgical Method For
Airway Management
Cricothyroidotomy
In 20 Sec.

خسته نباشید

